
PACIENTE: Testifiro Pruebez
FECHA: None EDAD: None años

Zalus Z
65198

CONCLUSIONES

Martha Luz
RM-5-1382-97
Oftalmólogo y Corneólogo CES



Clinica de Especialidades
Oftalmológicas



Clinica de Especialidades
Oftalmológicas

ZEISS CIRRUS 6000

PACIENTE: ESTEBAN ALVAREZ ZULUAGA PÓLIZA SURA
FECHA: FEBRERO 02 DE 2024 Edad 18 años CC-1.034.988.763
NERVIO ÓPTICO

CONCLUSIONES

1. Examen con buena confiabilidad en AO.
 2. Ambos nervios ópticos son microdiscos con excavación normal AO.
 3. Grosor normal en la capa de fibras nerviosas en AO con buena simetría AO.
 4. Grosor normal en la capa de células ganglionares AO.
 5. Se recomienda hacer correlación con el cuadro clínico del paciente y con otras ayudas diagnósticas.

**MARTHA LUZ ZULUAGA P.
RM 5-1382-97
Oftalmólogo y Corneólogo CES**

Name: **ALVAREZ ZULUAGA, ESTEBAN** OD OS

ID: 1034988763 Exam Date: 02-Feb-24 02-Feb-24 CZMI

DOB: 03-Nov-05 Exam Time: 12:56 PM 12:57 PM

Gender: Male Serial Number: 6000-11514 6000-11514

Technician: Operator, Cirrus Signal Strength: 10/10 10/10



ONH and RNFL OU Analysis: Optic Disc Cube 200x200 OD ● ● OS



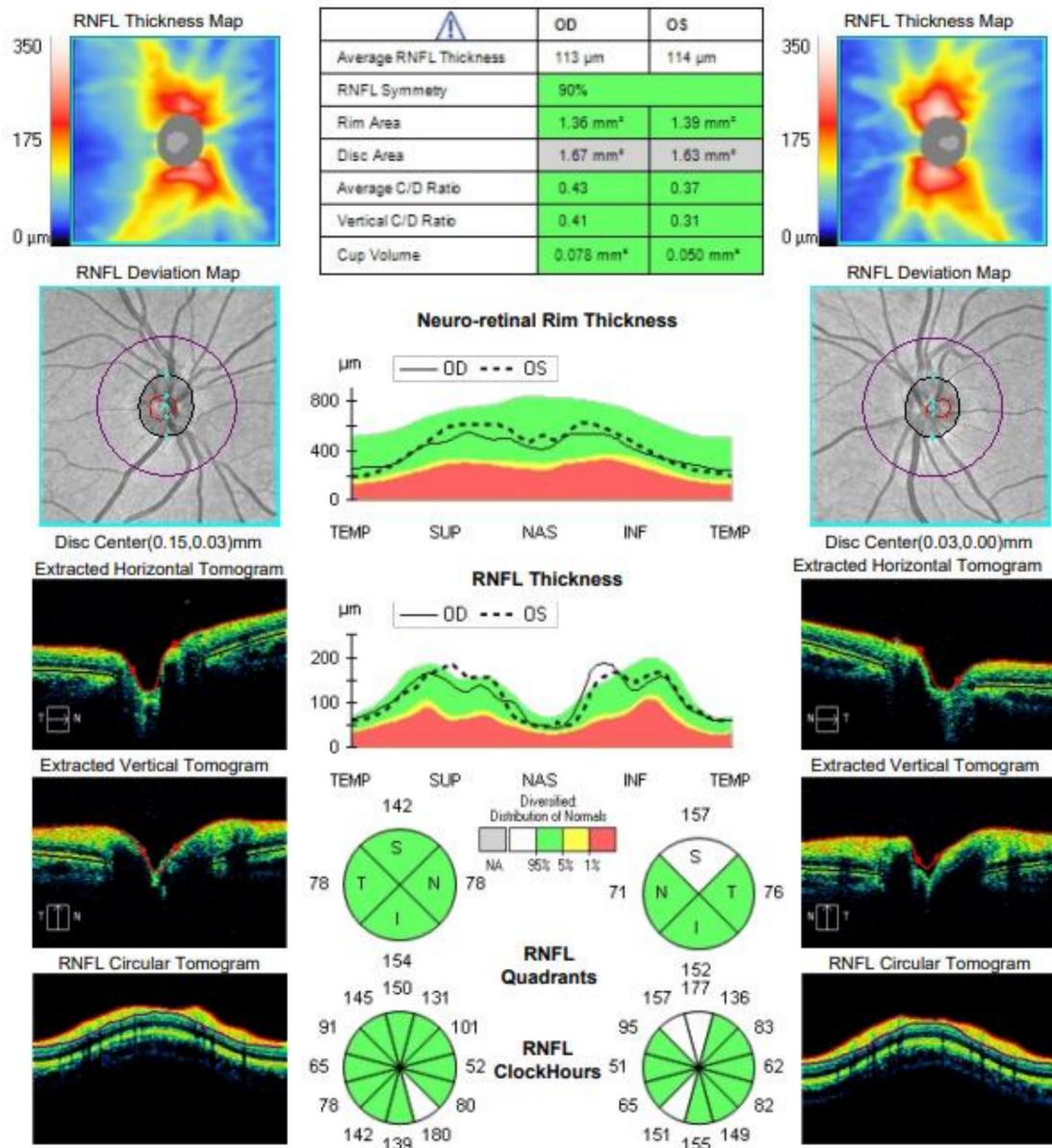

Comments

Doctor's Signature



Name: **ALVAREZ ZULUAGA, ESTEBAN** OD OS
 ID: 1034988763 Exam Date: 02-Feb-24 02-Feb-24 CZMI
 DOB: 03-Nov-05 Exam Time: 12:56 PM 12:57 PM
 Gender: Male Serial Number: 6000-11514 6000-11514
 Technician: Operator, Cirrus Signal Strength: 10/10 10/10



Ganglion Cell OU Analysis: Macular Cube 512x128

OD ● ● OS

OD Thickness Map



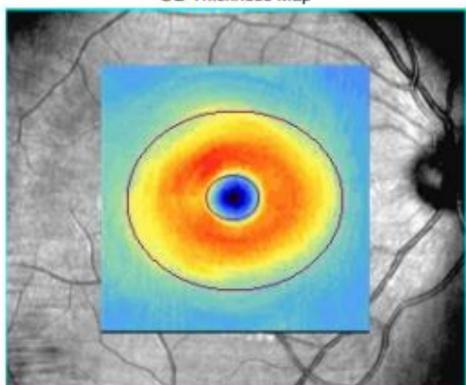

Fovea: 253, 64

OS Thickness Map

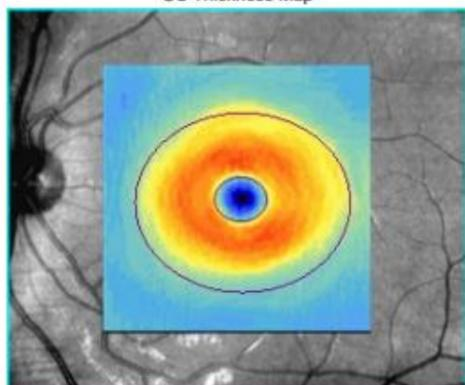

Fovea: 265, 65

OD Deviation Map

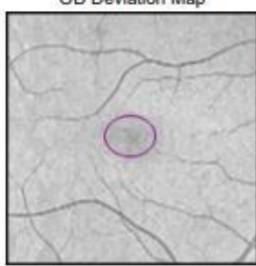

OD Sectors

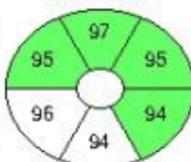

Diversified:
Distribution of Normals
95%
5%
1%

OS Sectors



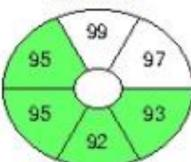

OS Deviation Map

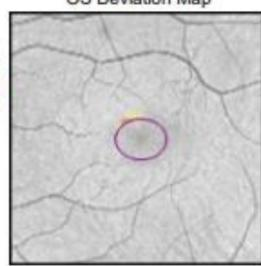

OD Horizontal B-Scan



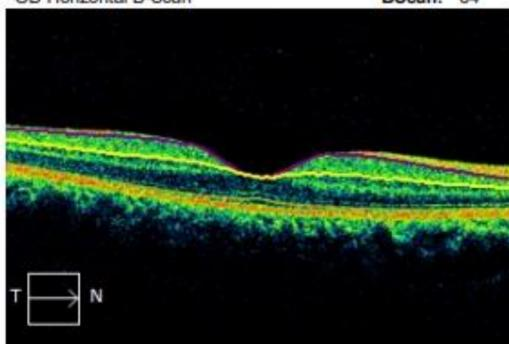

BScan: 64

OS Horizontal B-Scan



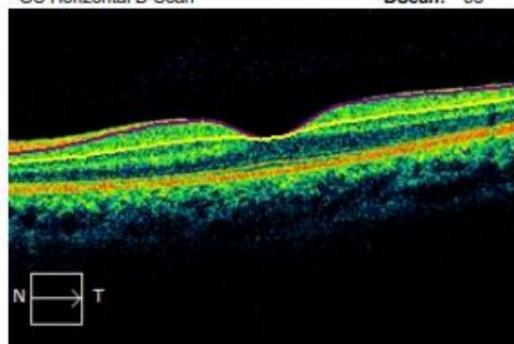

BScan: 65

Comments

Doctor's Signature



Wellness Exam

SS: 10/10	02-Feb-24 12:56 PM	Macular Cube 512x128	02-Feb-24 12:57 PM	SS: 10/10
SS: 10/10	02-Feb-24 12:56 PM	Optic Disc Cube 200x200	02-Feb-24 12:57 PM	SS: 10/10

ID: 1034988763
DOB: 03-Nov-05

CZMI



Left / OS



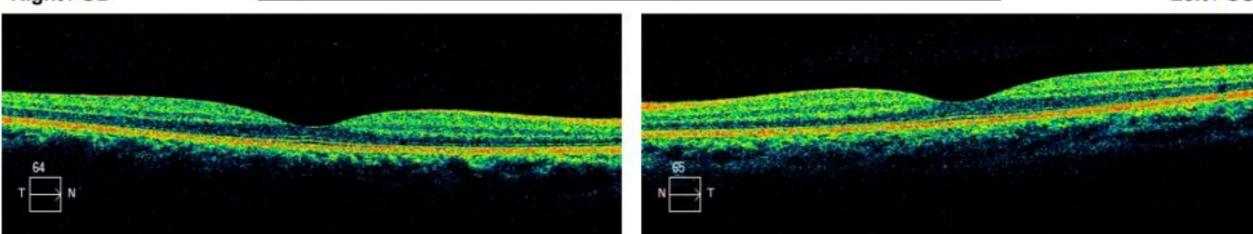

Nerve Fiber + Ganglion Cell Deviation



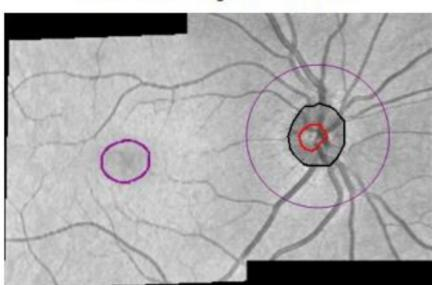

Retinal Nerve Fiber Layer Thickness



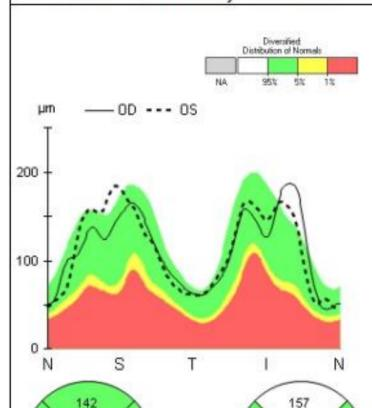

Nerve Fiber + Ganglion Cell Deviation



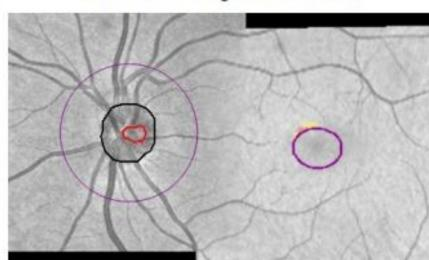

Macular Thickness vs. Normal



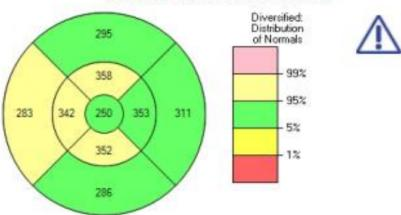

Macular Thickness vs. Normal

