

---

PACIENTE: Hergert Bottlewing

xcvxc

FECHA: None

EDAD: None años

98745652

---

## CONCLUSIONES

eindodsd

John  
1234567890  
Ophthalmologist

## Wellness Exam

**ALVAREZ ZULUAGA, ESTEBAN**

ID: 1034988763

DOB: 03-Nov-05

CZMI

Right / OD

SS: 10/10	02-Feb-24 12:56 PM	Macular Cube 512x128	02-Feb-24 12:57 PM	SS: 10/10
SS: 10/10	02-Feb-24 12:56 PM	Optic Disc Cube 200x200	02-Feb-24 12:57 PM	SS: 10/10

Left / OS



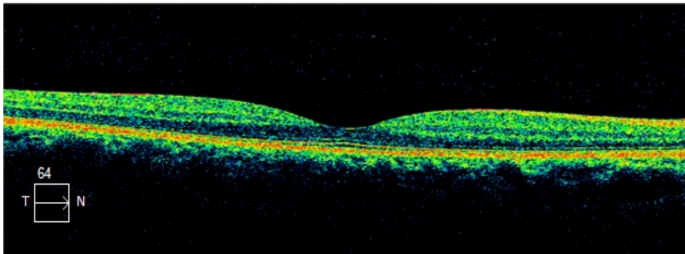

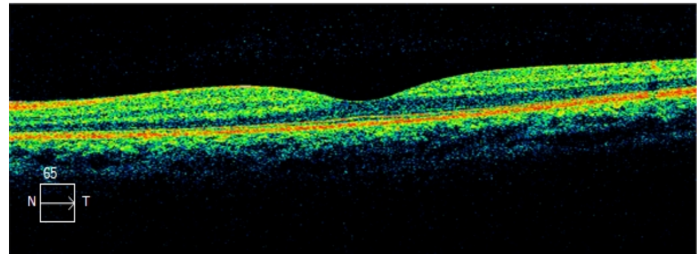

Nerve Fiber + Ganglion Cell Deviation



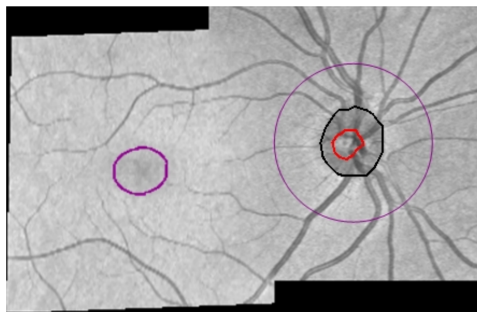

Retinal Nerve Fiber Layer Thickness



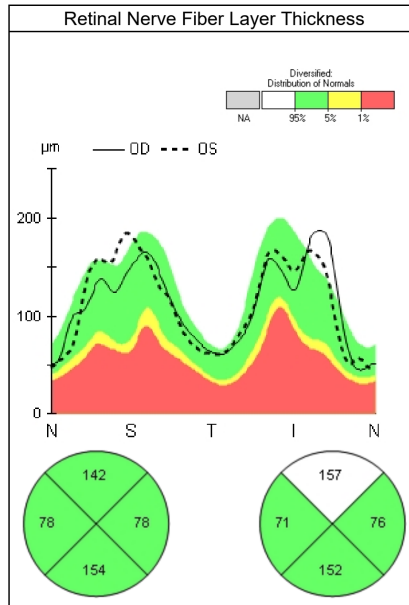

Nerve Fiber + Ganglion Cell Deviation



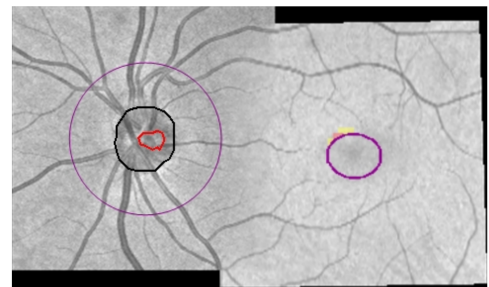

Macular Thickness vs. Normal



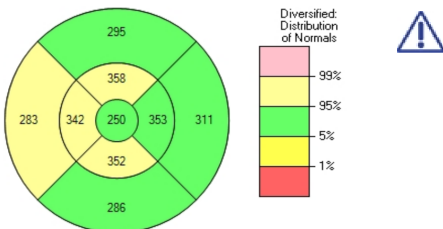

Macular Thickness vs. Normal

