
PACIENTE: Hergert Bottlewing

xcvxc

FECHA: None

EDAD: None años

98745652

CONCLUSIONES

KNLSJNNOLFINOL

John
1234567890
Ophthalmologist

Wellness Exam

ALVAREZ ZULUAGA, ESTEBAN

ID: 1034988763

DOB: 03-Nov-05

CZMI

Right / OD

SS: 10/10	02-Feb-24 12:56 PM	Macular Cube 512x128	02-Feb-24 12:57 PM	SS: 10/10
SS: 10/10	02-Feb-24 12:56 PM	Optic Disc Cube 200x200	02-Feb-24 12:57 PM	SS: 10/10

Left / OS



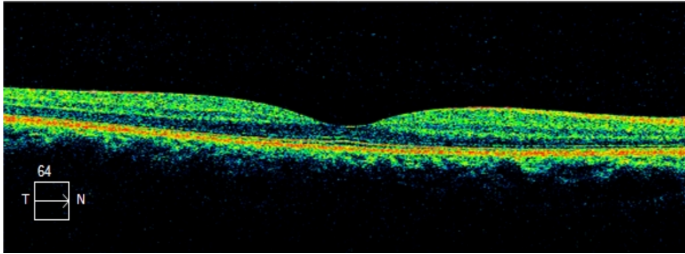

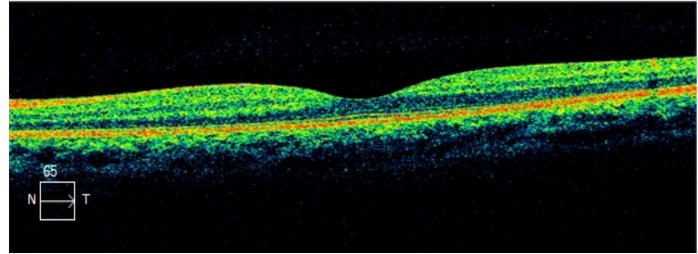

Nerve Fiber + Ganglion Cell Deviation

Retinal Nerve Fiber Layer Thickness

Nerve Fiber + Ganglion Cell Deviation



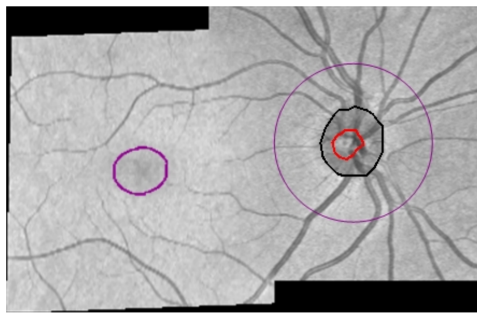

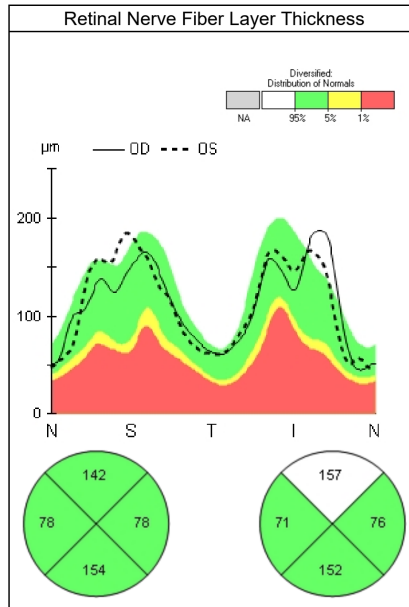

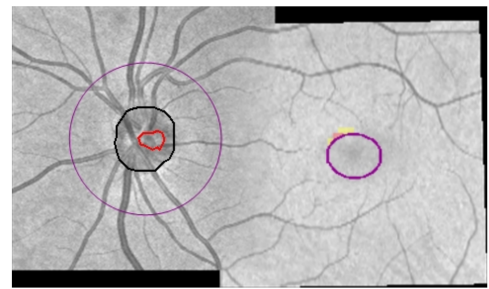

Macular Thickness vs. Normal

Macular Thickness vs. Normal

