Patient Name: David Miller	Patient ID: VG-P-1004	Age/Gender: 70 yrs / Male
Diabetes Type: Type 2	HbA1c: 9.1%	Attending Doctor: Dr. Rajesh Kumar

AI Prediction Result	Disease Severity Tier	Confidence Score	Clinical Risk
Proliferative DR	Critical	94.94%	Emergency

Retinal Fundus Image & Explainable AI (Grad-CAM Visual Heatmap)



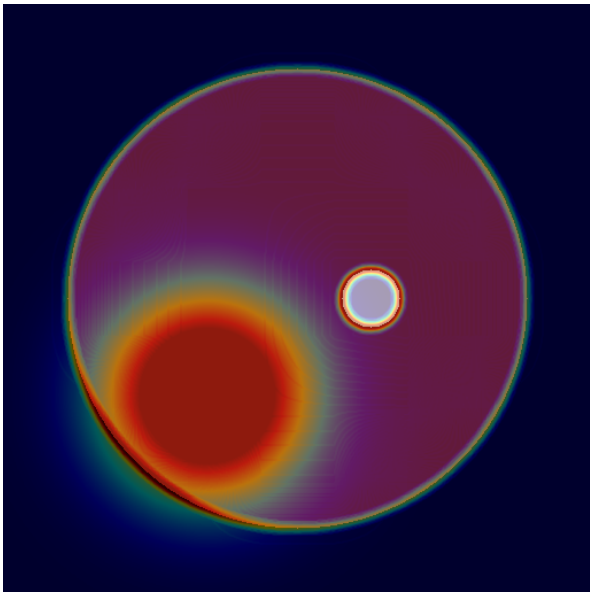

Personalized Medical Recommendations

- **Blood Sugar Target:** Immediate hospital-level glycemic stabilization under medical supervision.
- **Dietary Plan:** Supervised clinical renal & diabetic meal plan.
- **Eye Care Advice:** EMERGENCY RETINAL SPECIALIST EVALUATION. Anti-VEGF injections or vitrectomy may be required.
- **Exercise Guidance:** Strict bed rest or minimal walking as advised by retina specialist.
- **Recommended Follow-up:** IMMEDIATE (Within 24-48 Hours)

■■ **WARNING: CRITICAL WARNING:** Severe risk of permanent blindness or vitreous hemorrhage. Seek emergency eye care immediately.



Scan QR Code for Digital Authenticity Verification

This report is AI-generated and verified by an authorized clinician. VisionGuard Medical AI Platform v2.0

Verified Doctor
Dr. Rajesh Kumar