(a) OCT B-scan -- GT: glaucoma=yes



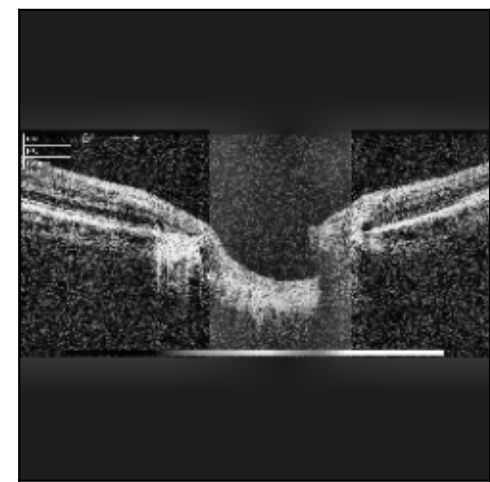

(b) ILM annotation



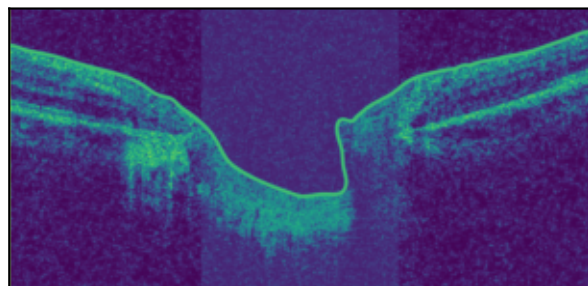

(c) Grad-CAM -> CNV, p=0.97



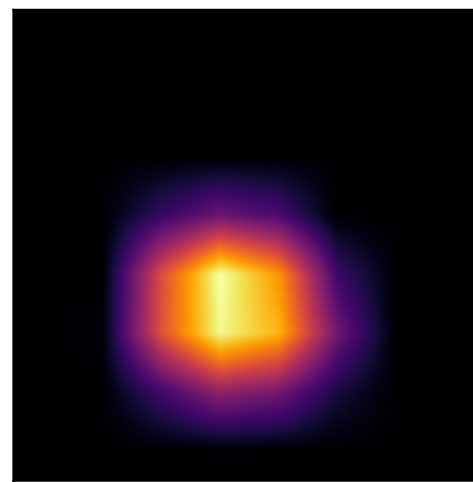

(d) Overlay



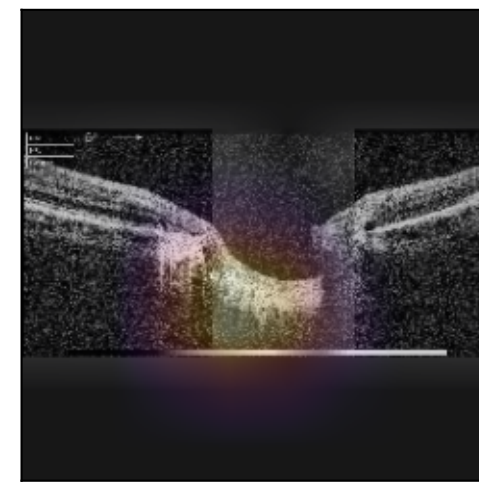

(a) OCT B-scan -- GT: glaucoma=yes



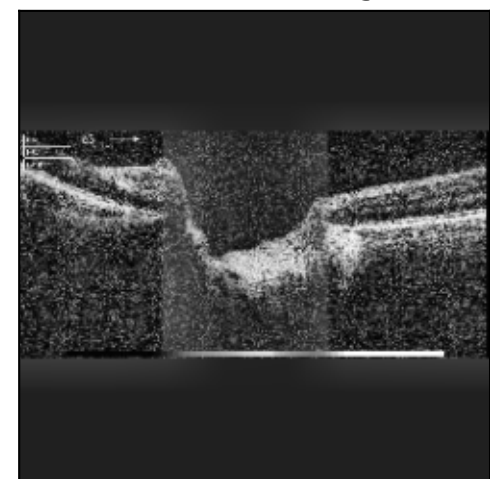

(b) ILM annotation



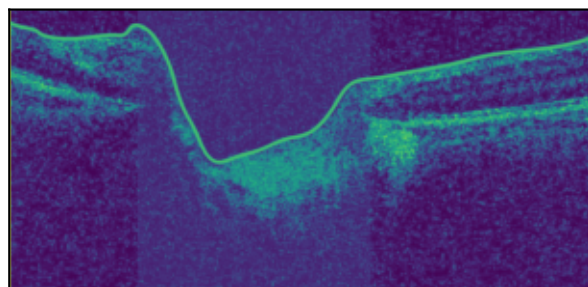

(c) Grad-CAM -> CNV, p=0.96



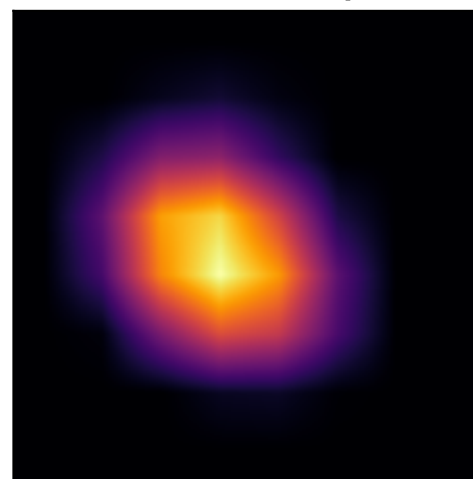

(d) Overlay



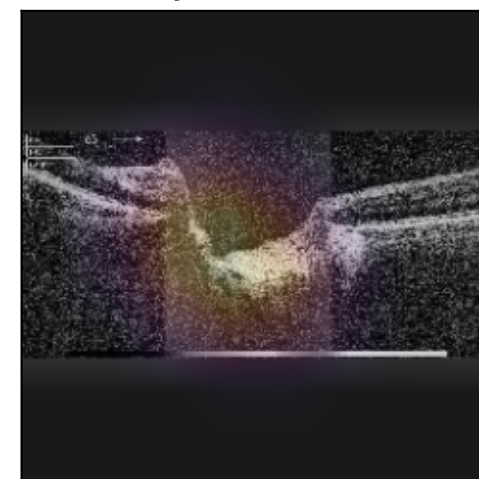

(a) OCT B-scan -- GT: glaucoma=no



(b) ILM annotation



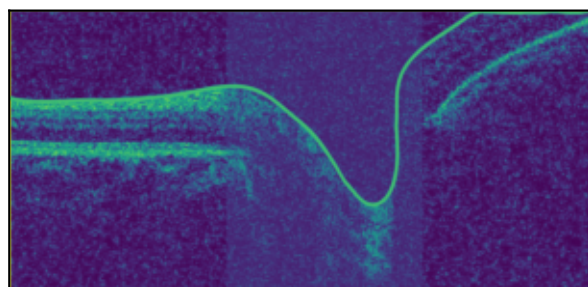

(c) Grad-CAM -> NORMAL, p=0.50



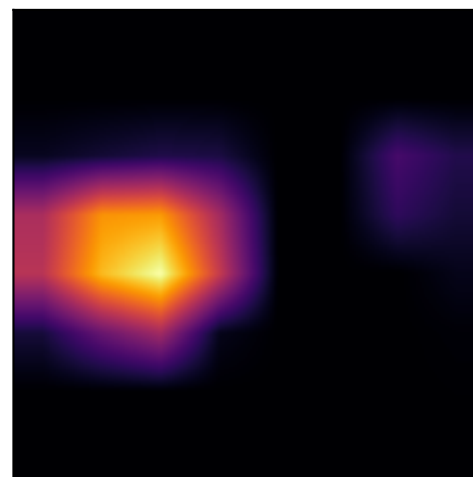

(d) Overlay



(a) OCT B-scan -- GT: glaucoma=no



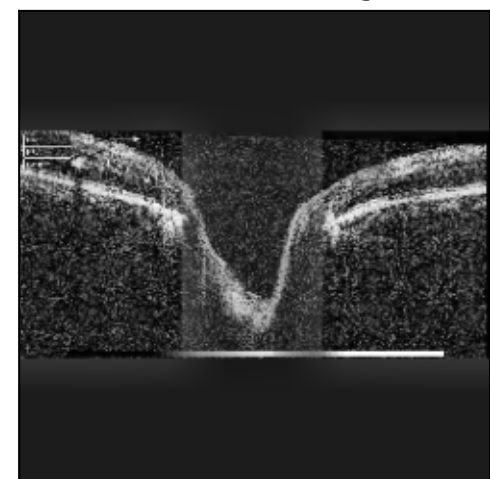

(b) ILM annotation



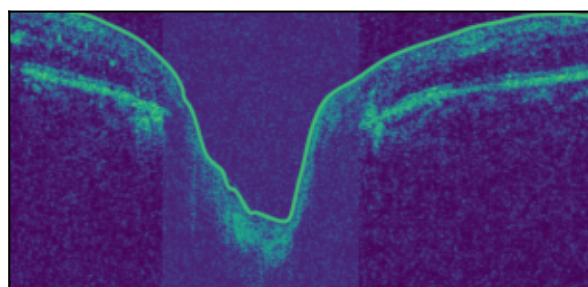

(c) Grad-CAM -> NORMAL, p=0.61



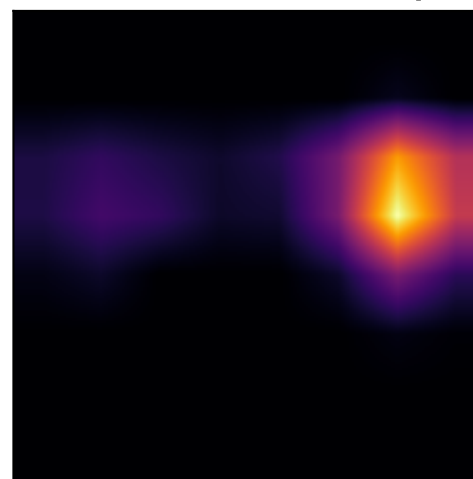

(d) Overlay

