

Medical AI Radiology Report

Patient Name: Riya

Age: 25

Gender: female

Uploaded Scan:



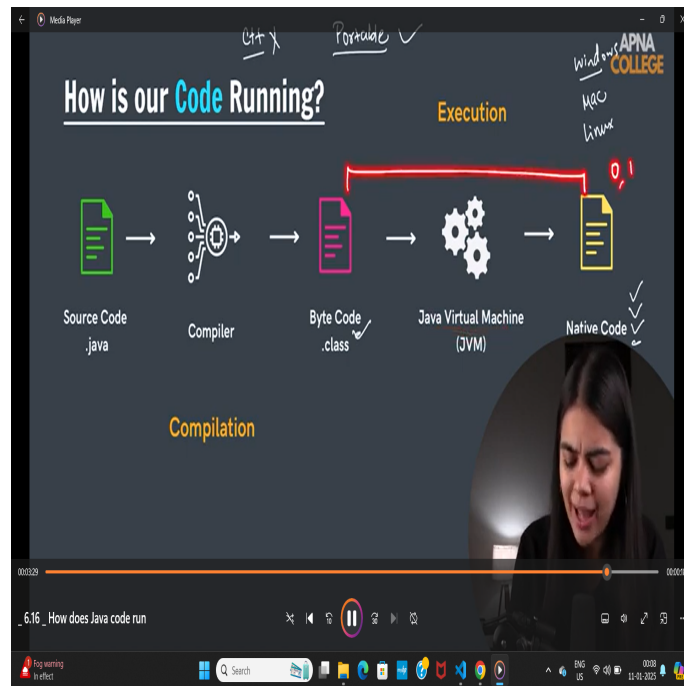

AI Findings:

Image analyzed: Screenshot (1).png

- No obvious fracture line detected
- Lung fields appear clear
- Cardiac silhouette normal
- No acute abnormality noted

AI Impression:

Normal radiographic appearance.
Clinical correlation recommended.

Final Doctor Report:

Not yet finalized