Practical lower anatomy**1- Identify this spot ?**

Spiral line

Lina aspera

Popliteal line

Gluteal line



2- Identify this spot ?



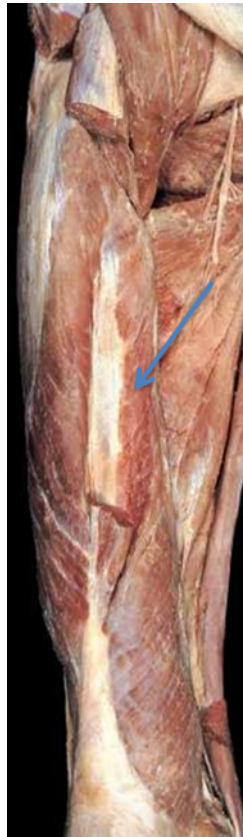

Vastus lateralis

Vastus intermedius

Rectus femoris

Vastus medialis

مدت آزمون: 12 بر اساس دفترچه کاربر Lower limbs practical: آزمون**3- Identify this spot ?**

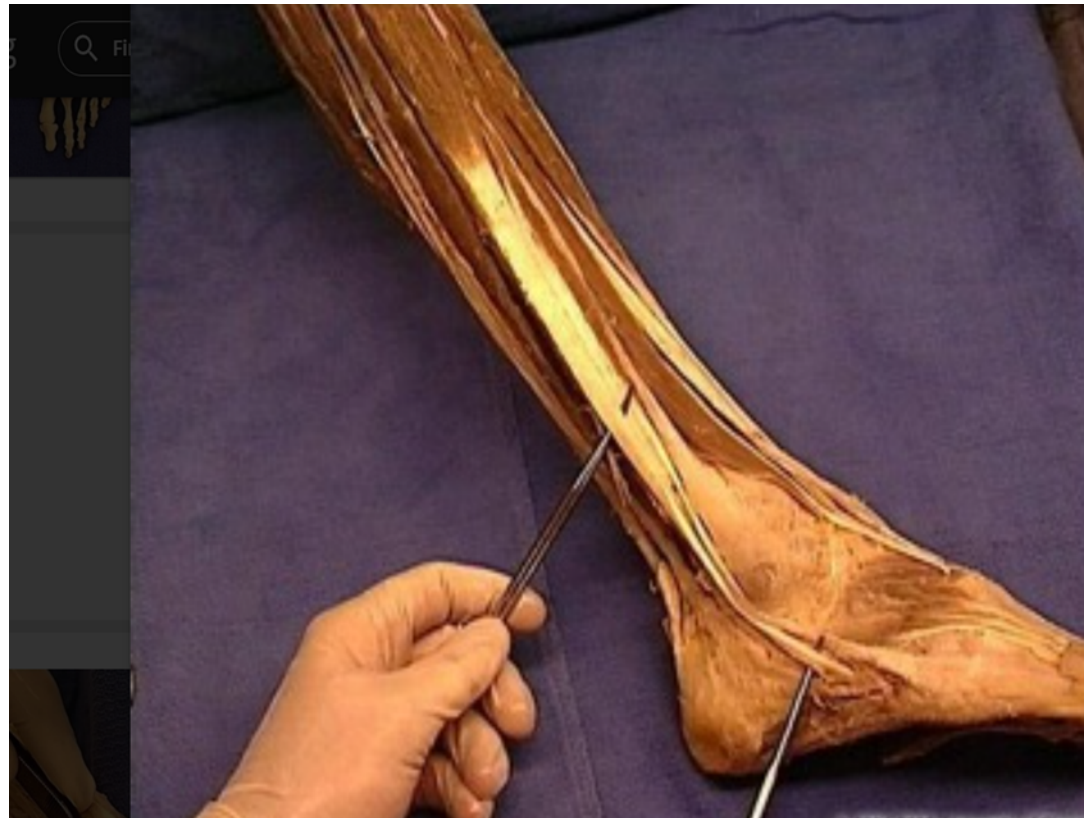

Proneus brevis

Flexor halusis longus

Proneus tertius

Proneus longus



4- Identify this spot ?



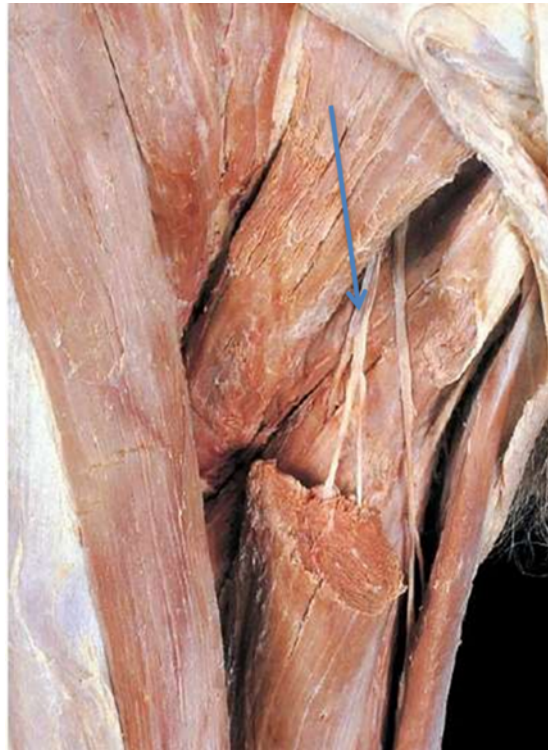

Nerve to vastus medialis

Sartorius nerve

Obturator Nerve

Femoral Nerve



5- Identify this spot ?



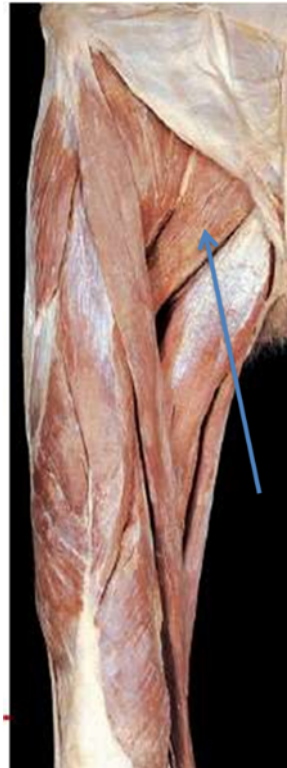

iliacus

Adductor longus

Psoas major

Pectineus



6- Identify this spot ?



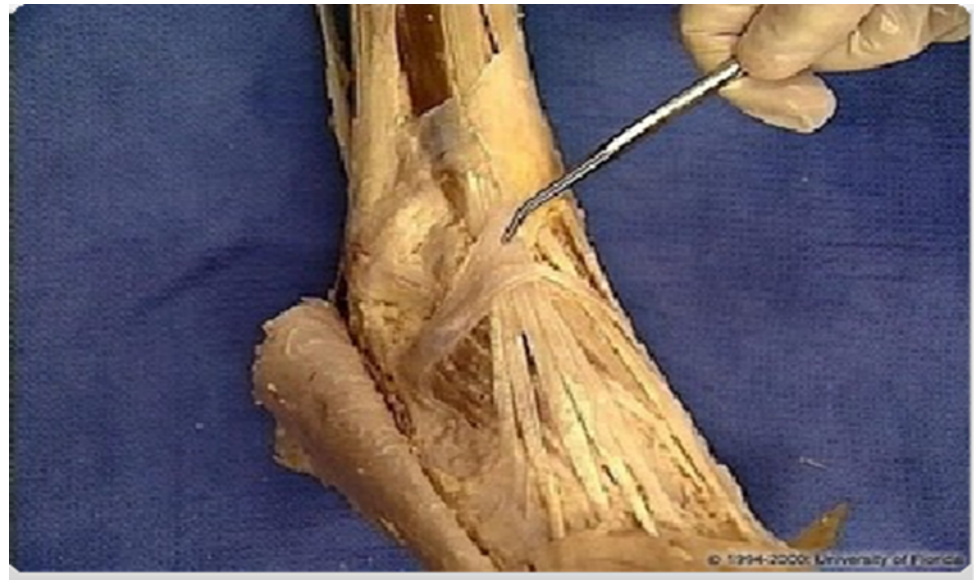

Inferior peroneal retinaculum

Superior peroneal retinaculum

Flexor retinaculum

✓ Inferior Extensor retinaculum

7- Identify this spot ?



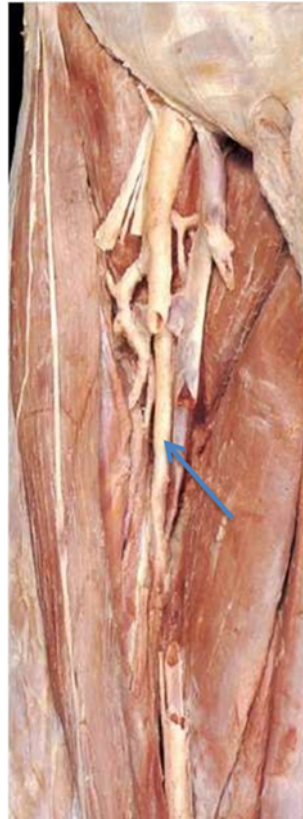

Deep femoral artery

Femoral vein

First perforating Artery

Femoral Artery

مدت آزمون: 12 بر اساس دفترچه کاربر Lower limbs practical: آزمون

8- What are the name of muscles which are marked by purple color



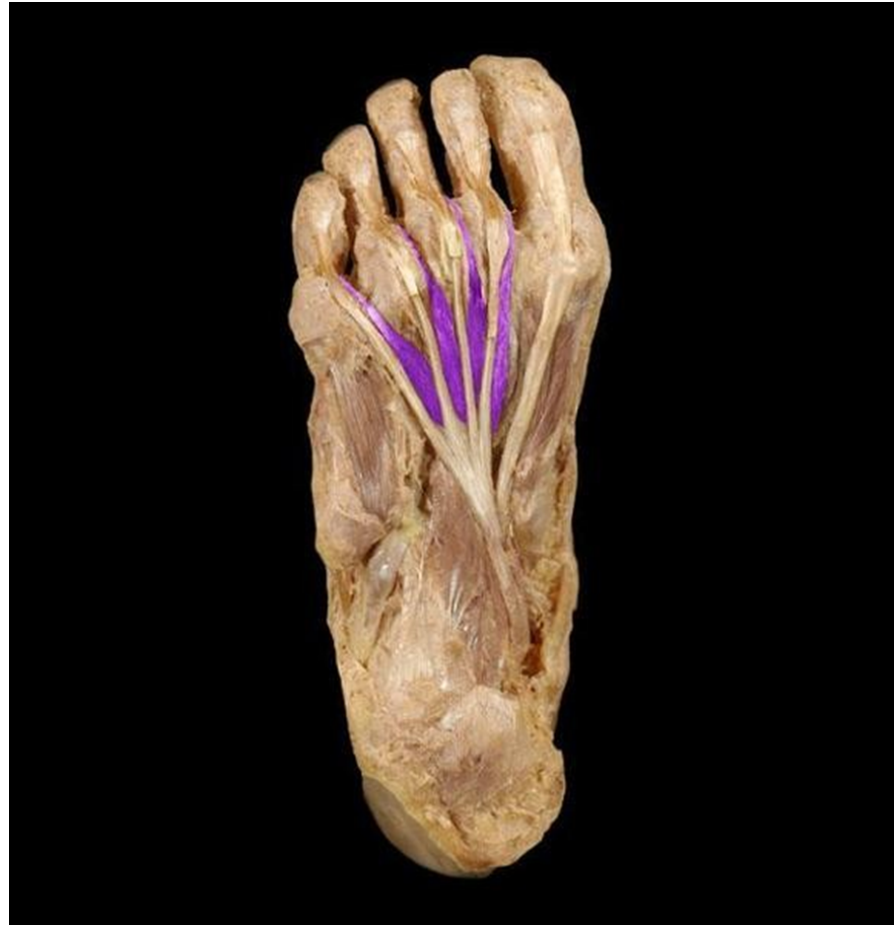

Flexor digitorum brevis

Plantar interosseous

lumbrical

Dorsal interosseous



9- Identify this spot ?



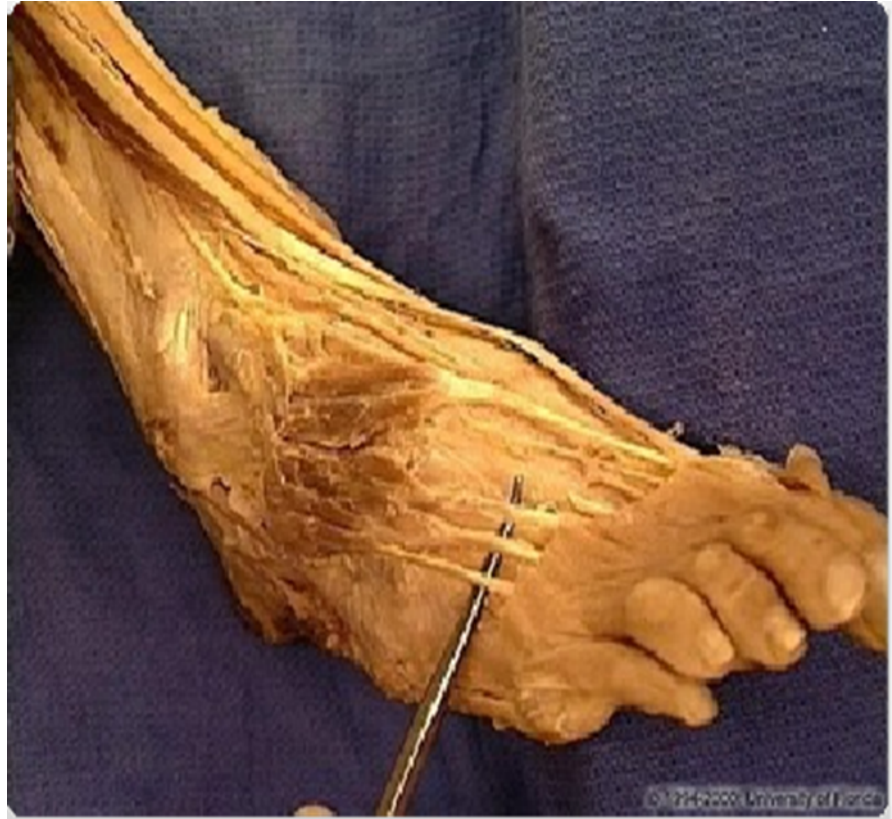

Peroneus tertius

✓ Extensor digitorum brevis

Extensor digitorum longus

Flexor digitorum longus

10- Identify this spot ?



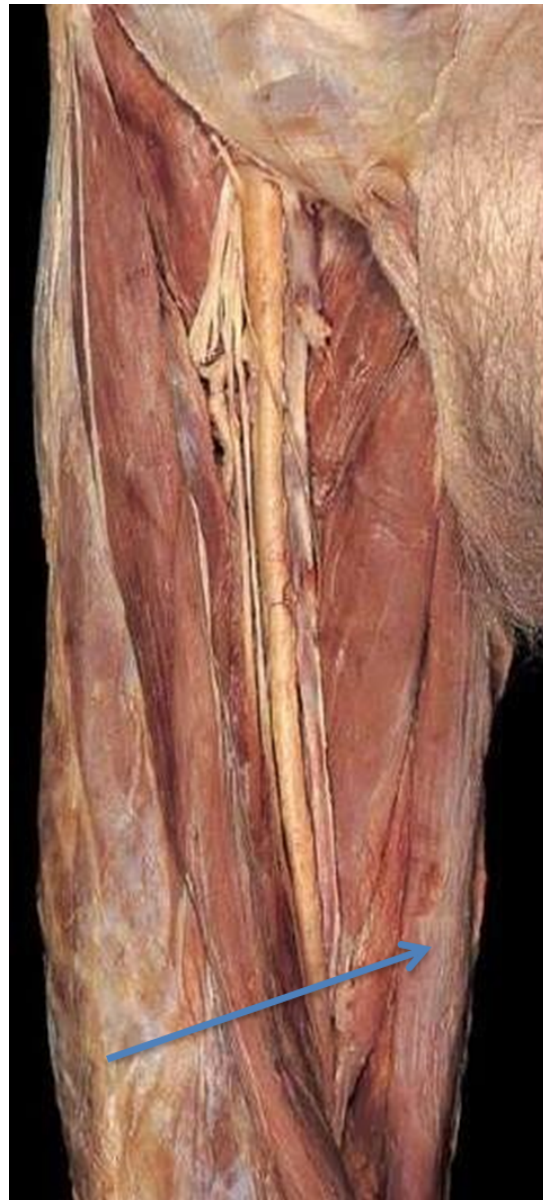

Gracilis

مدت آزمون: 12 بر اساس دفترچه کاربر Lower limbs practical: آزمون

Adductor longus

Adductor brevis

Adductor magnus

11- Identify this spot ?



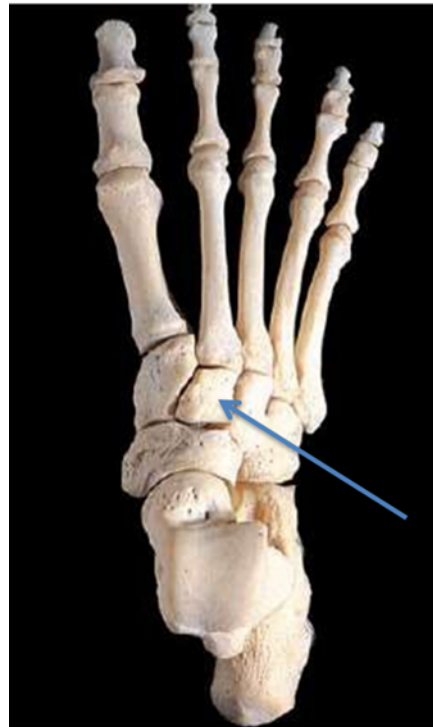

talus

navicular

✓ Medial cuneiform

Cuboid

12- Identify this spot ?



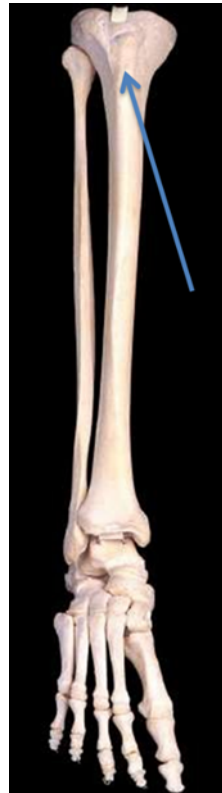

Condylar eminence

Soleal line



Tibial tuberosity

Ant border tibia

13- Identify this spot ?



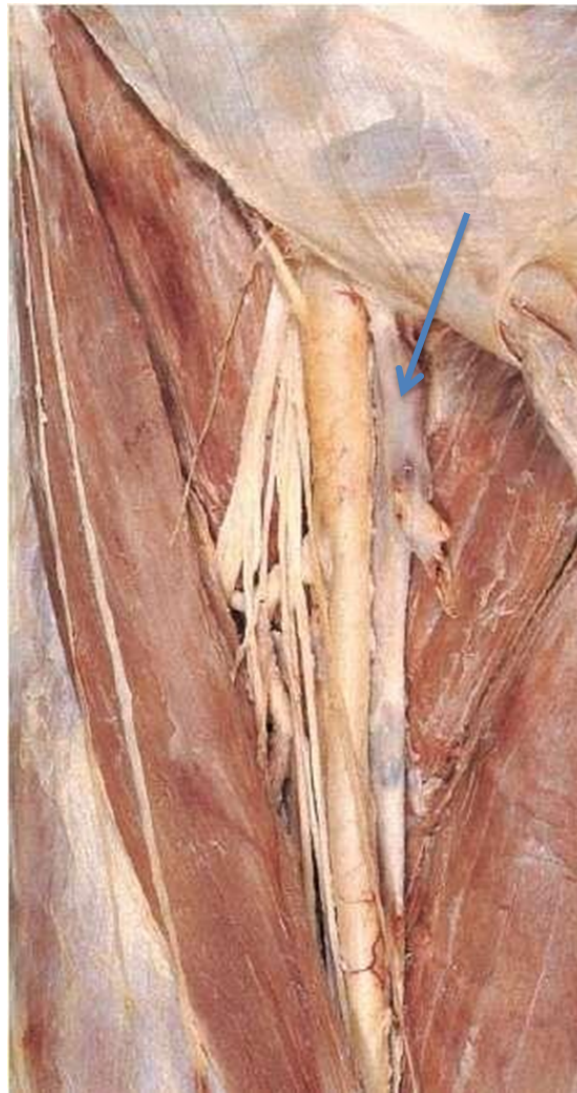

Femoral Artery

Femoral Nerve

Deep femoral Artery

مدت آزمون: 12 بر اساس دفترچه کاربر Lower limbs practical: آزمون

Femoral Vein

14- Identify this spot ?

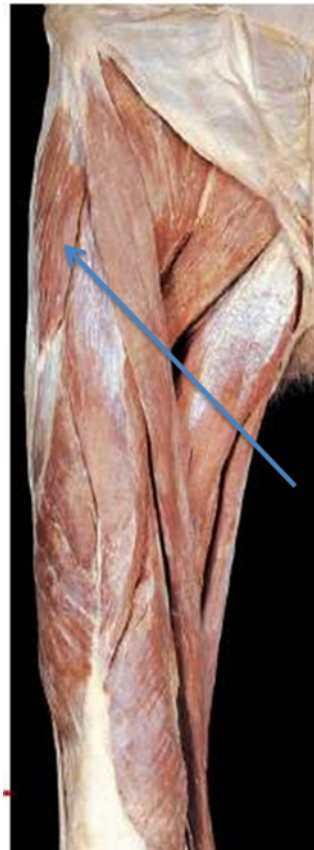

Tensor fascia lata

Sartorius

Vastus lateralis

Gracilis