

Histology practical final exams

Prepared by

Dr. Noor Alhuda Ammar

Dr. Kumait kabbani

Dr. Yahya Salim Talib

28/ 1 / 2024

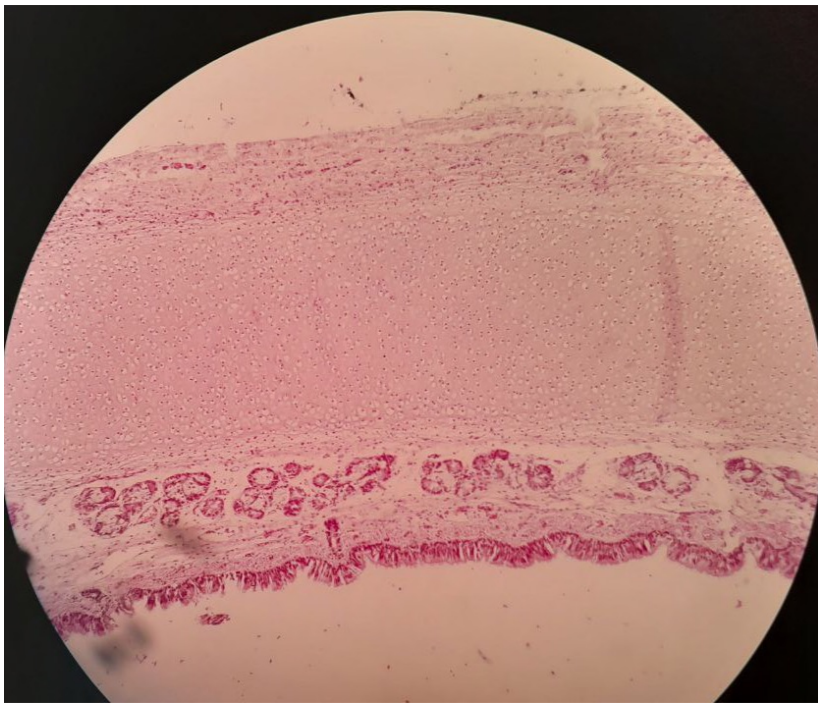

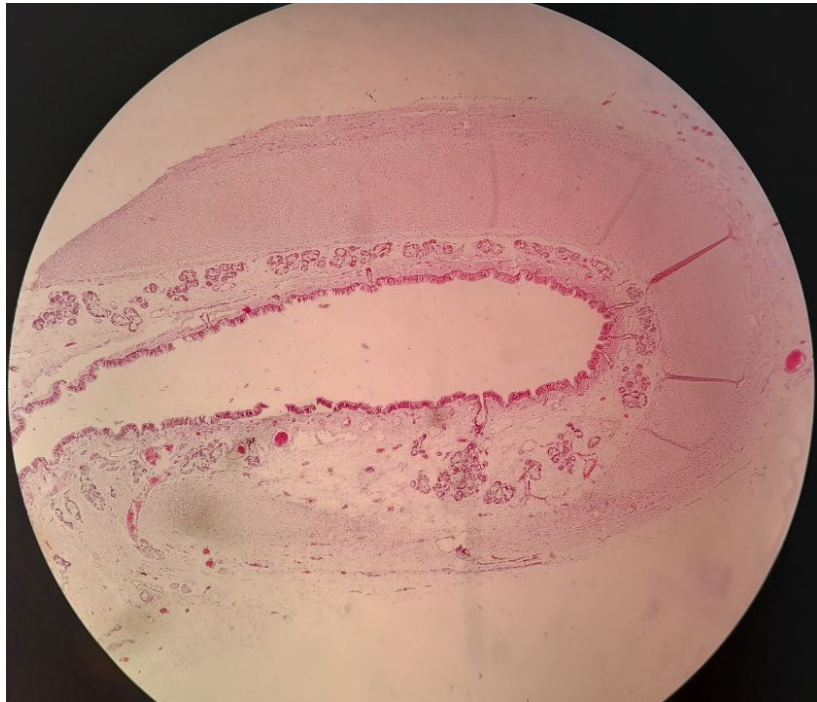

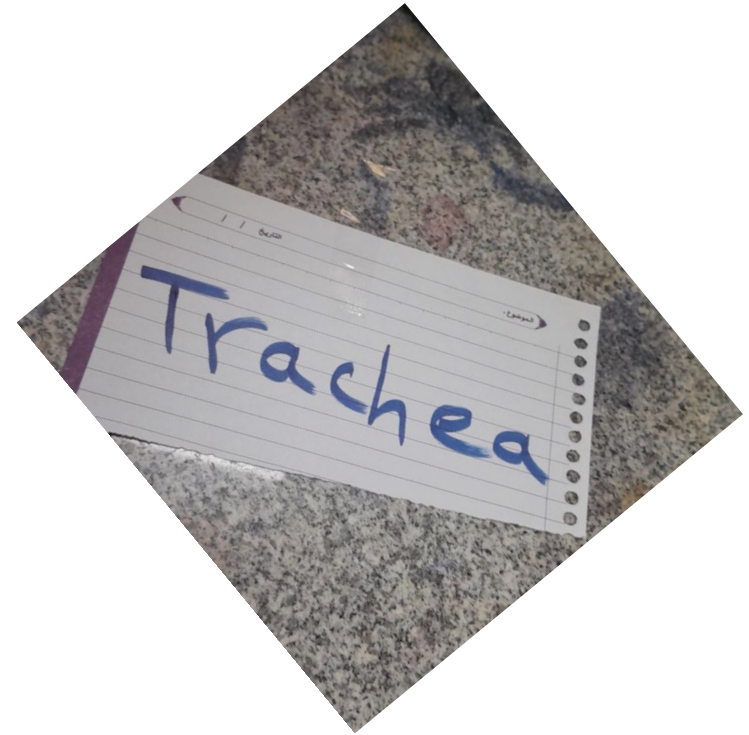

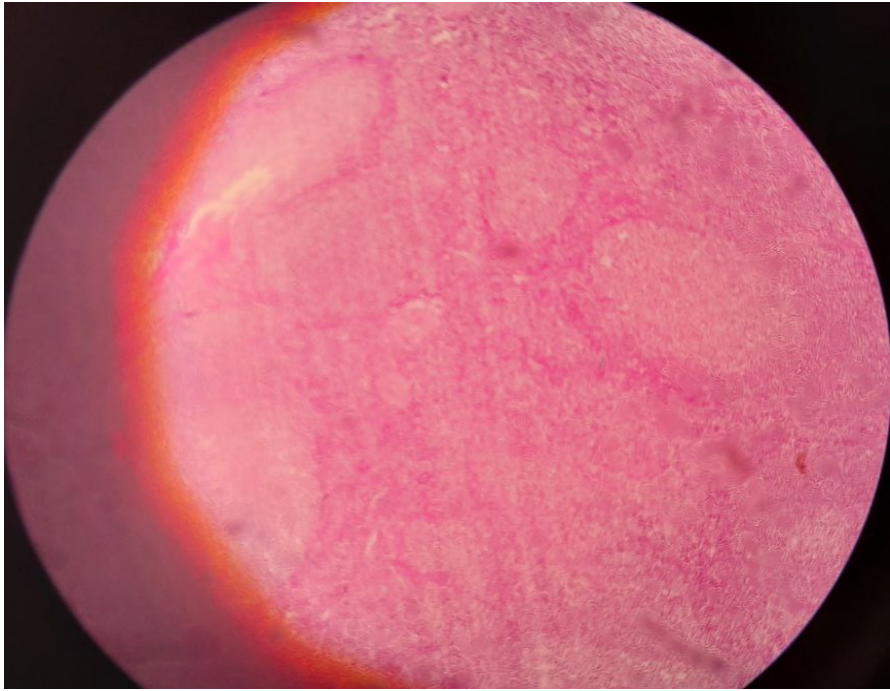

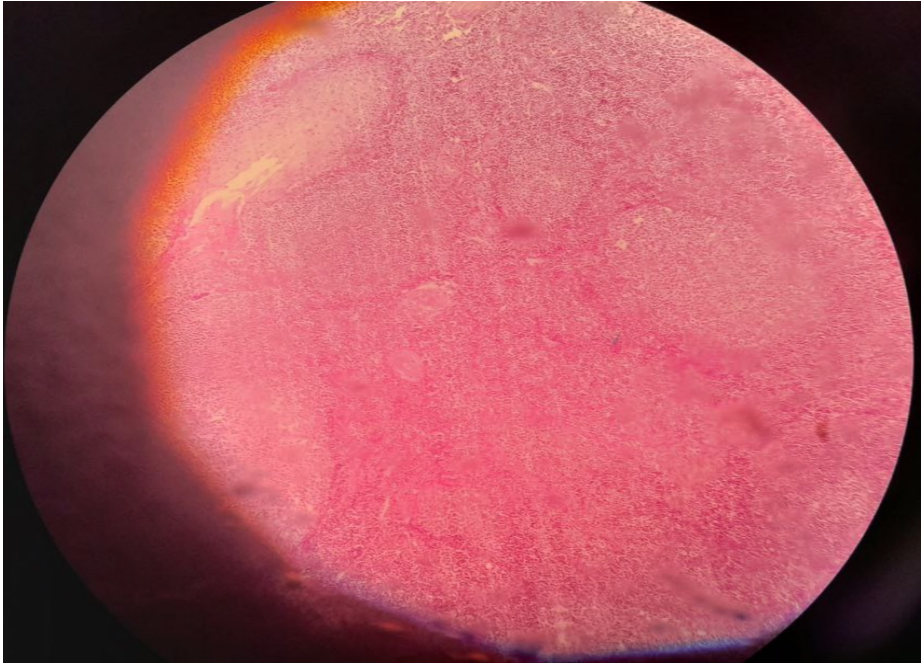

Tonsil











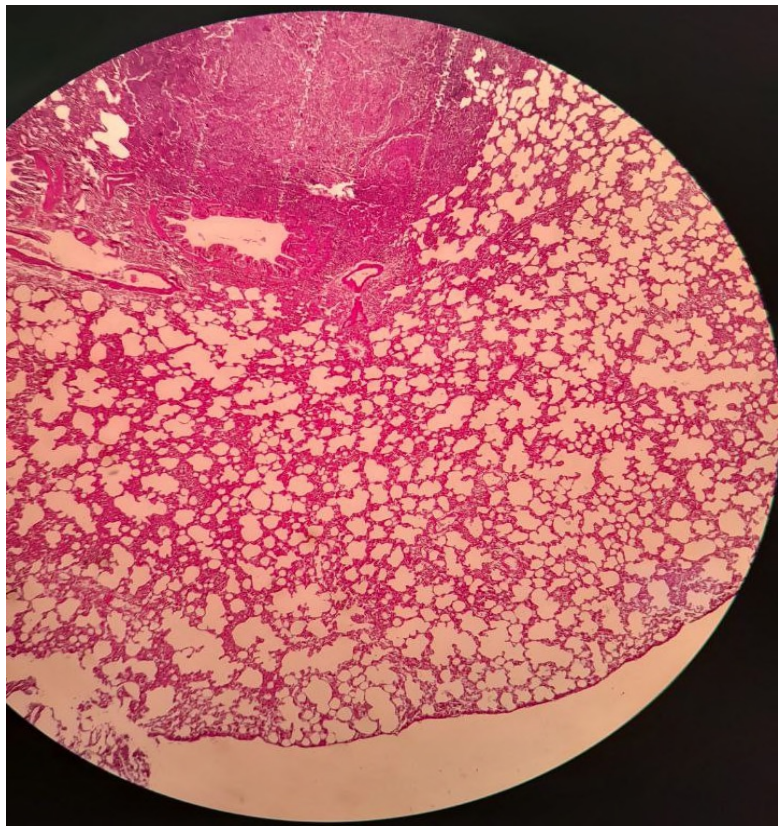

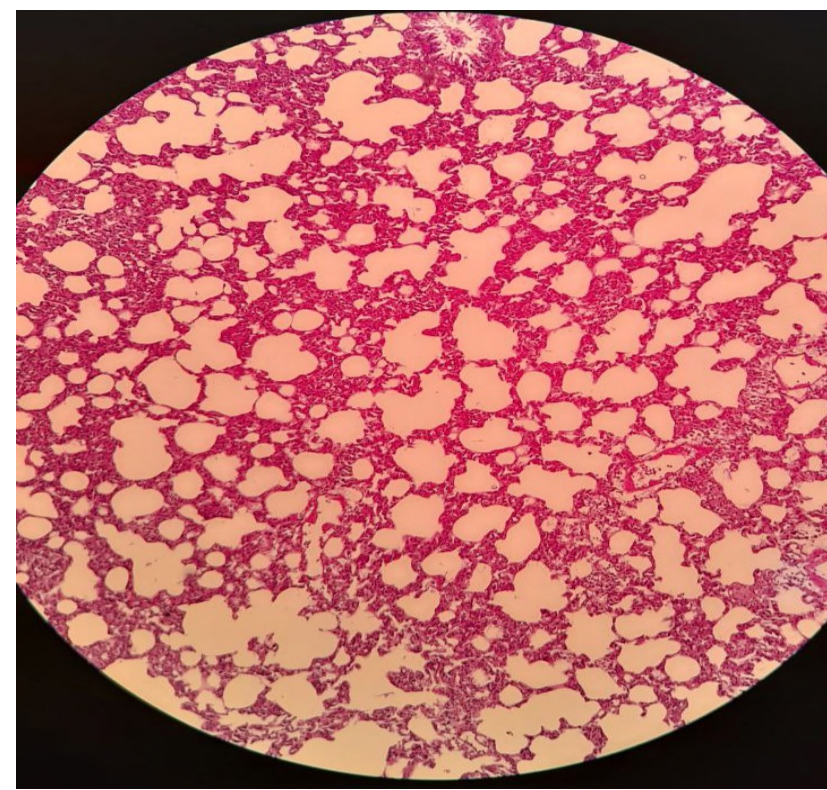

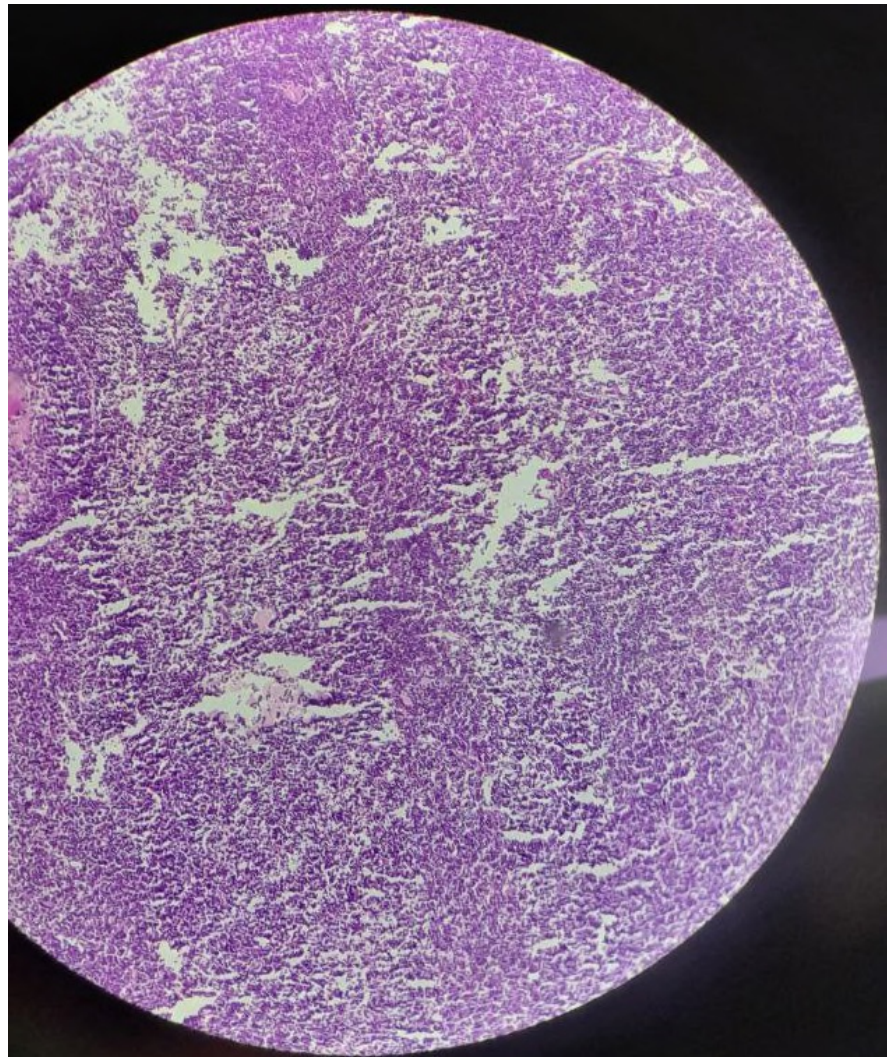

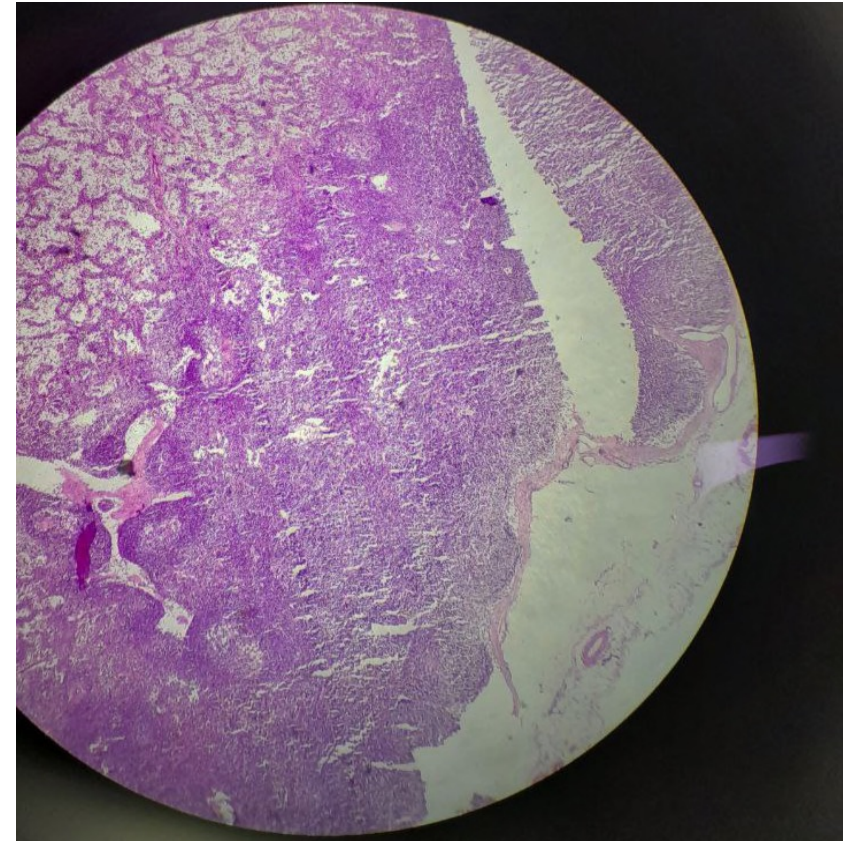

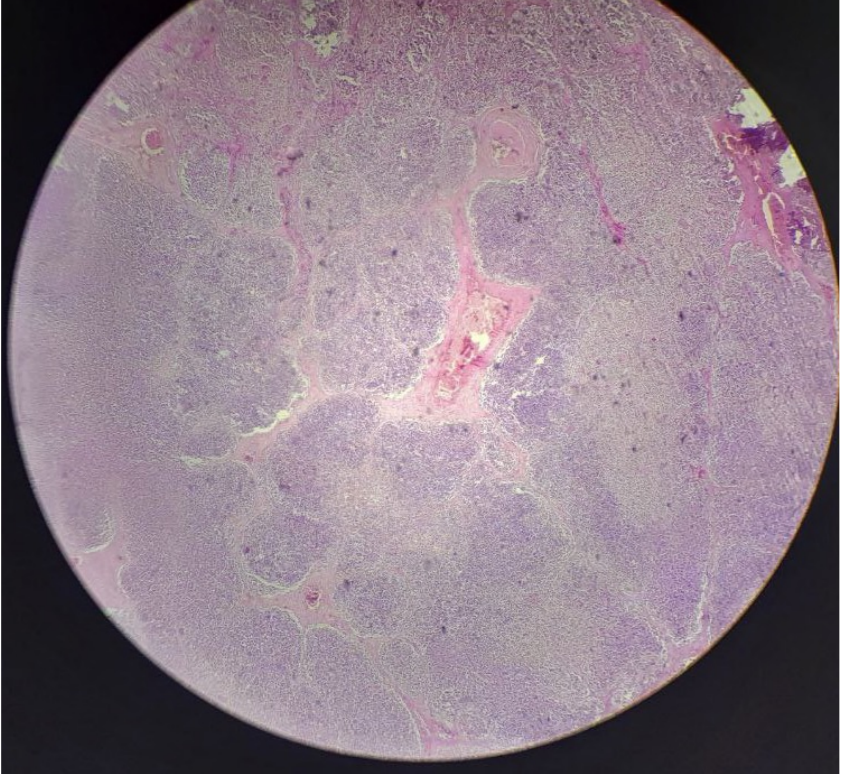

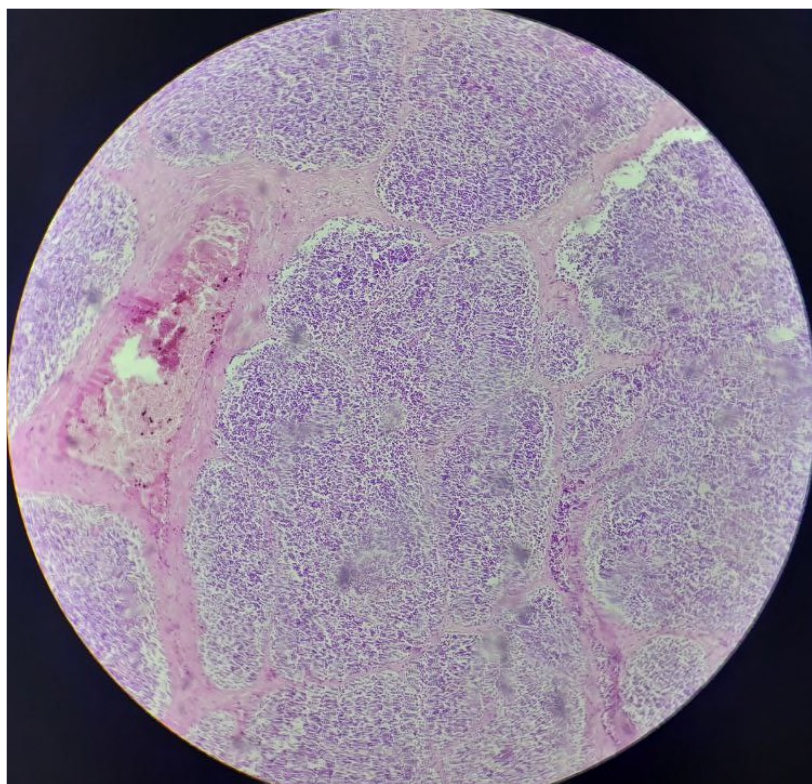

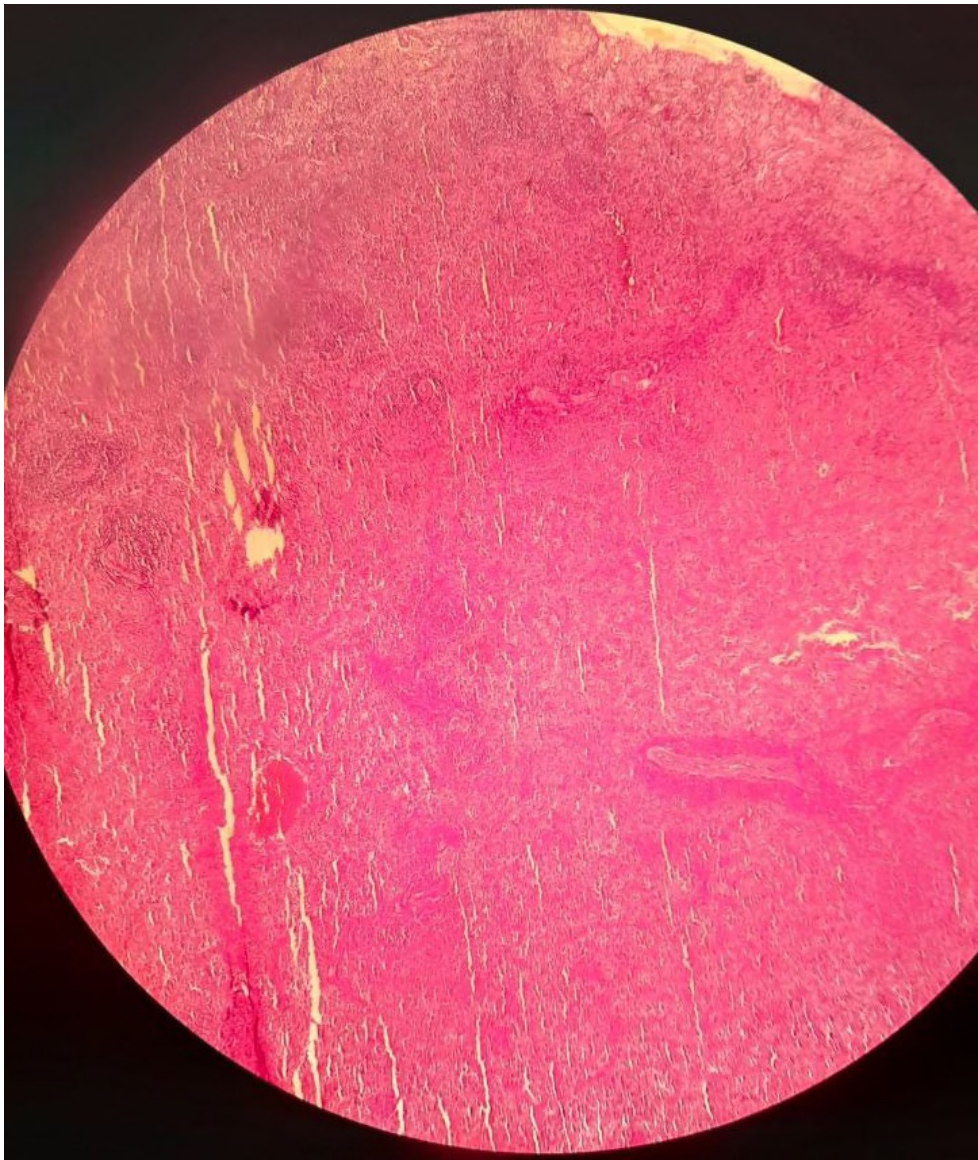

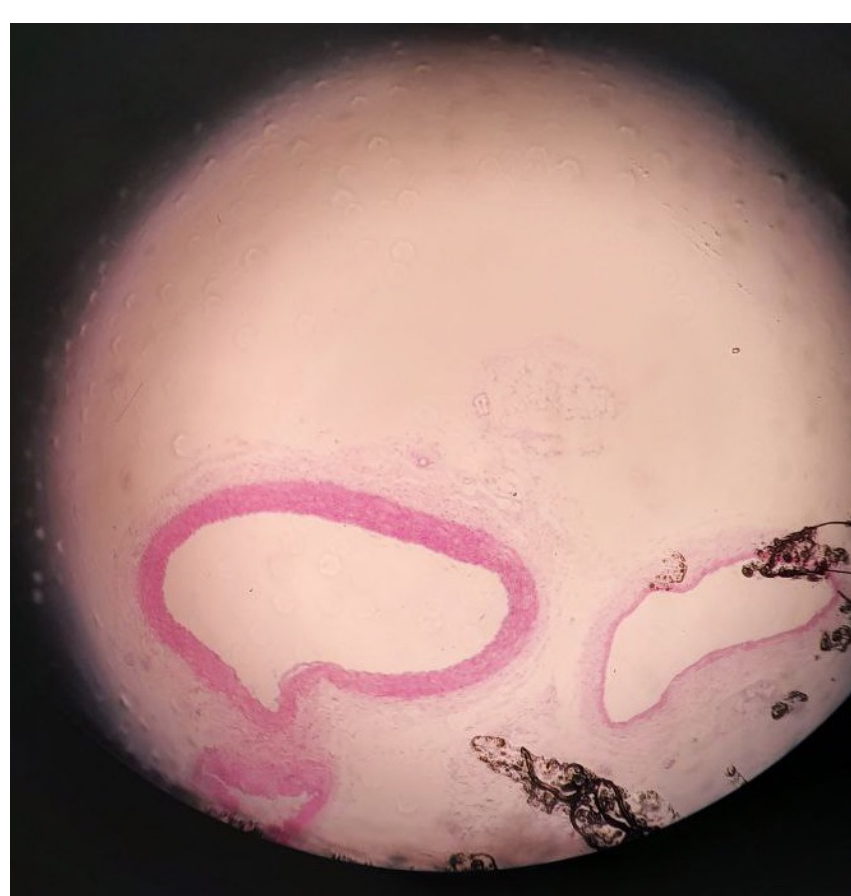

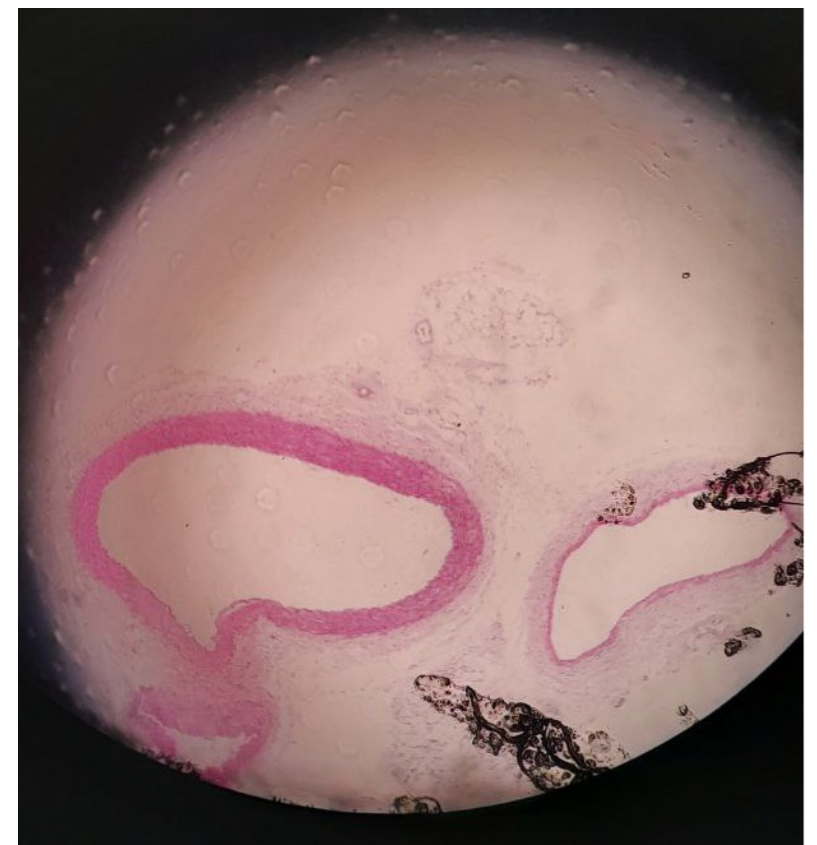

Vein
and artery

Artery } circulatory (1)
Vein }

Thymus } Lymphoid (2)
Spleen }
Tonsil }
Lymph nodes }

Trachea } Respiratory (1)
Lung }

only
name
is needed

Vein: wall is thinner than artery (no elastic lamina)

Artery: Only muscular artery (Has elastic lamina)

Lymphoid: Are purple
Have nucleus

Thymus: Has lobules
Pink trabecula
Hassal's bodies (pink, round, layered,
no organelles)

Lymph node: cortex: lymph nodules (center is
lighter than periphery)

Medulla: Has cords



Spleen: Red pulp = Is purple

white pulp: Has red spots

Tonsil: Has epithelial tissue (stratified squamous epithelium)

Trachea: Pseudostratified epithelium



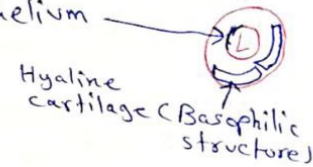

Lung: Alveoli Poorly colored



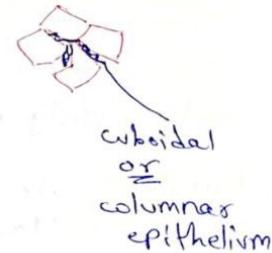

-
- | | | |
|------------|---------------|-----------|
| 1- Artery | 2- Vein | 3- Thymus |
| 4- spleen | 5- Lymph node | 6- Tonsil |
| 7- Trachea | | |

أدعو لنا

Please pray for us

