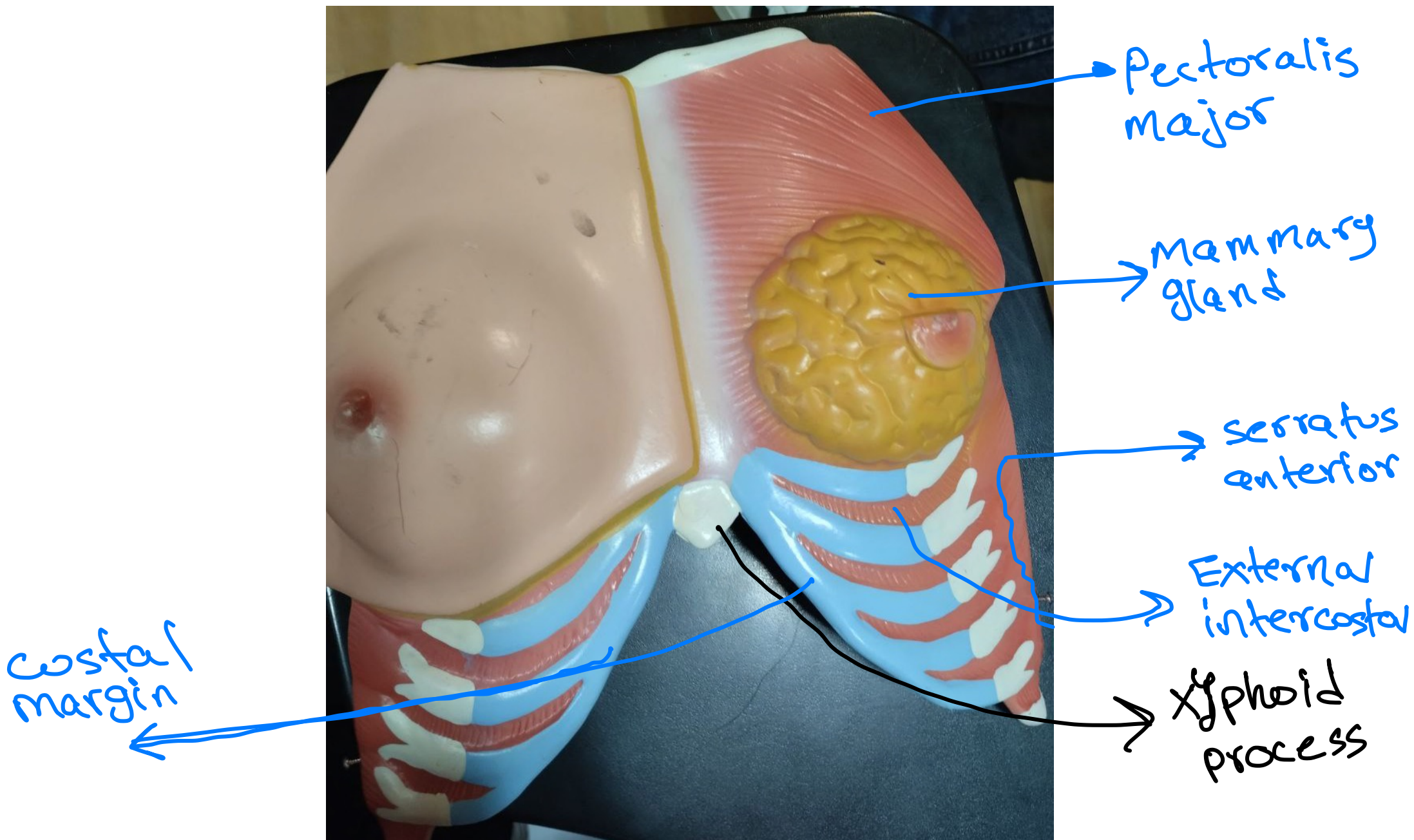
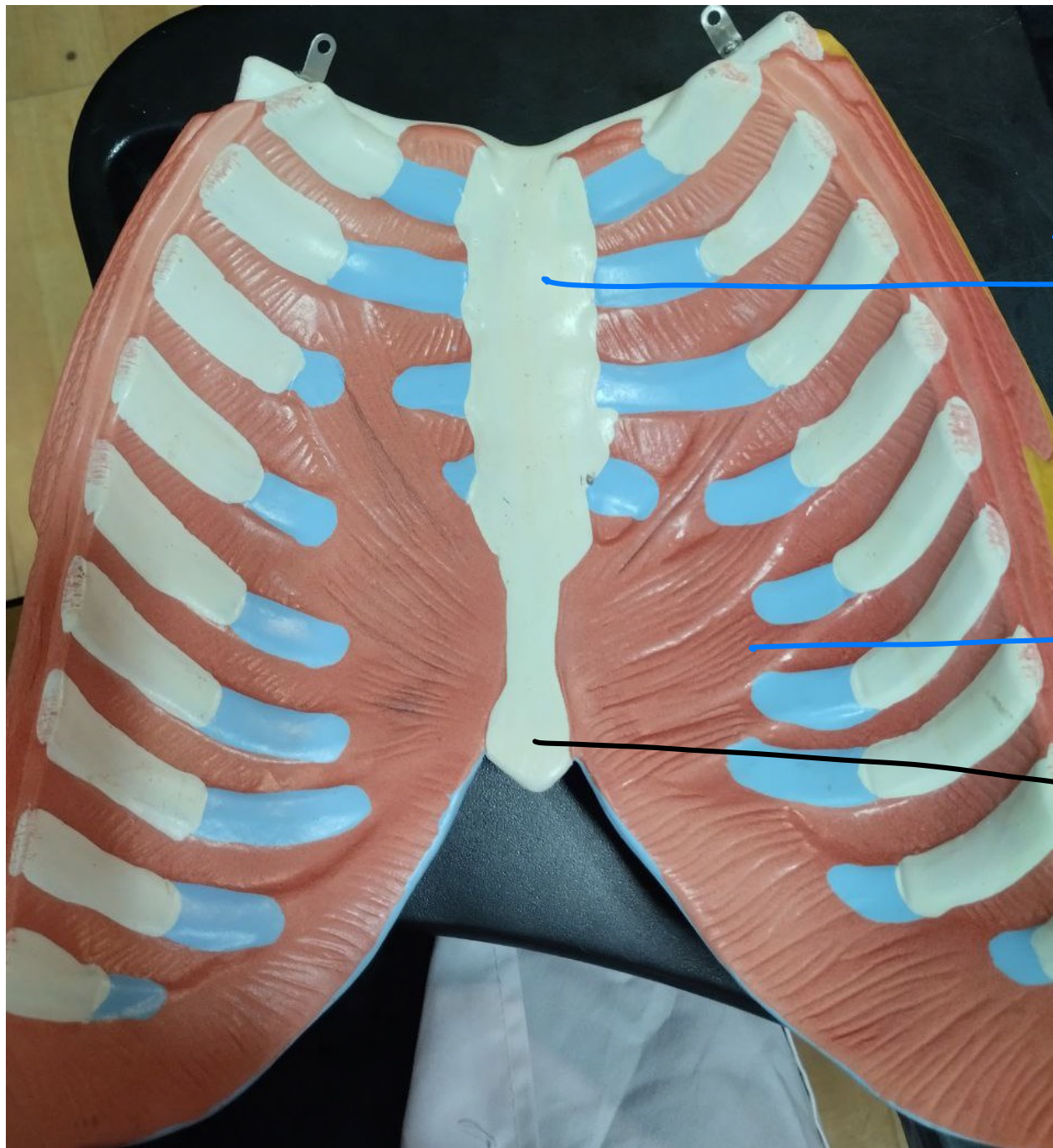








Body of
Sternum

Transverse
Thoracis

Xyphoid
Process

Rhomboid minor

Rhomboid major

Levator
Scapula

Supra
spinatus
spine of
scapula
Intra
spinatus

Erector
spinae

Serratus
posterior
inferior



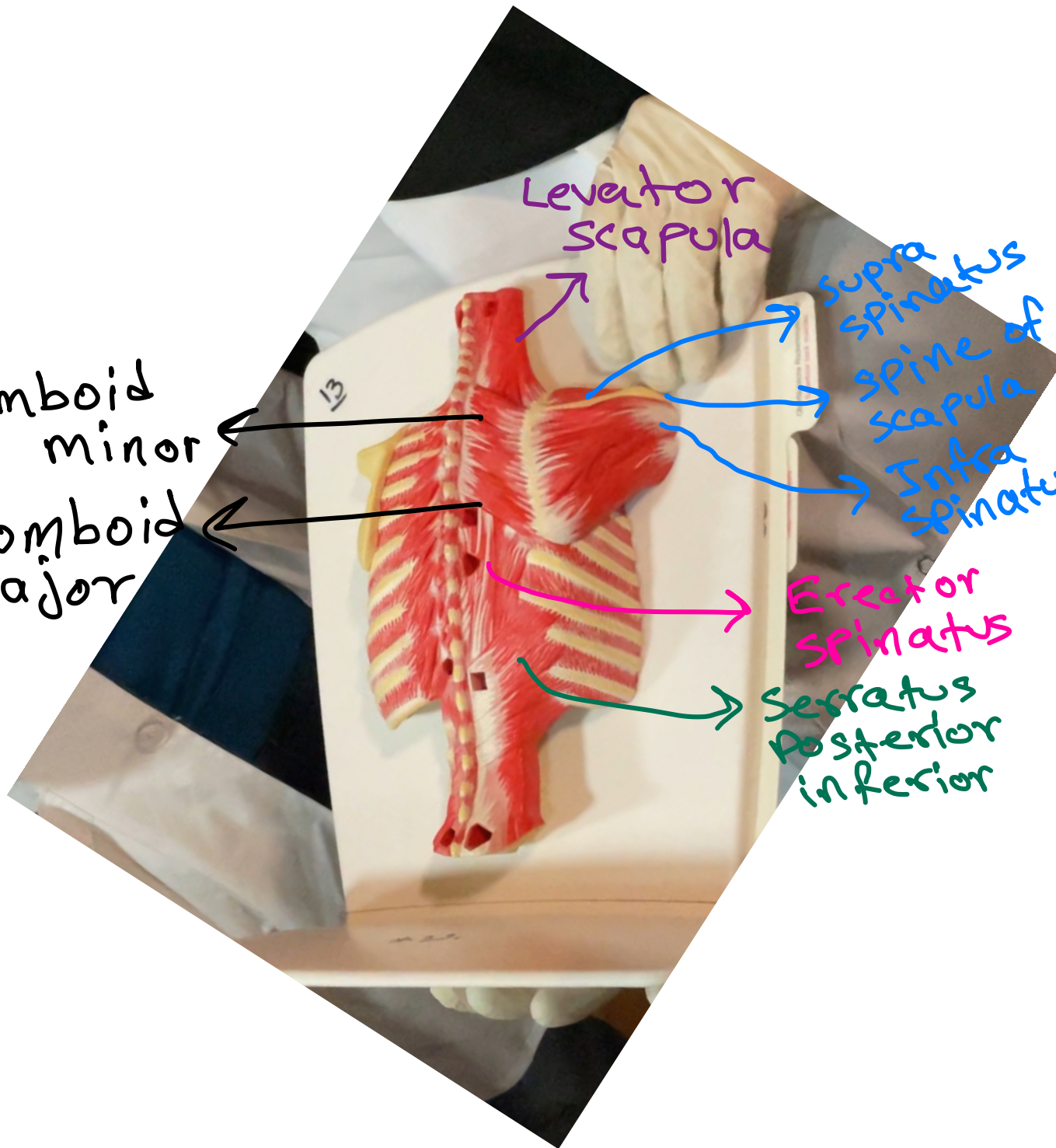

Thyroid membrane

Adam's
apple

Thyroid
cartilage

oblique
line

Crico-
thyroid muscle

Trachea

Hyoid
bone

Internal
laryngeal nerve

Superior
laryngeal
artery

Superior
horn

Inferior
horn

Cricoid
cartilage



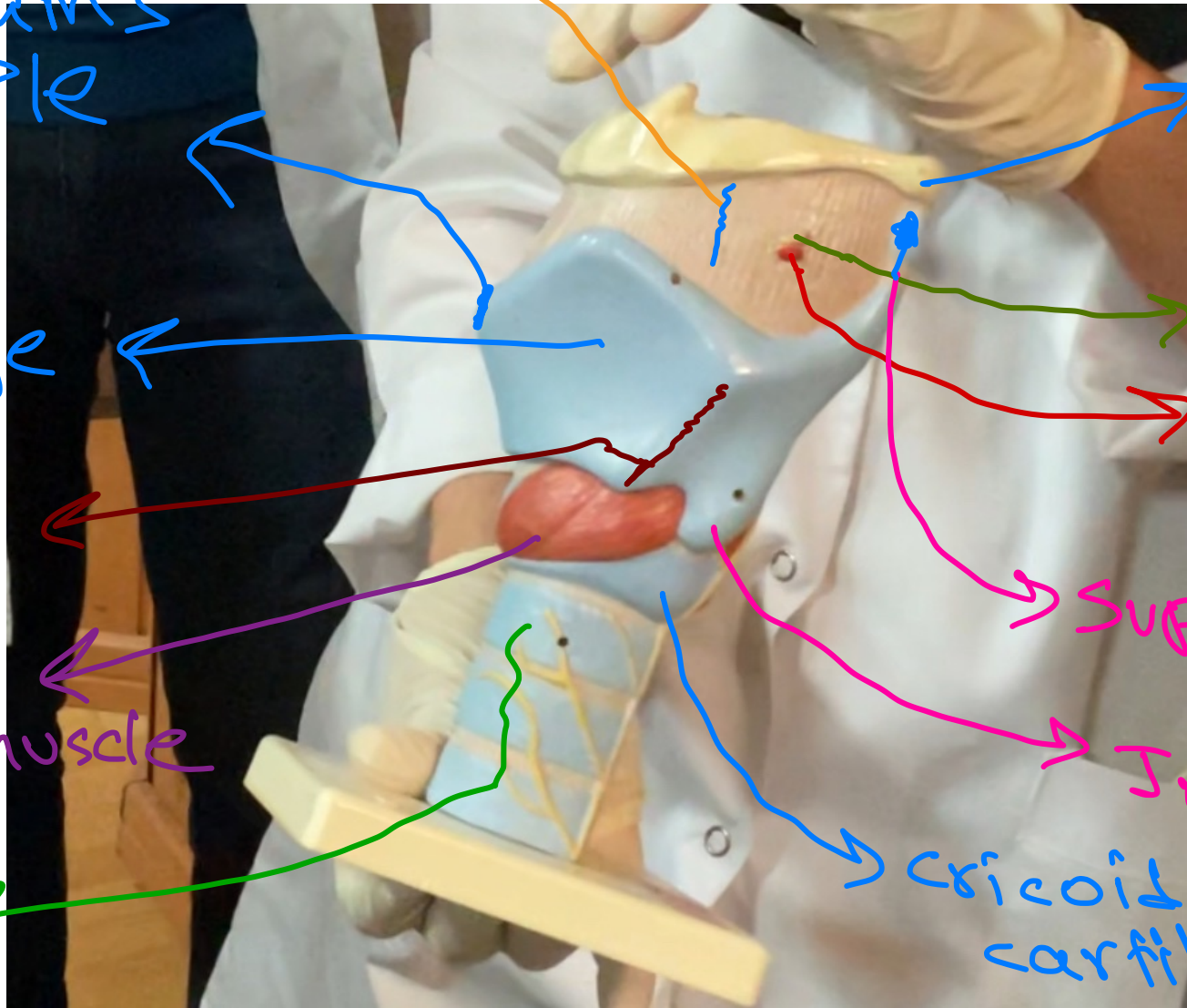

Epiglottis

Vestibule

Vestibular fold

Vocal fold

Infra-glottic region



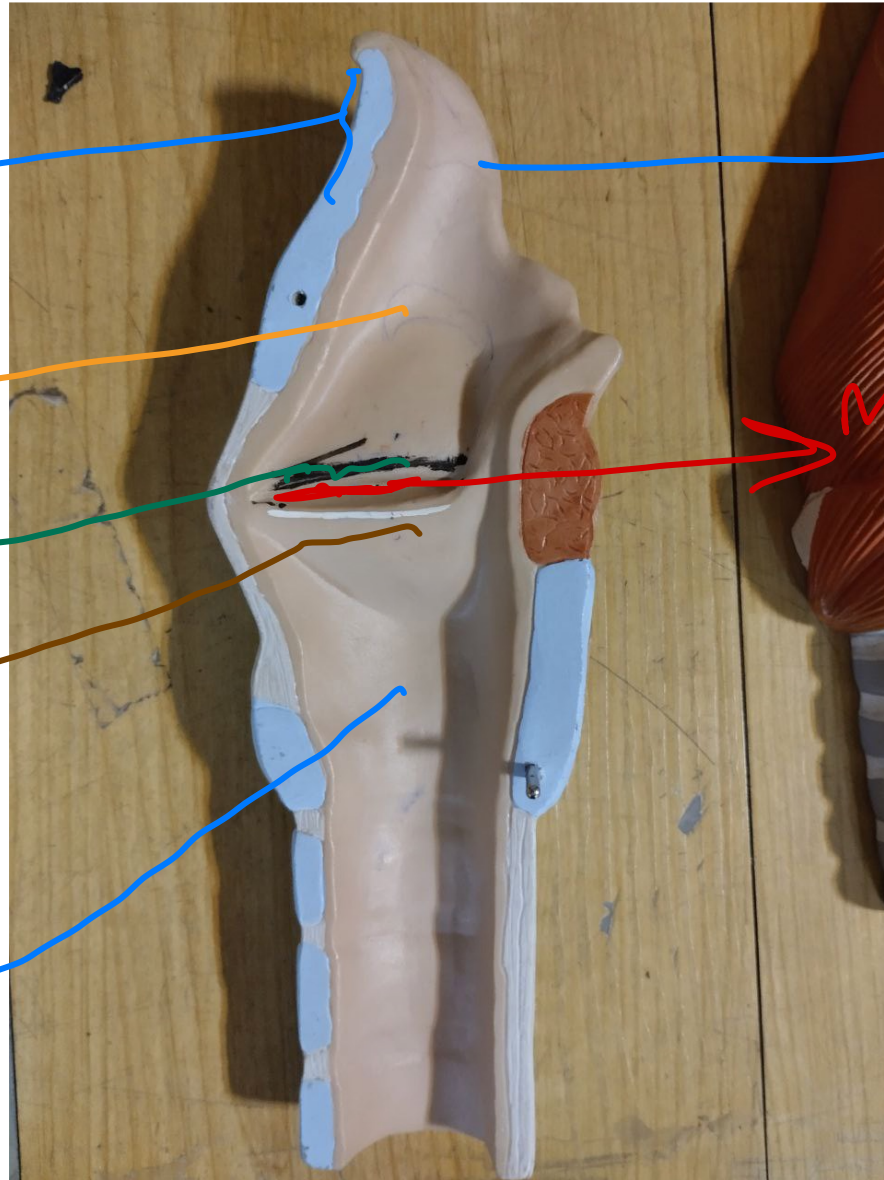

Arypepiglottic fold

Middle chamber



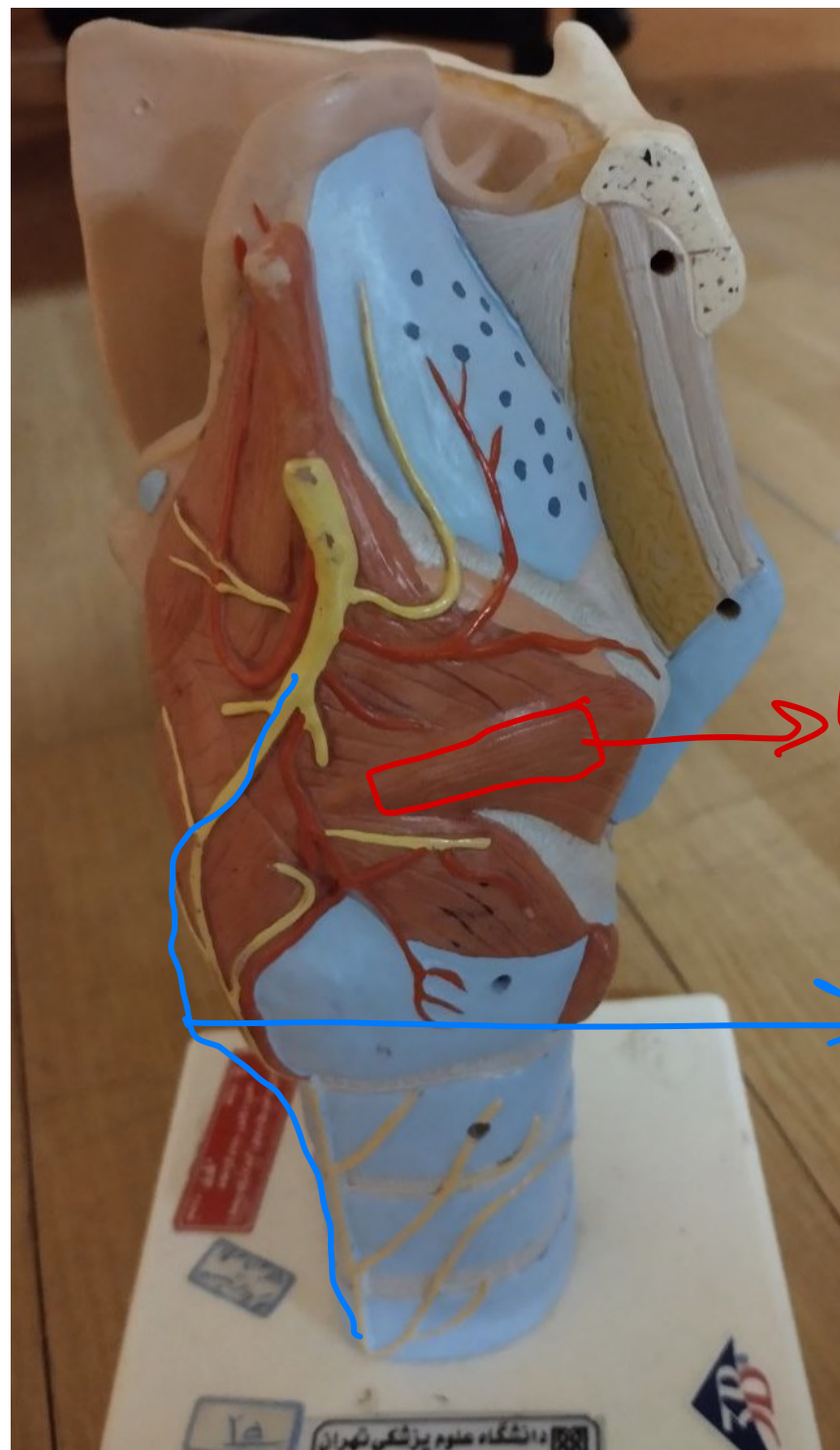

Lateral crico-
arythnoid
muscle

Recurrent
laryngeal
nerve

Transverse
arythnoid



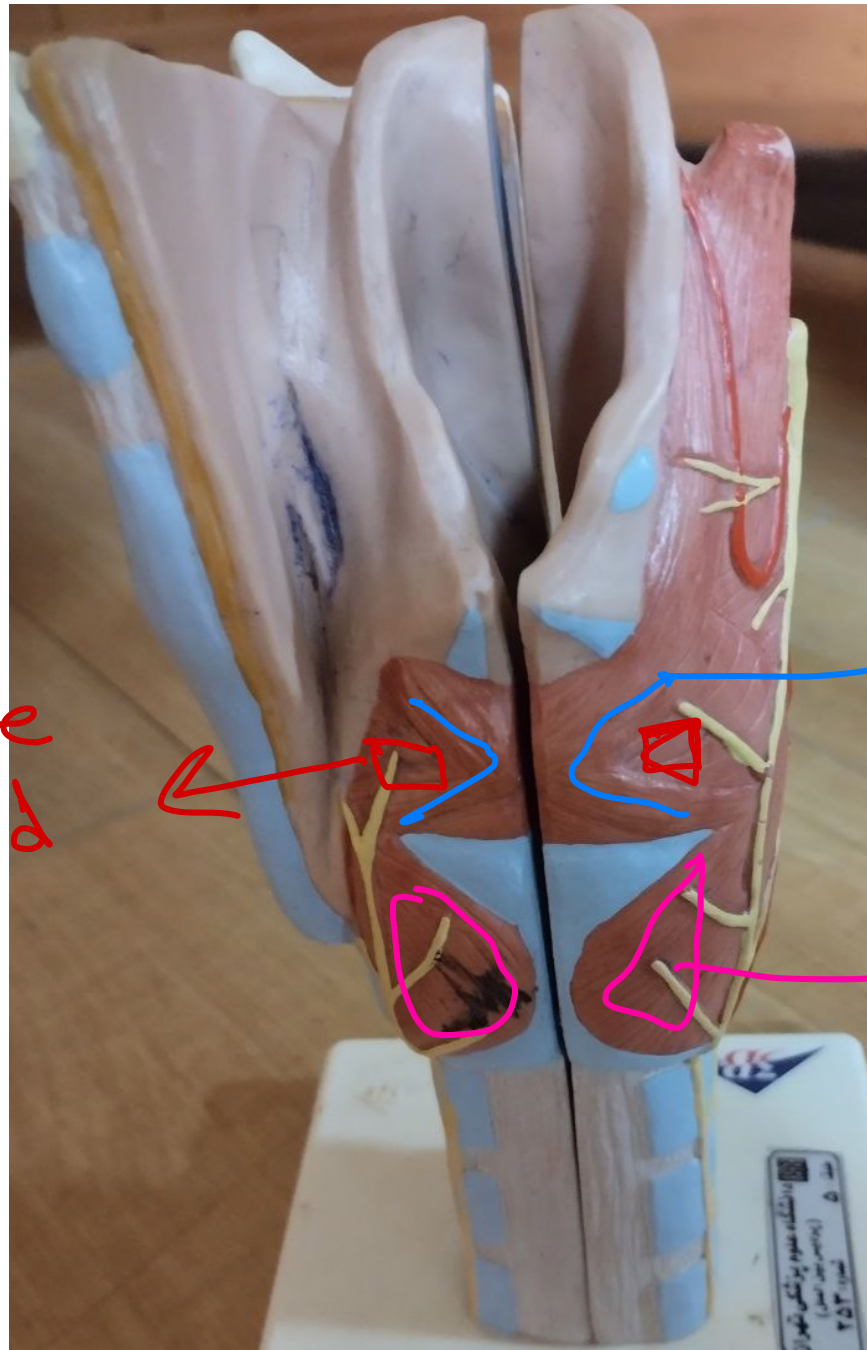

oblique
arythnoid

Posterior
cricoarythnoid

Typical thoracic vertebra (T5)



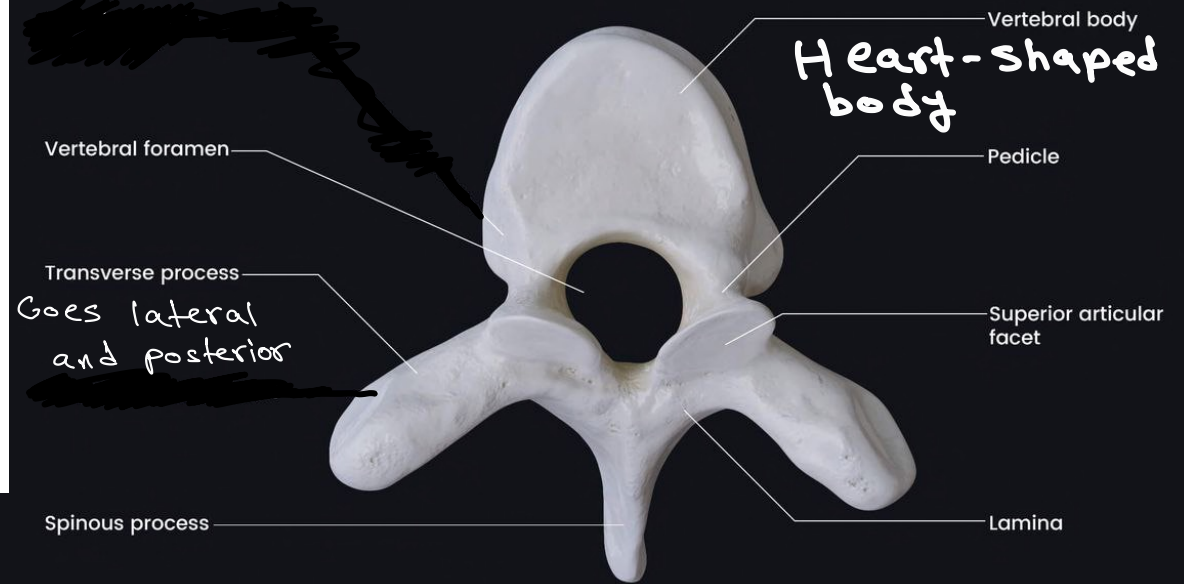

Copyrights © 2022 Anatomy Next, Inc. All rights reserved www.anatomy.app

Superior view

Typical thoracic vertebra (T5)



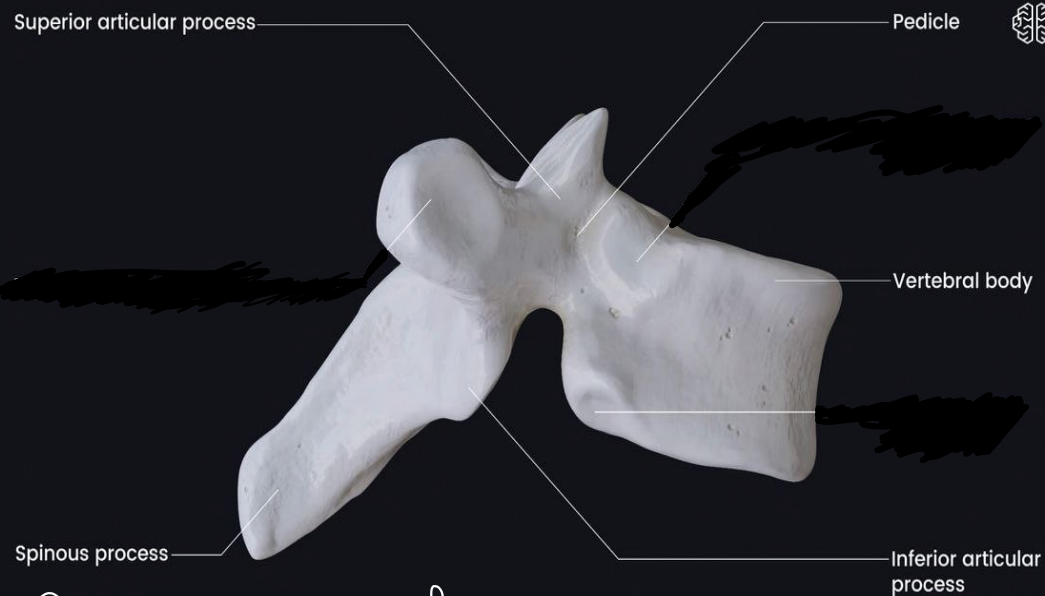

Lateral view

Anatomy.app

Copyrights © 2022 Anatomy Next, Inc. All rights reserved www.anatomy.app

Anatomy.app

2nd cervical vertebra (Axis)

Dens

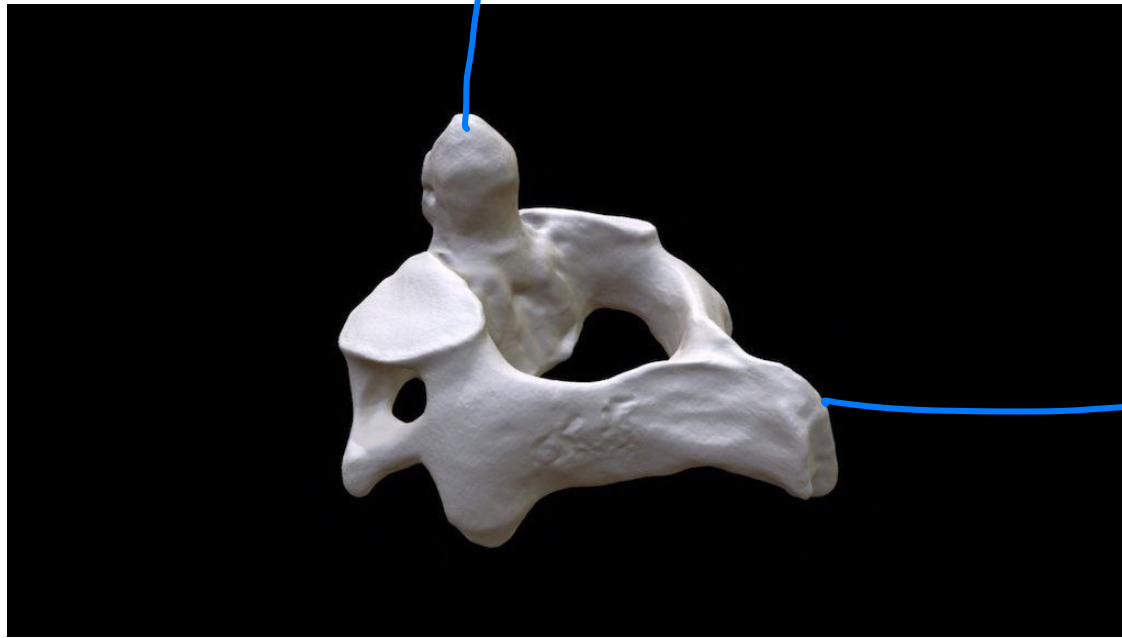

Double
Spinous
process

Superior View

Cervical vertebra

Inferior View



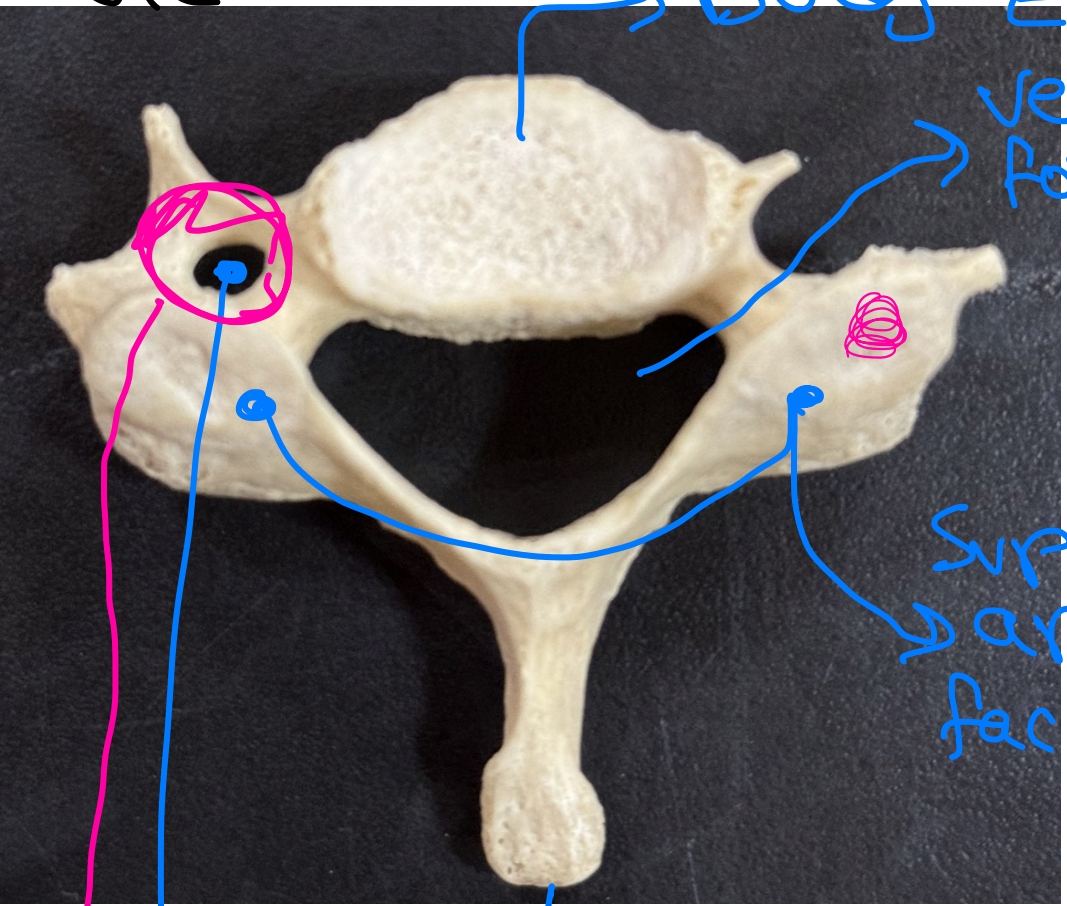

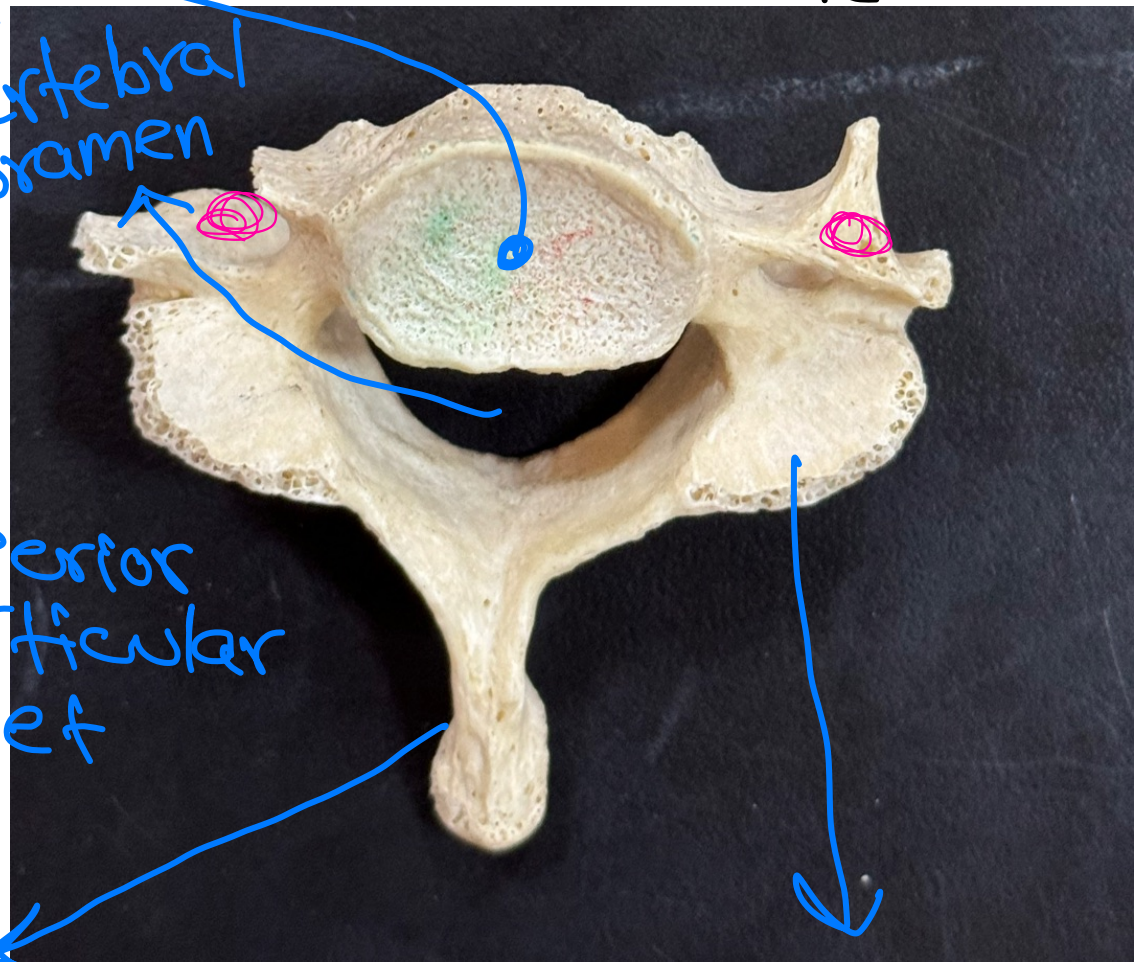

Body

Vertebral Foramen

Superior articular facet

Spinous process

Transverse foramen

Transverse process

Articular facet (Inferior)

Lumbar vertebra



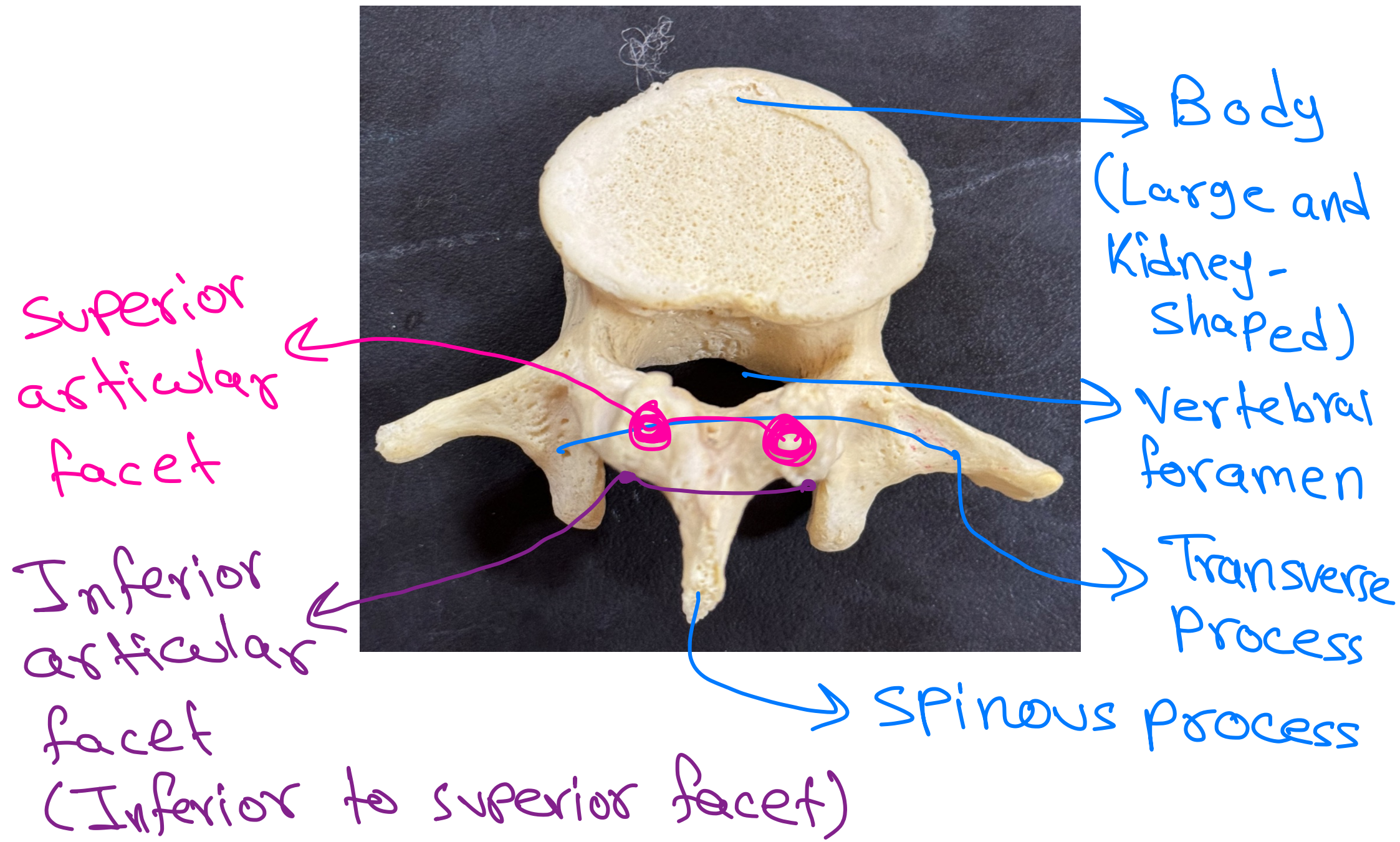

Sacrum - Anterior



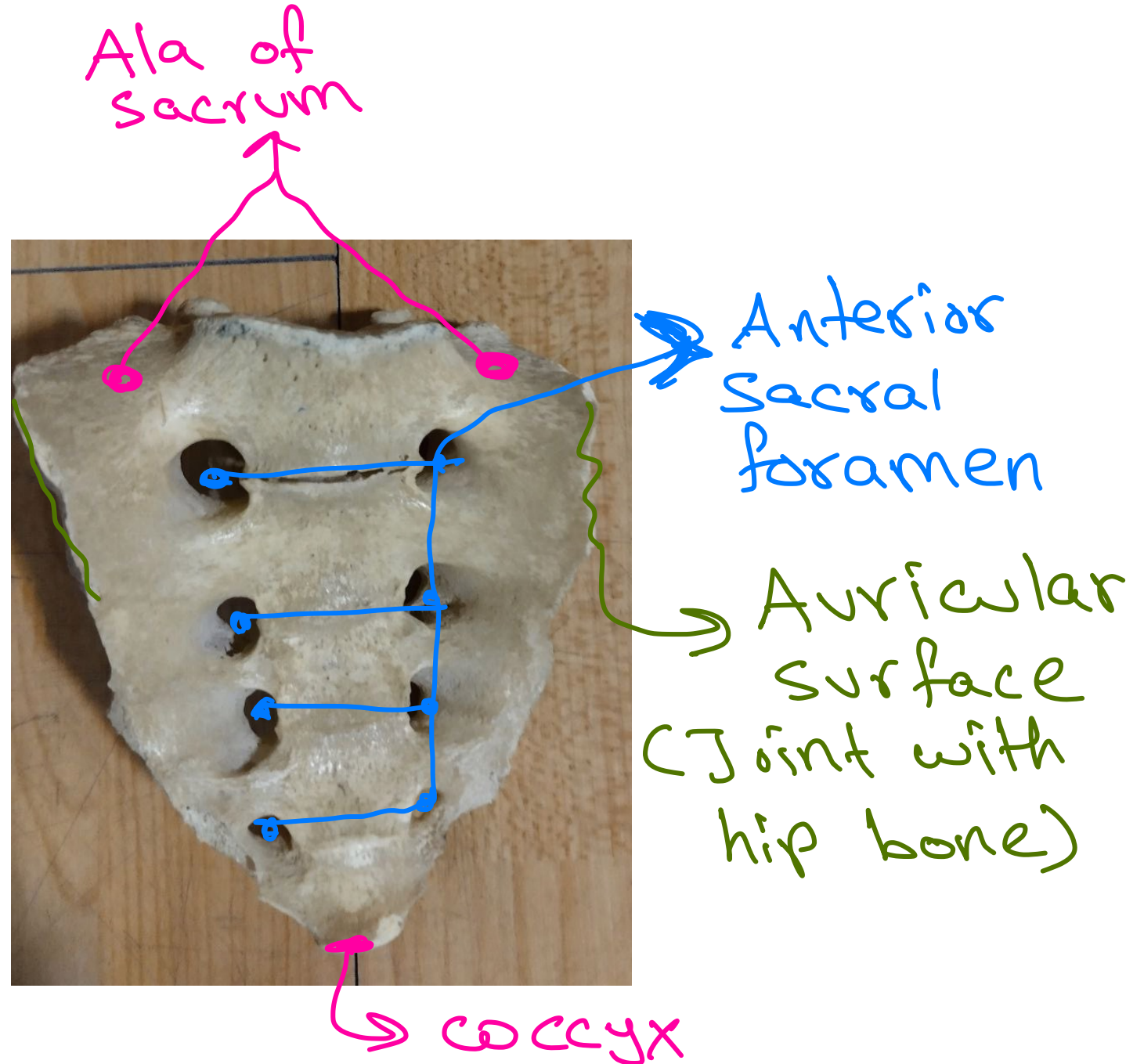

Sacrum: Posterior
View

superior articular
process of S1

Dorsal
Sacral
foramen



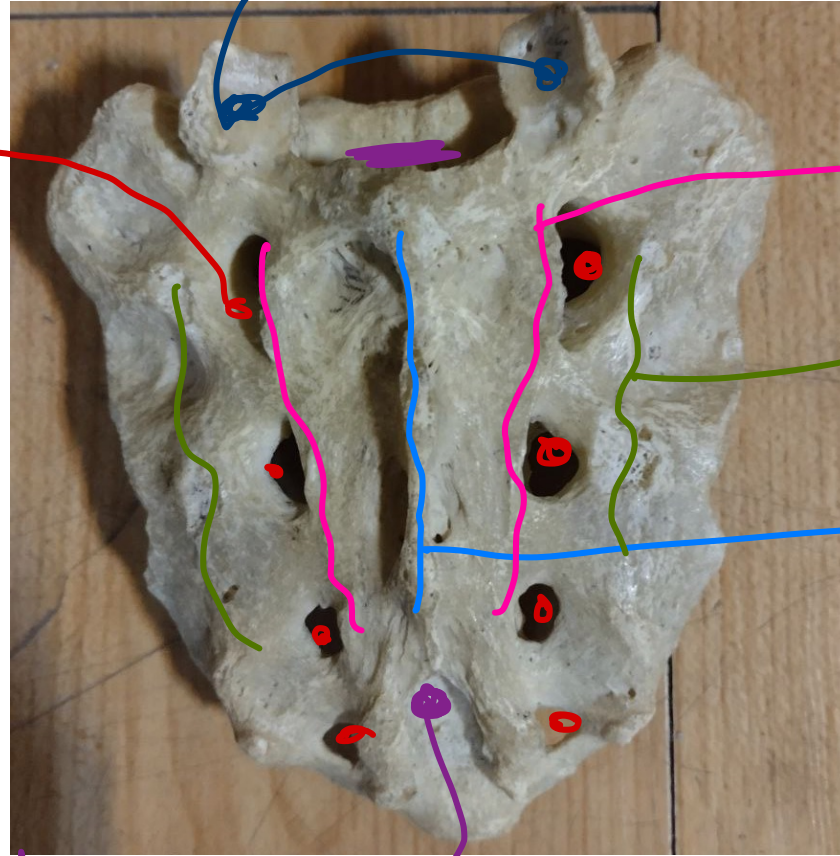

Medial Sacral
crest

Lateral Sacral
crest

Median
sacral crest

Sacral hiatus

Sacrum: Superior view

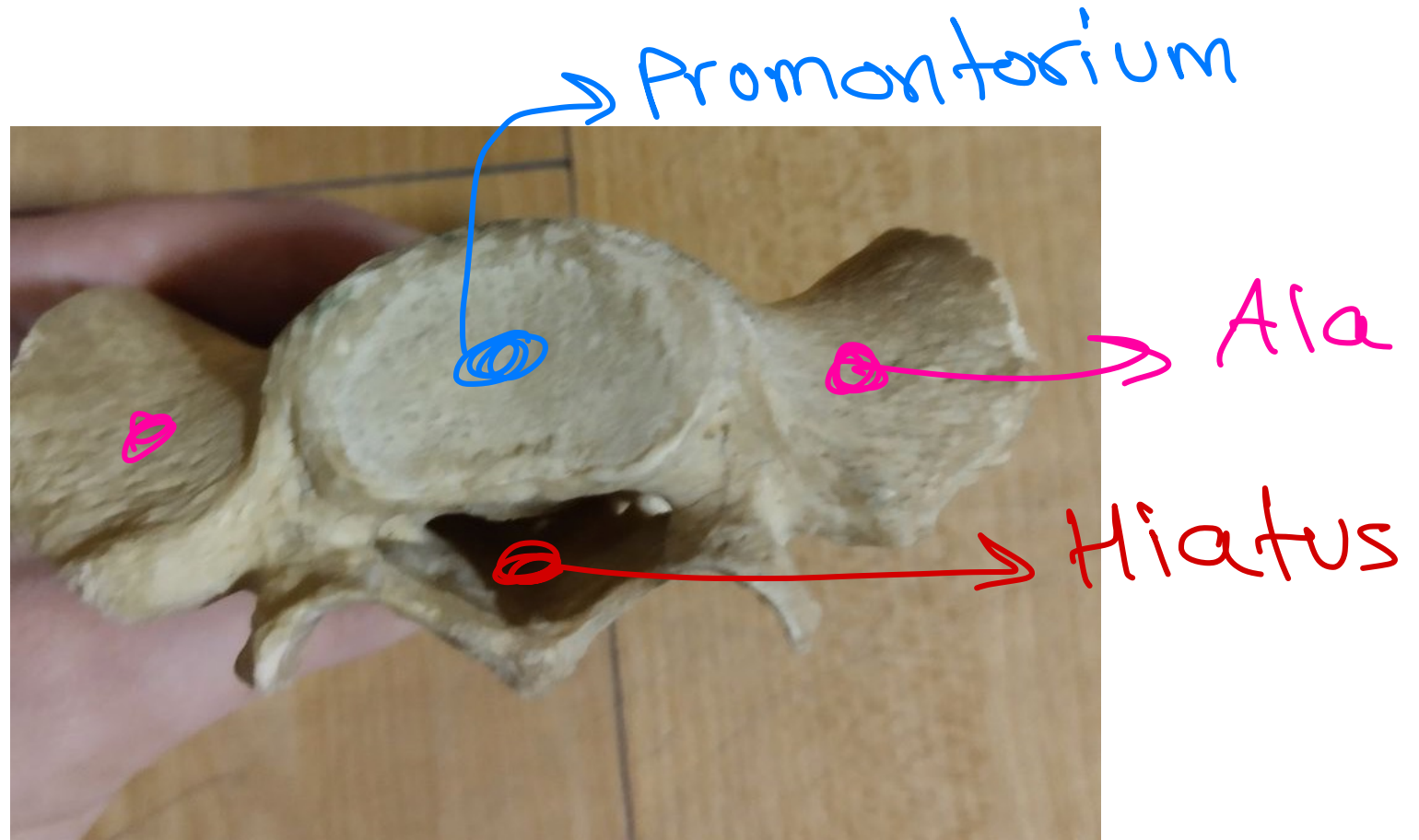

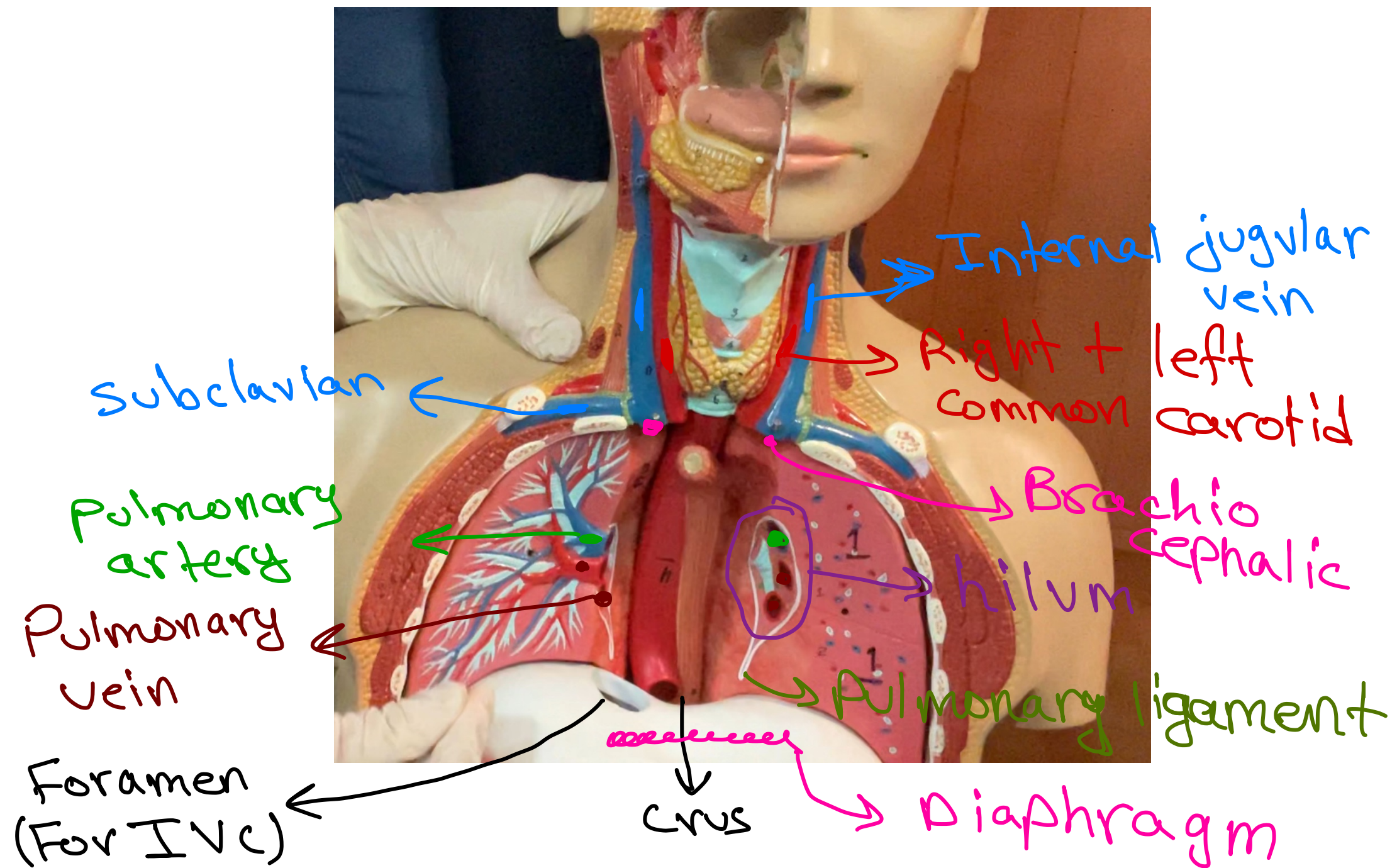

Right

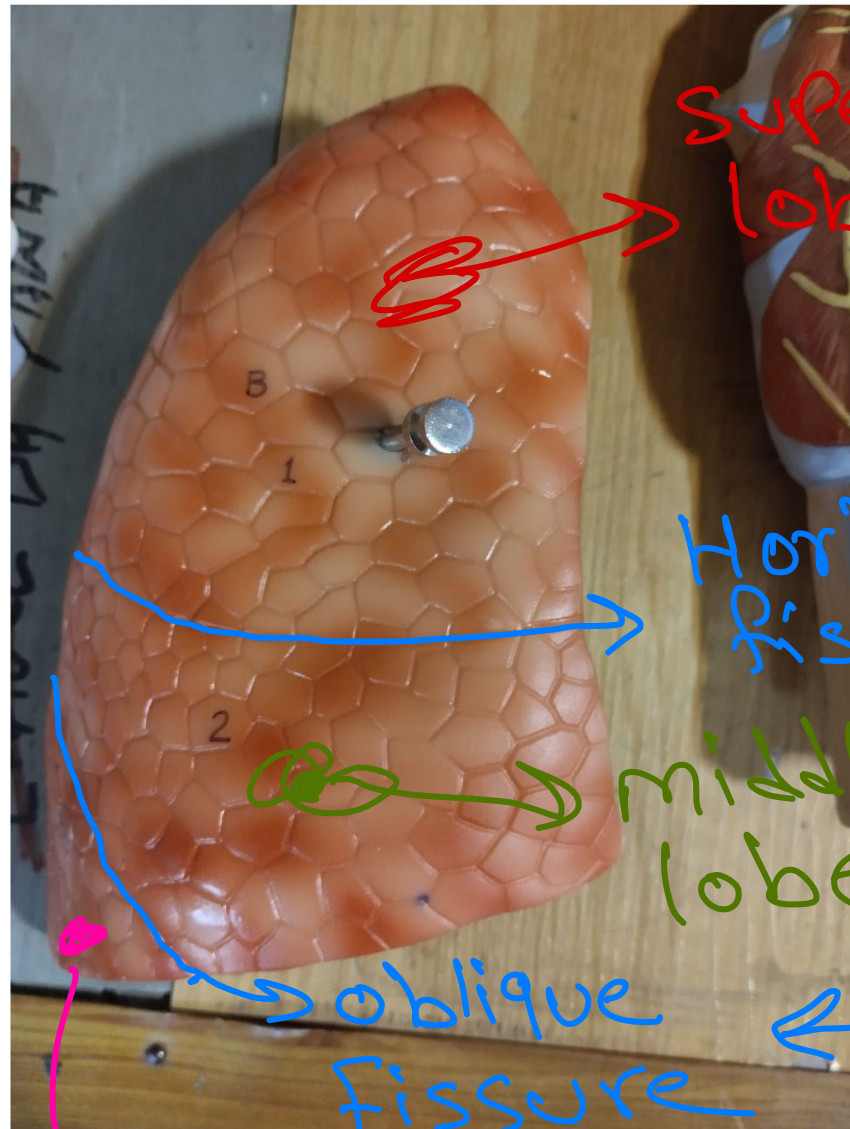

Left

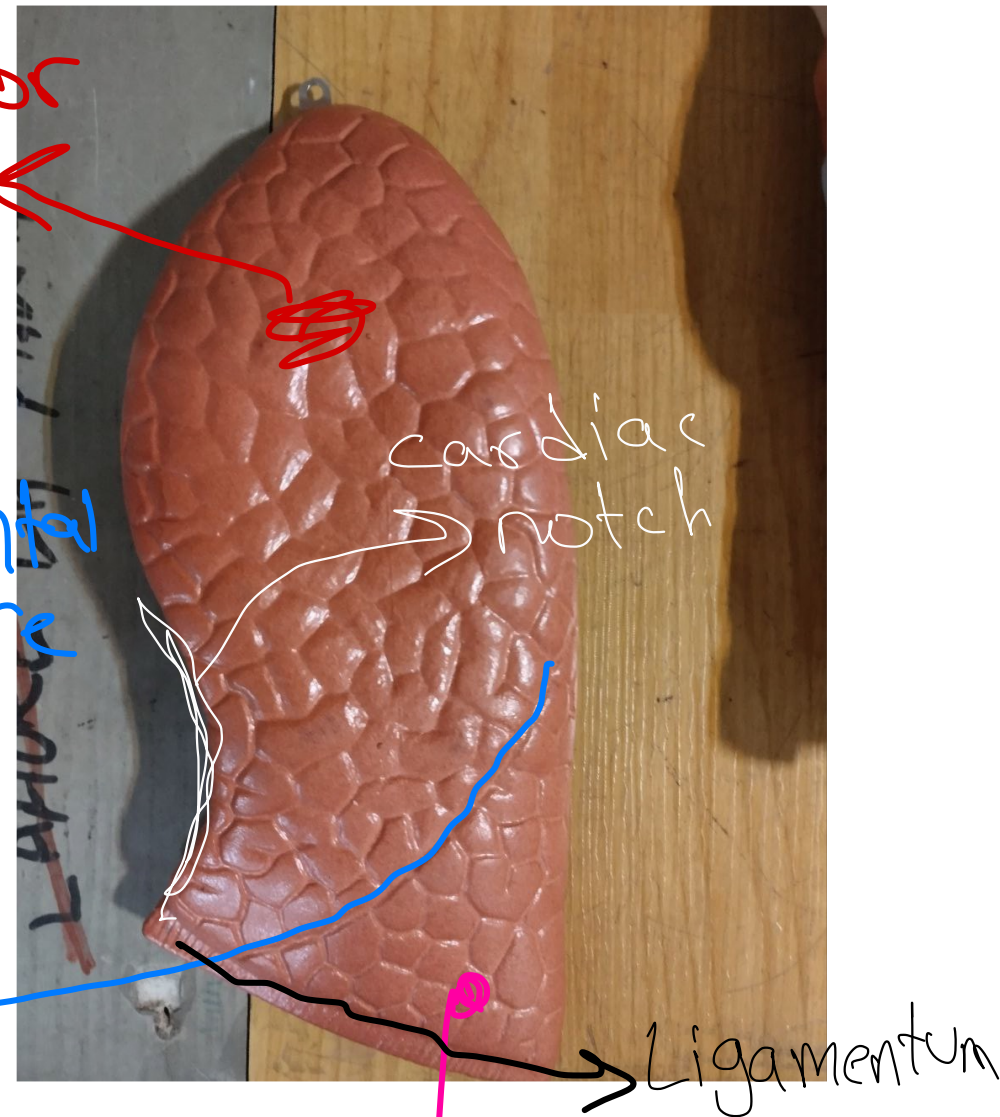

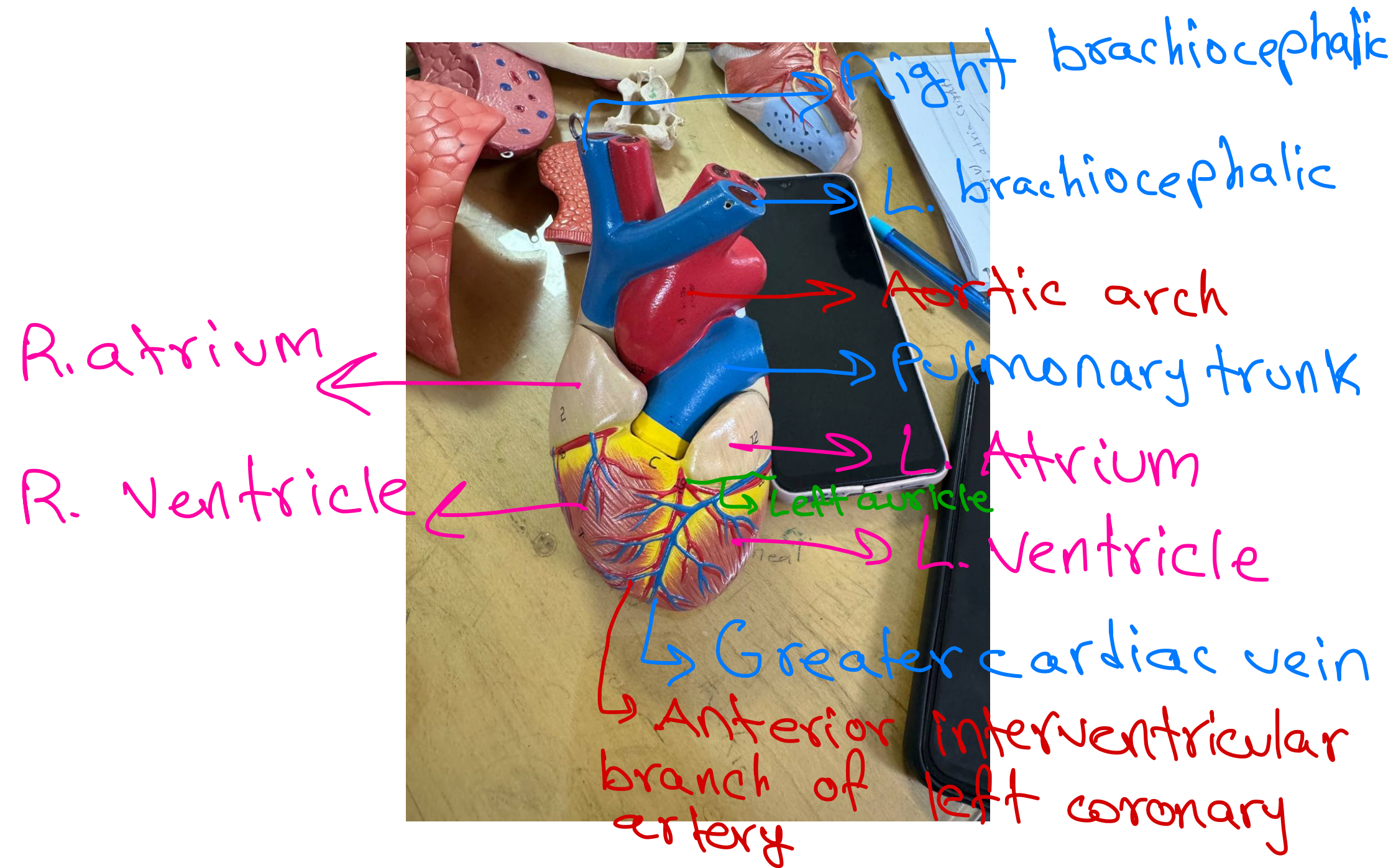

coronary
sinus



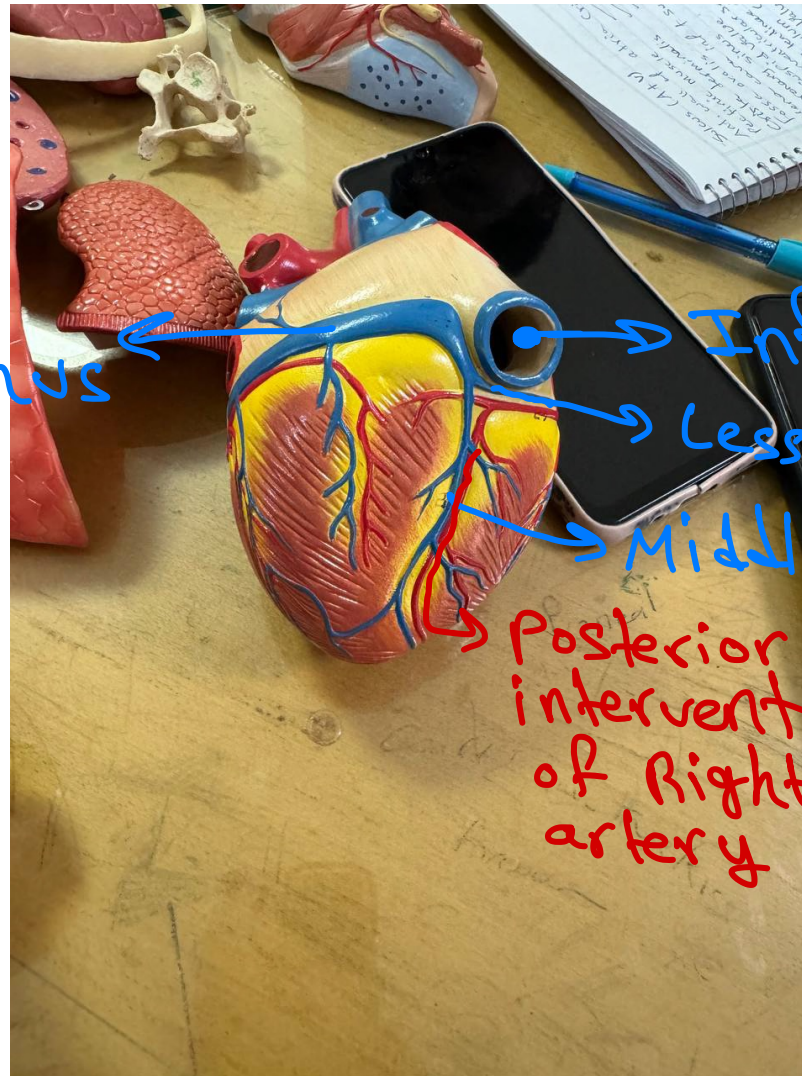

Inferior vena
cava
Lesser cardiac vein
Middle cardiac
vein
Posterior
interventricular branch
of Right coronary
artery



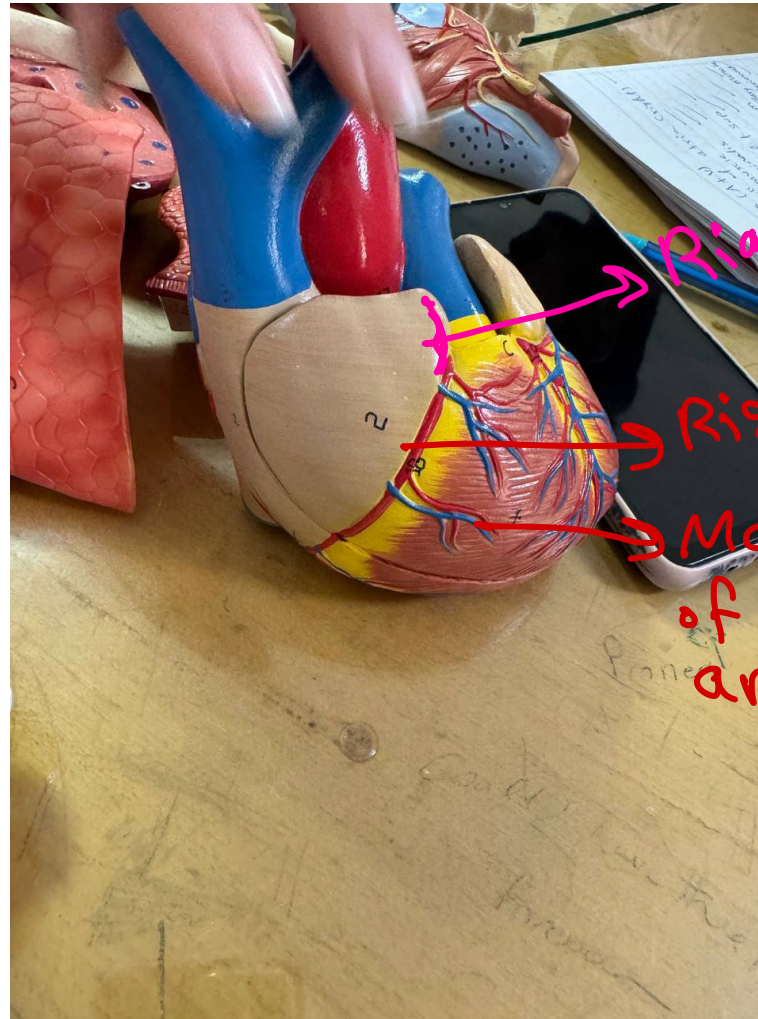

Right atricle

Right coronary artery

Marginal branch
of right coronary
artery



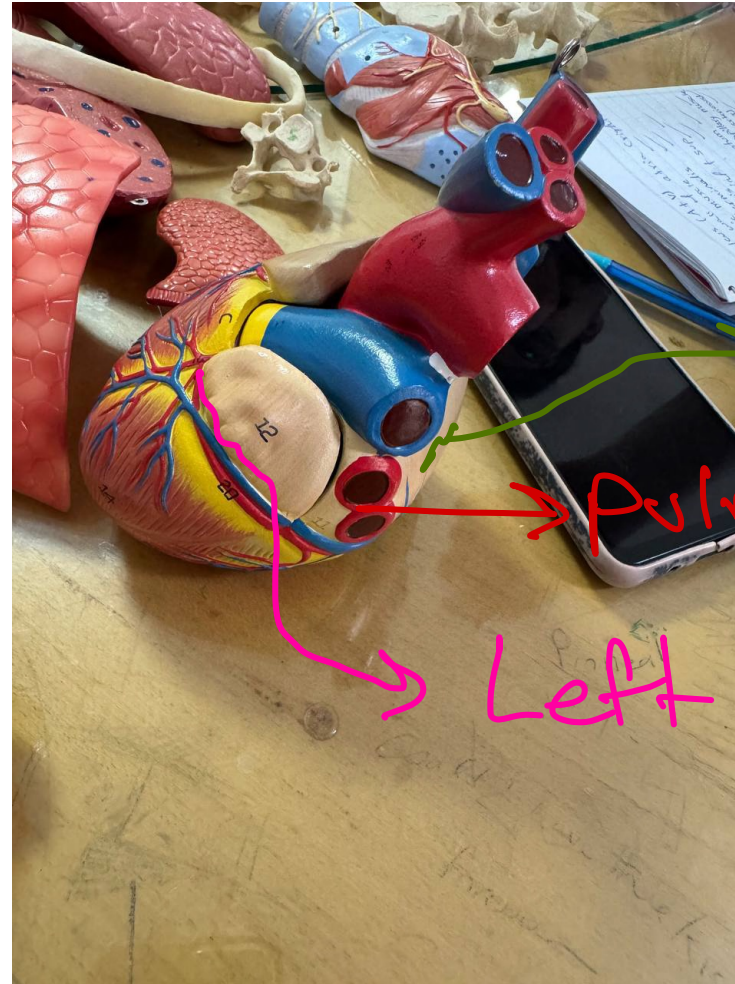

→ Left atrium

→ Pulmonary vein

→ Left auricle

Tricuspid
Valve

Chordae
Tendinae

pulmonary valve
(It is a semilunar valve)

Infundibulum/
conus arteriosus

Interventricular
septum

Pectinate
muscle



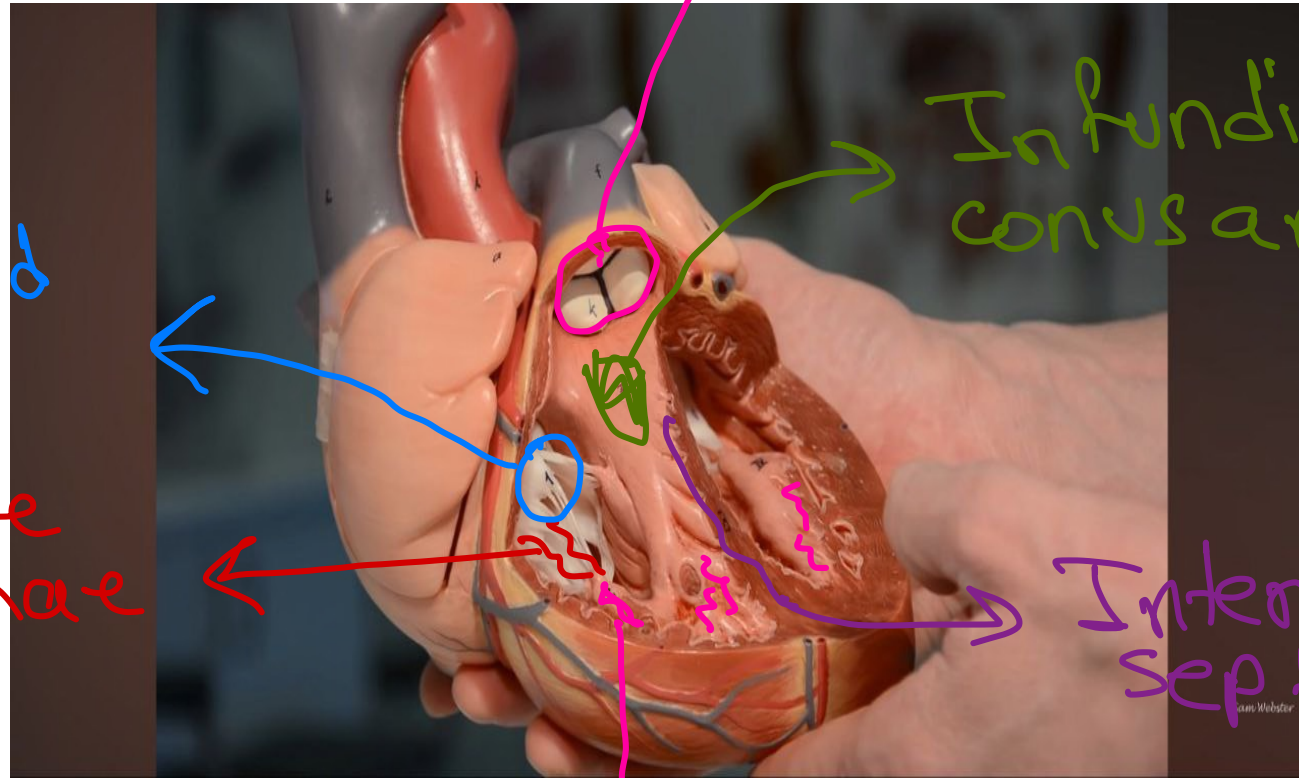

Pectinate
muscles

Fossa ovalis

coronary
sinus



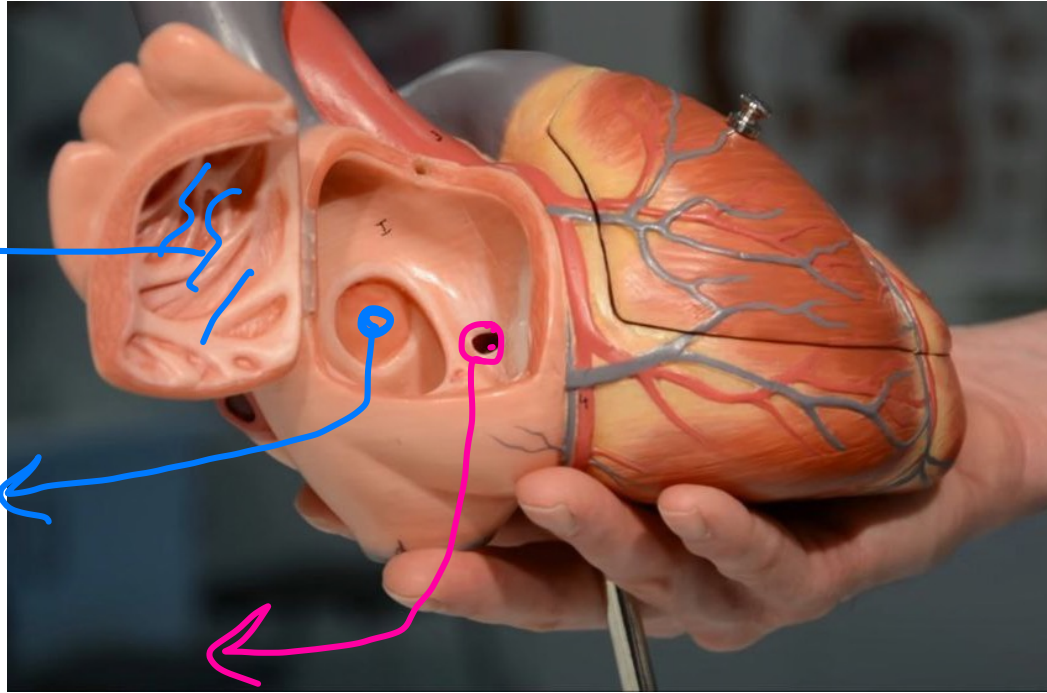

Angle
(where rib starts
to curve)

Typical
rib



Intercostal
groove

(Is directed inferiorly,
and is on inner surface)

Head
Posterior
end

Tubercle

1st rib

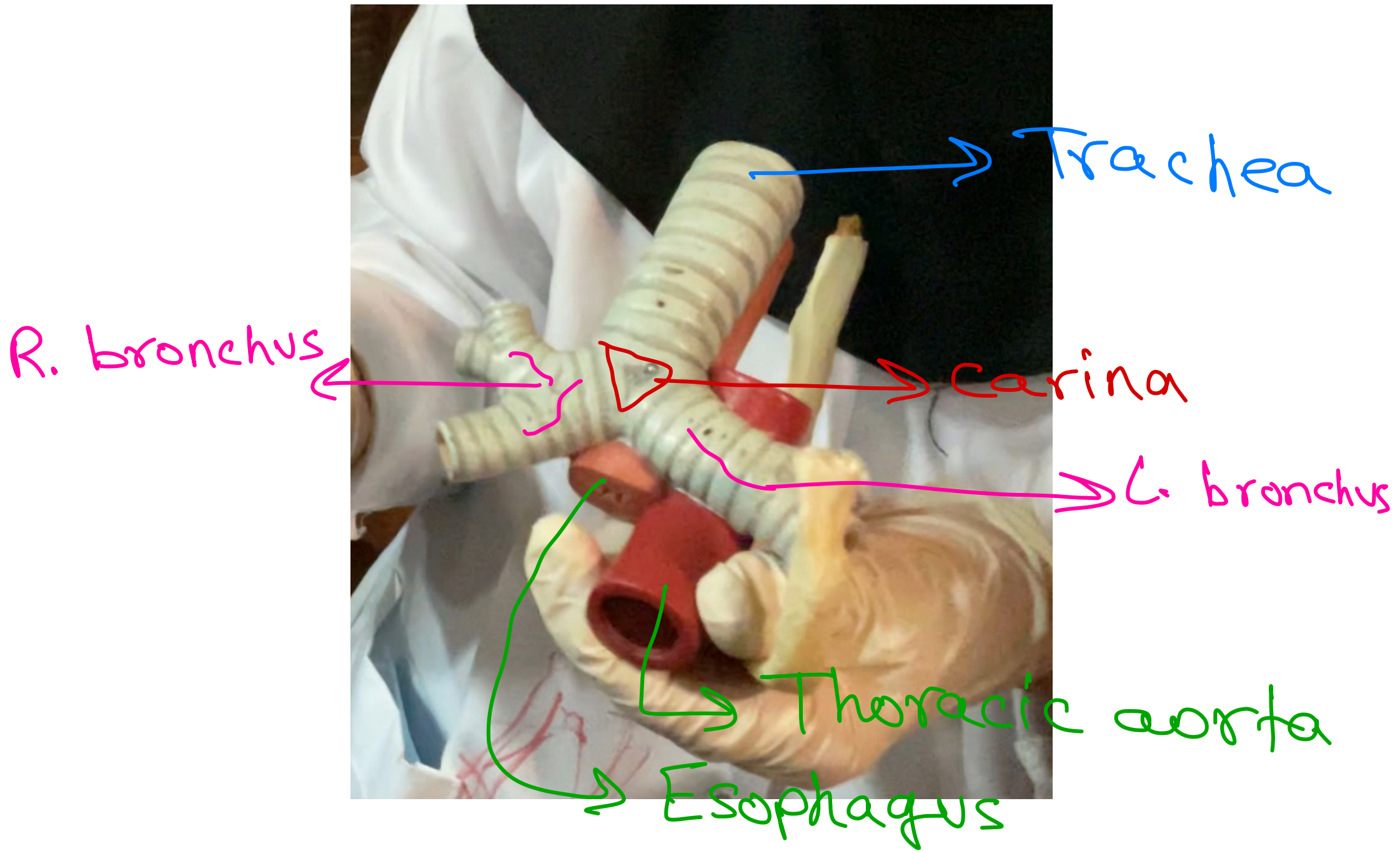

Note: Not explained in revision, but in practical session, these were explained

sphenoid sinus

sphenoid bone



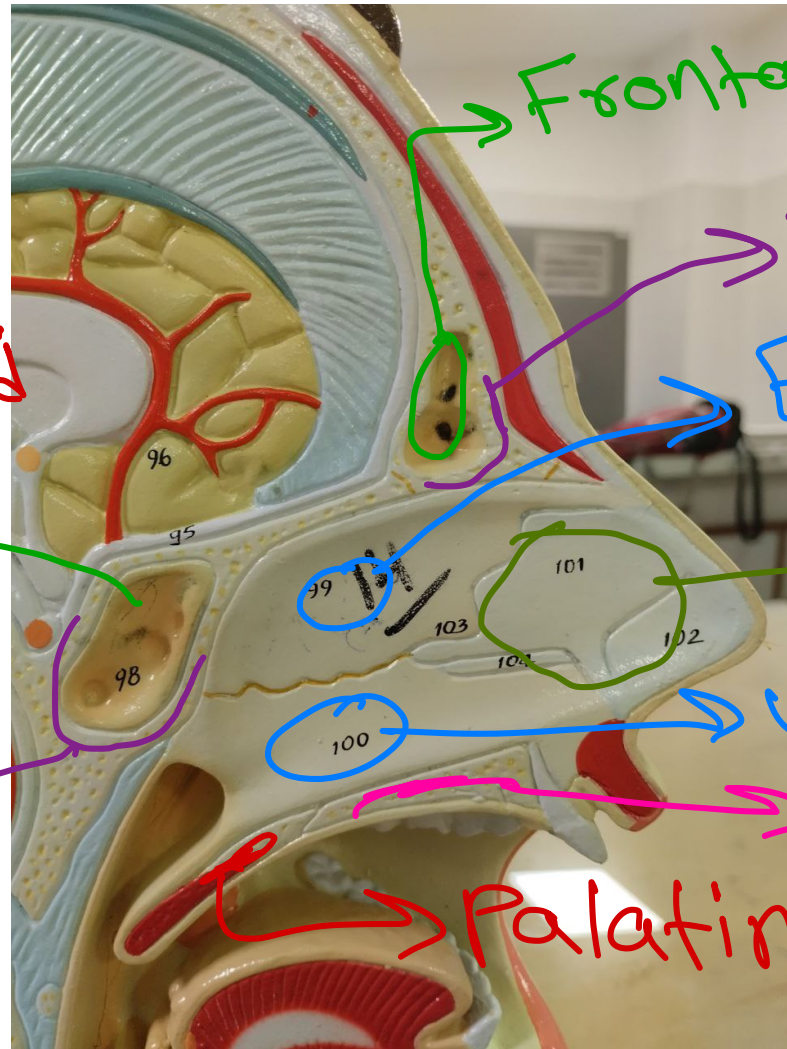

Frontal Sinus

Frontal bone

Ethmoid

Septal cartilage

Vomer

Maxilla

Palatine

Nasal cavity: Medial View

Frontal sinus

sphenoidal
recess

Superior }
Middle } chonchae
Inferior }

Superior }
Middle } meatus
Inferior }

Frontal bone

sphenoid bone

sphenoid sinus

Nasopharynx

oropharynx

Epiglottis



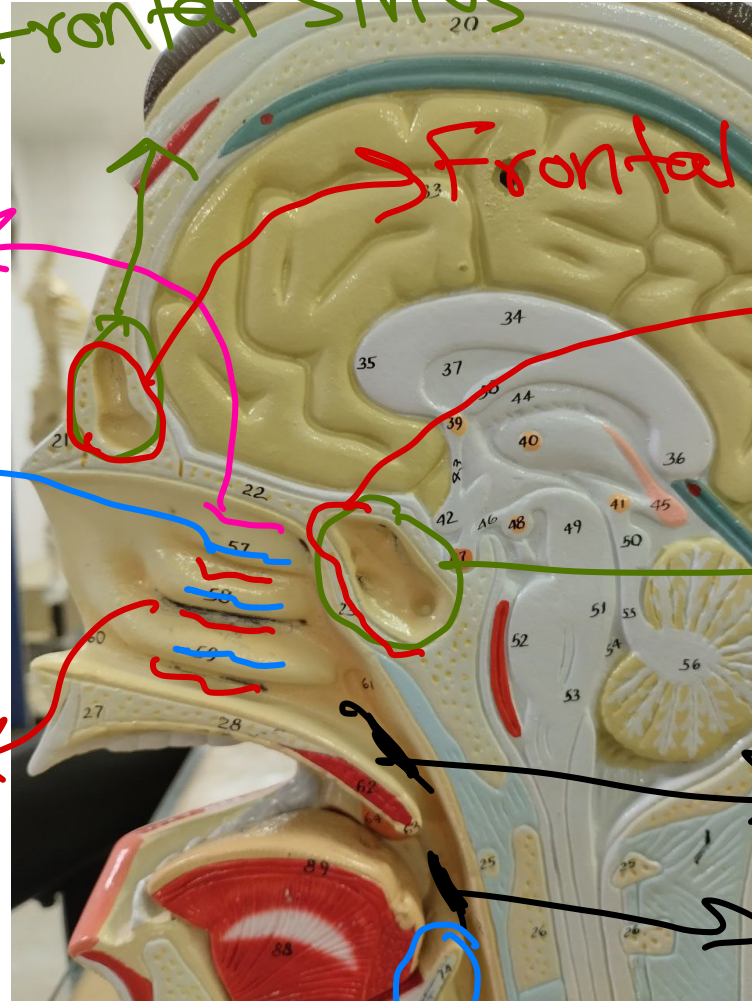

My nightmare

maxillary
sinus



Prepared by:
Dr. Kumaît Kabbani , Dr. Yahya Salim Talib,
kumaît
please pray for us ادعوا لنا



