## PHYSIOLOGY

A spirometry was performed for the patient 25-year-old man with a height of 175 Cm. Based on the following spirogram and Temperature Coefficient=1.1 Please answer to below questions:



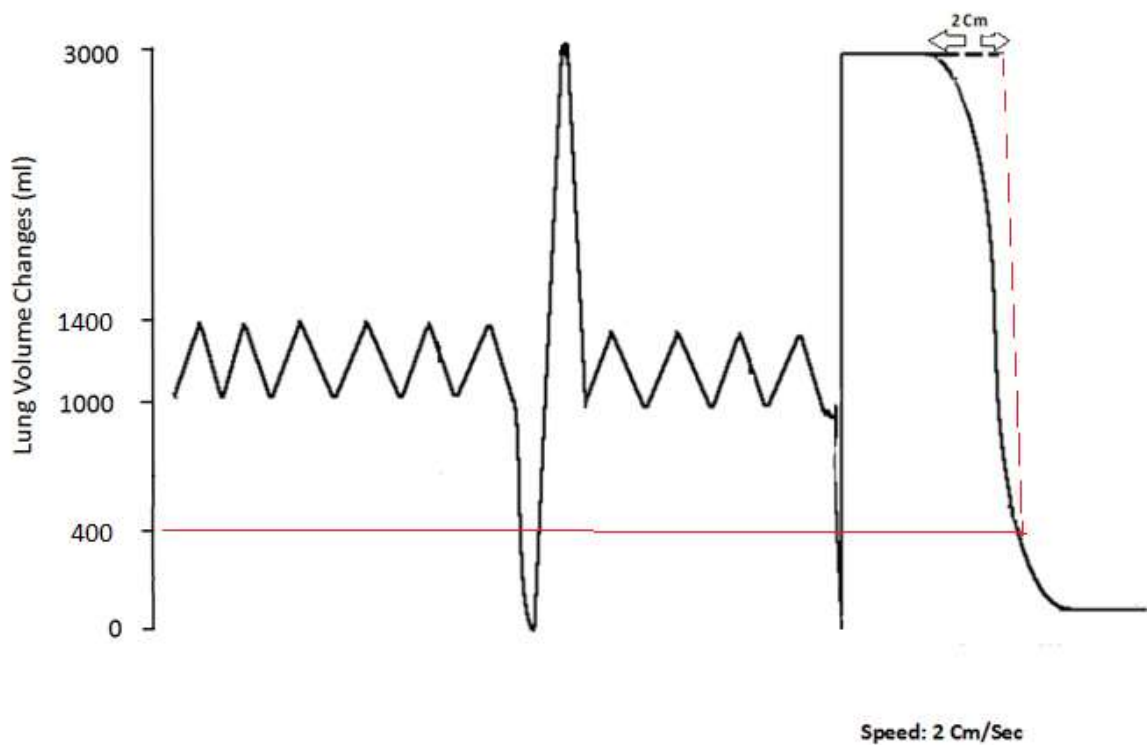

**1- Which one is the following patient's Tidal Volume?**

- A- 330 ml**
- B- 300 ml
- C- 270 ml
- D- 240 ml

**2- What is his Vital Capacity (VC)?**

- A- 3000 ml
- B- 3300 ml**
- C- 4000 ml
- D- 4400 ml

**3- Which internal factors play a role in determining a person's Predicted Vital Capacity (PVC)?**

- A- Gender-body temperature- weight
- B- Height-body temperature- weight
- C- Gender-height-age**
- D- Age- weight- height

**4- What is the normal value for ratio of FEV1/FVC?**

- A- Less than 60%
- B- More than 60%
- C- Less than 80%
- D- More than 80%**

## **HISTOLOGY**

**5- What is the name of cell shown by arrow?**

**A. Pneumococcus Type III**

B. Pneumococcus Type II

C. Pneumococcus Type I

D. Clara cells



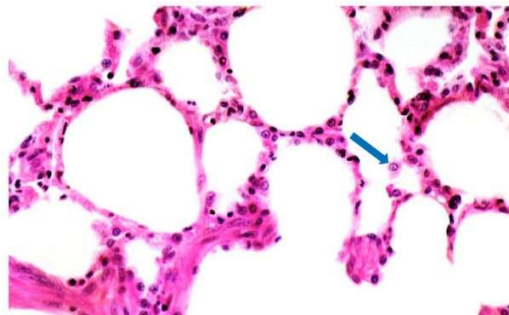

**6- What is the name of cells shown as (B) and (C), respectively?**

A. Kolchitsky - cuboidal

**B. Goblet- Ciliated columnar**

C. Brush border -DNES

D. Stem cells - Striated



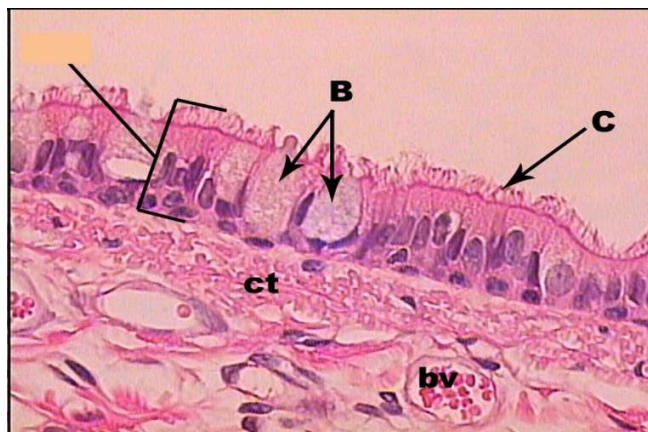

7- What is the name of structure shown by arrow?

- A. bronchi
- B. trachea
- C. Artery
- D. bronchiole



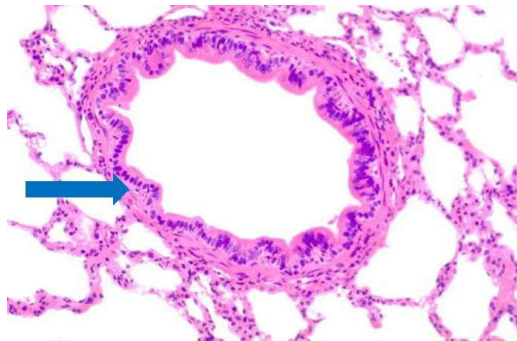

8- What is the name of the structure shown by arrow?

- A. bronchiole
- B. trachea
- C. Bronchus
- D. Alveolar duct



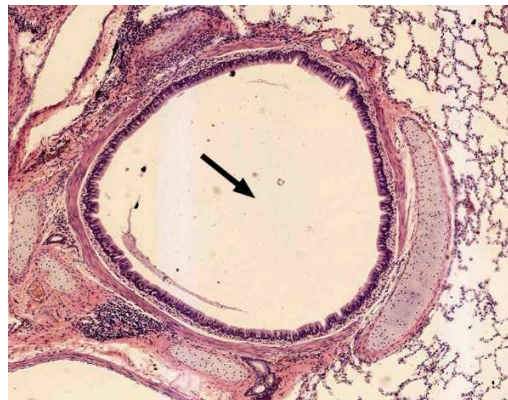

**ANATOMY**

**9- What is the name of item pointed by arrow?**

**A- Sphenoidal sinus**

B- Sphenoethmoidal sinus

C- Ethmoidal sinus

D- Maxillary sinus



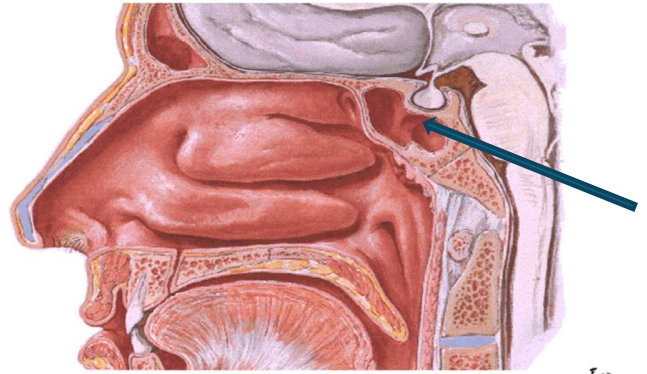

**10- Which structure is pointed by arrow?**

A- Septal cartilage

B- Lateral nasal cartilage

**C- Alar cartilage**

D- Nasal bone



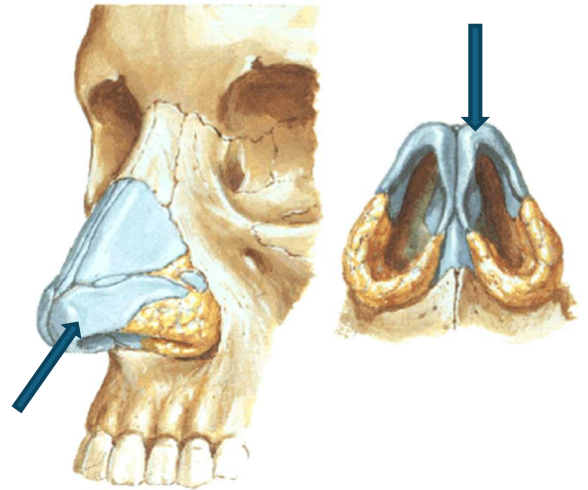

**11- What is the name of the item pointed by arrow?**

**A- Pharyngotympanic tube**

B- Pharyngeal tonsil

C- Palatine tonsil

D- Uvula



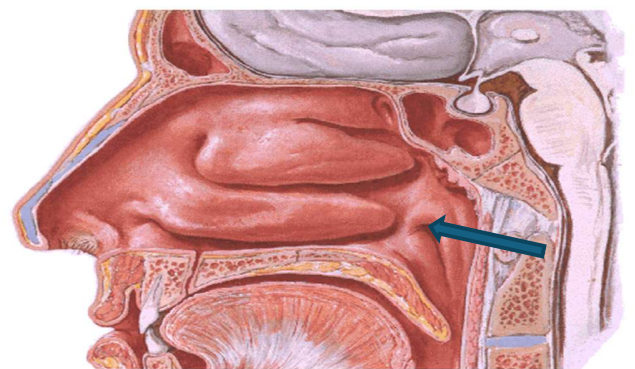

**12- What is the name of area pointed by arrow?**

- A- Frontal sinus
- B- Middle nasal concha
- C- Sphenoethmoidal recess

**D- Bulla ethmoidalis**



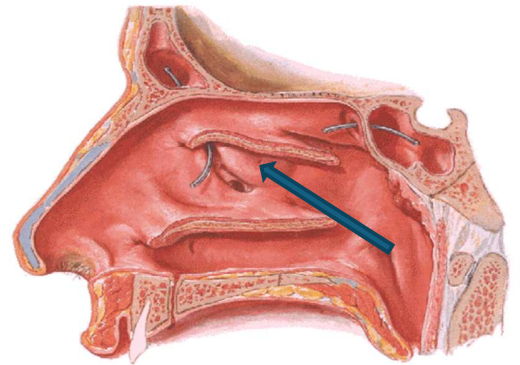

**13- Which structure is pointed by arrow?**

- A- Otic ganglion
- B- Pterygopalatine ganglion**
- C- Olfactory bulb
- D- Olfactory nerve



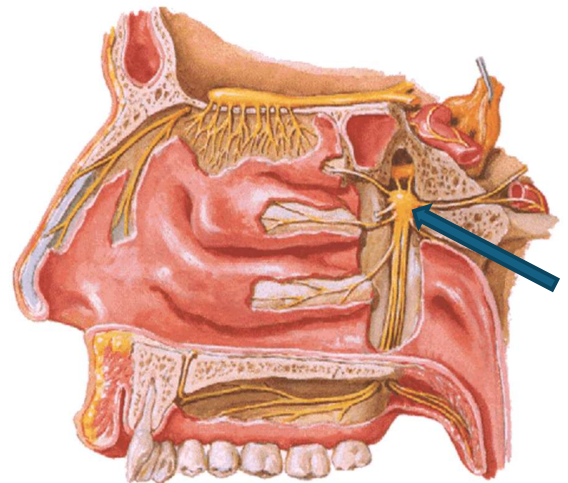

**14- What is the name of the area pointed by arrow?**

- A- Choana
- B- Piriform recess**
- C- Tonsillar fossa
- D- Laryngeal inlet



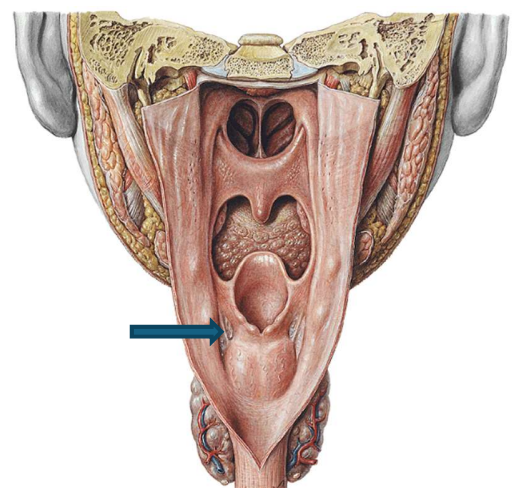

**15- Which structure is pointed by arrow?**

- A- Epiglottis
- B- Arytenoid cartilage
- C- Thyroid cartilage
- D- Cricoid cartilage**



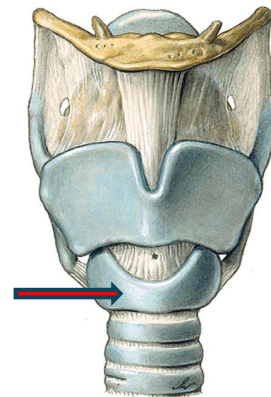

**16- What is the name of muscle pointed by arrow?**

- A- Posterior cricoarytenoid muscle**
- B- Lateral cricoarytenoid muscle
- C- Transverse arytenoid muscle
- D- Oblique arytenoid muscle



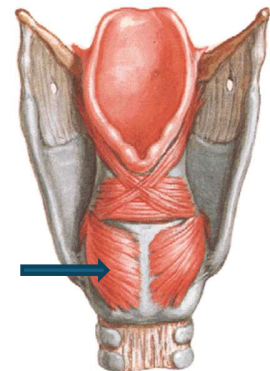

**17- Which structure is pointed by arrow?**

- A- Recurrent laryngeal nerve**
- B- Internal laryngeal nerve
- C- External laryngeal nerve
- D- Vagus nerve



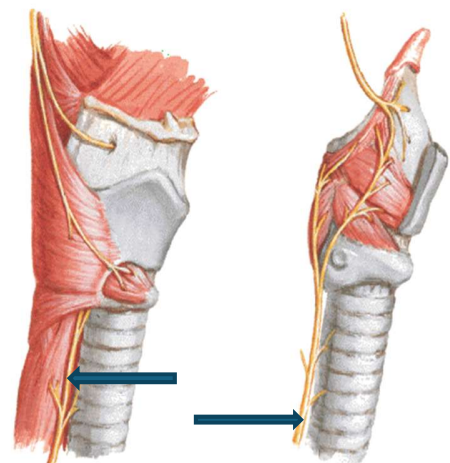

**18- Which structure is pointed by arrow?**

- A- Laryngeal inlet
- B- Rima glottides
- C- Infraglottis
- D- Vestibule of larynx**



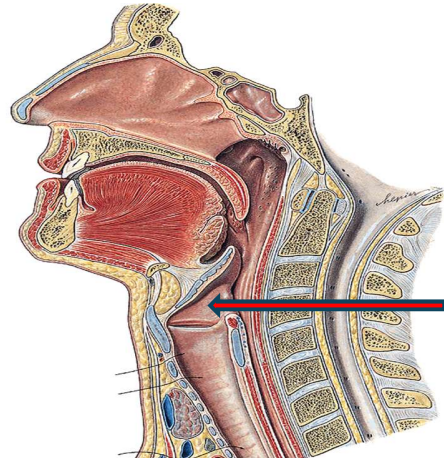

**19- Which structure is pointed by arrow?**

- A- Cricothyroid membrane
- B- Thyrohyoid membrane**
- C- Quadrangular membrane
- D- Conus elasticus



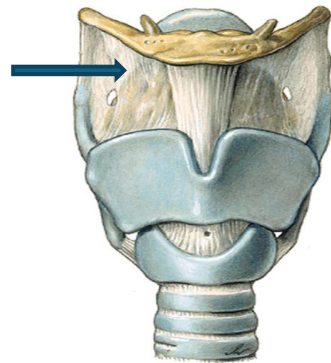

**20- Which structure is pointed by arrow?**

- A- Conus elasticus
- B- Thyrohyoid membrane
- C- Hyoepiglottic ligament**
- D- Lateral cricothyroid ligament

