

Media Information

9/27/2025 3:50 PM FROM: Fax MW Surgery PC TO: 2123796935 PAGE: 002 OF 005

Patient: [REDACTED]

**Breast Ultrasound Report**

Patient [REDACTED]

DOB: [REDACTED] 8/1 [REDACTED]

Exam Date: [REDACTED]

Exam Location: 139 CENTRE ST

Provider: [REDACTED]

Chief Complaint: Left breast UOQ calcifications BIRADS 5

History (HPI): 55 years old female presents for evaluation of left breast calcifications. No [REDACTED] nipple discharge. No [REDACTED] ultrasound [REDACTED] at CP showed BIRADS 2 mass at (L, 9, 4) - 1.1 x 0.6 cm. Mammogram on [REDACTED] at CP showed new group of microcalcifications in the posterior UOQ left breast spanning approximately 2.5 cm. A 1 cm nodule in the LIQ of the left breast that is stable. Additional views recommended. Heterogeneously dense. BIRADS 0. Left mammogram on [REDACTED] at CP showed highly suspicious band of calcifications in the UOQ left breast with several additional slightly separated suspicious calcifications more inferomedially. BIRADS 5. Tyrer-Cuzick model breast cancer risk evaluation - 10 year risk: 3.9% (Average risk: 3.2%) Tyrer-Cuzick model breast cancer risk evaluation - life time risk: 11.3% (Average risk: 10.3%) Patient [REDACTED] Patient [REDACTED] thyroid instead of levothyroxine because she believes it is better for hypothyroidism.

Readability: Good / Fair / PoorParenchymal Pattern: Homogenous / Loose / InvolutedFocal Lesions: Yes / No**Findings:**

BREASTS: Bilateral fibrocystic changes palpable. Bilateral breasts symmetrical. No [REDACTED] retraction. No erythema or edema. Bilateral breast ultrasound in the office showed hypoechoic mass at (L, 9, 2) - 0.83 x 0.77 cm. No [REDACTED] office showed benign appearing lymph nodes.

Patient: [REDACTED]

Impression:

1. Left breast UOQ BIRADS 5 calcifications.
2. Left breast mass at (L, 9, 2), unchanged since 2023, BIRADS 2.
3. Abnormal mammogram.
4. Dense breasts.
5. Fibrocystic changes.

Plan:

1. For left breast stereotactic biopsy.

Signature:

Mingke Wang, MD, FACS

9/27/2025 3:50 PM FROM: Fax MW Surgery PC TO: PAGE: 004 OF 005

Patient:

MW Surgery, PC
Patient: MARINO, MARLENE



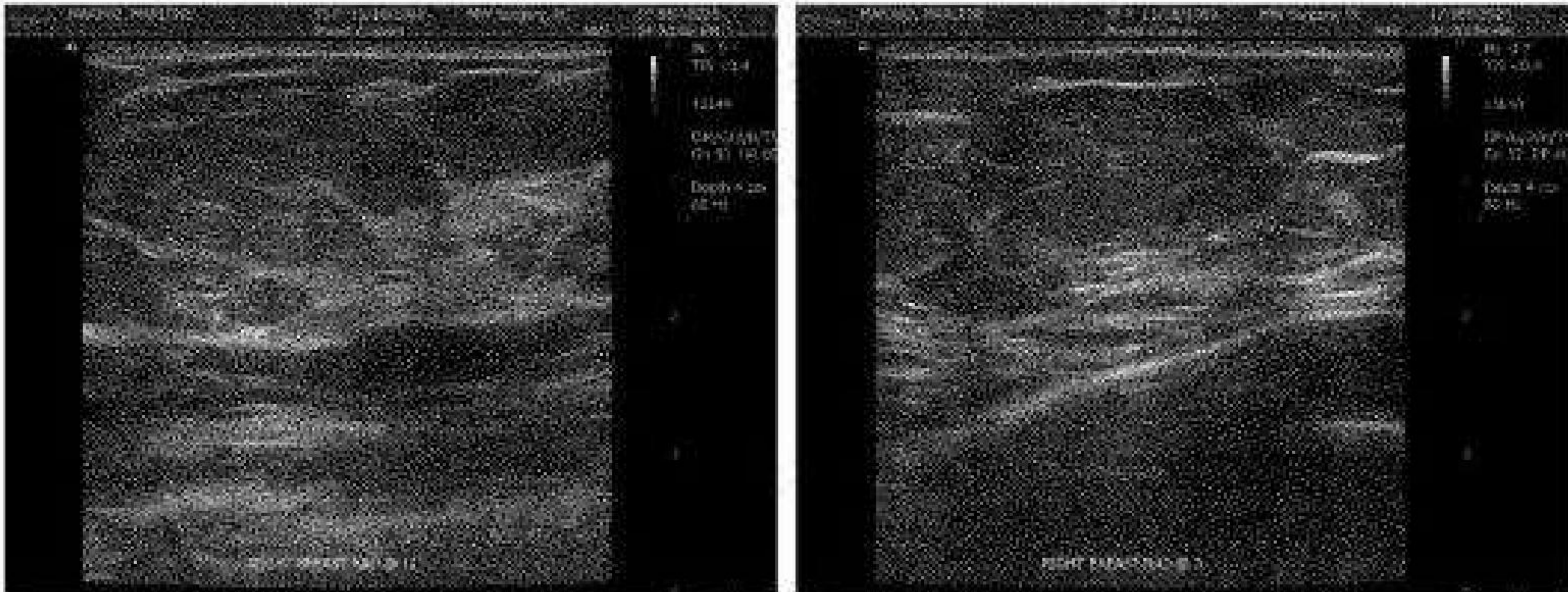

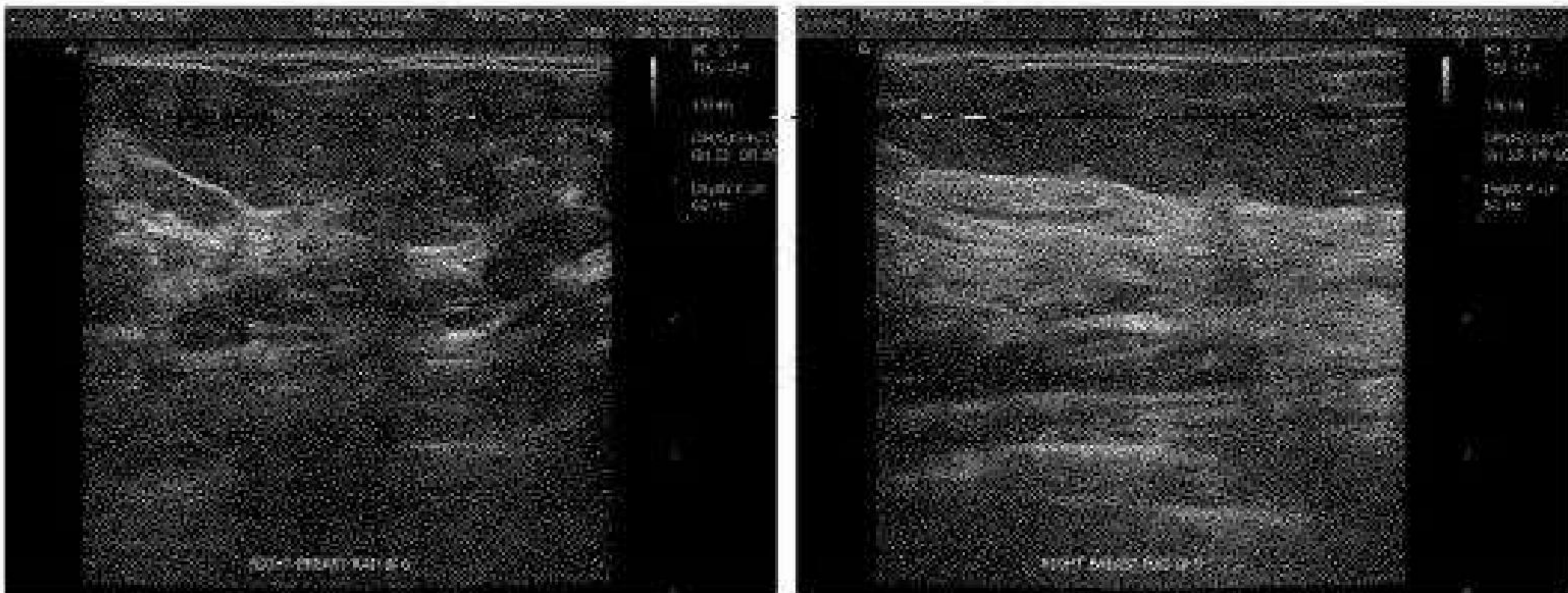

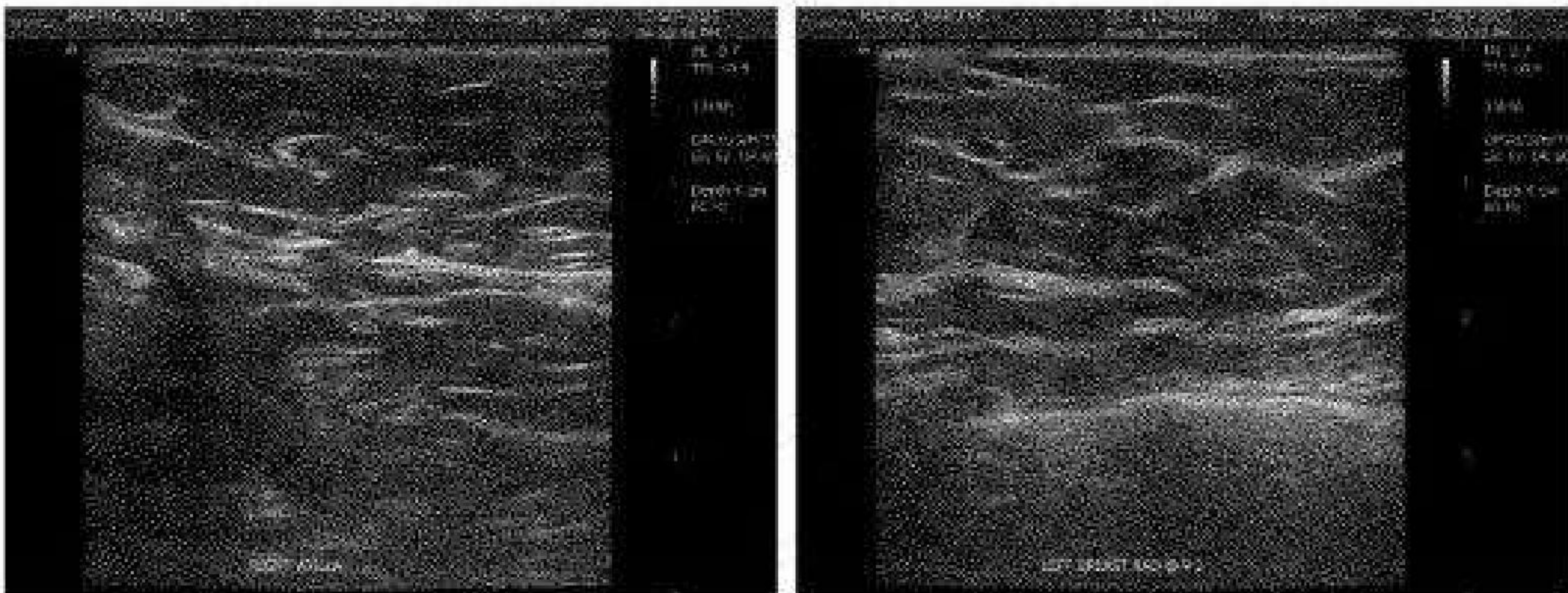

9/27/2025 3:50 PM FROM: Fax MW Surgery PC TO: 2123796935 PAGE: 005 OF 005

Patient: [REDACTED]

MW Surgery, PC
Patient: MARINO, MARLENE



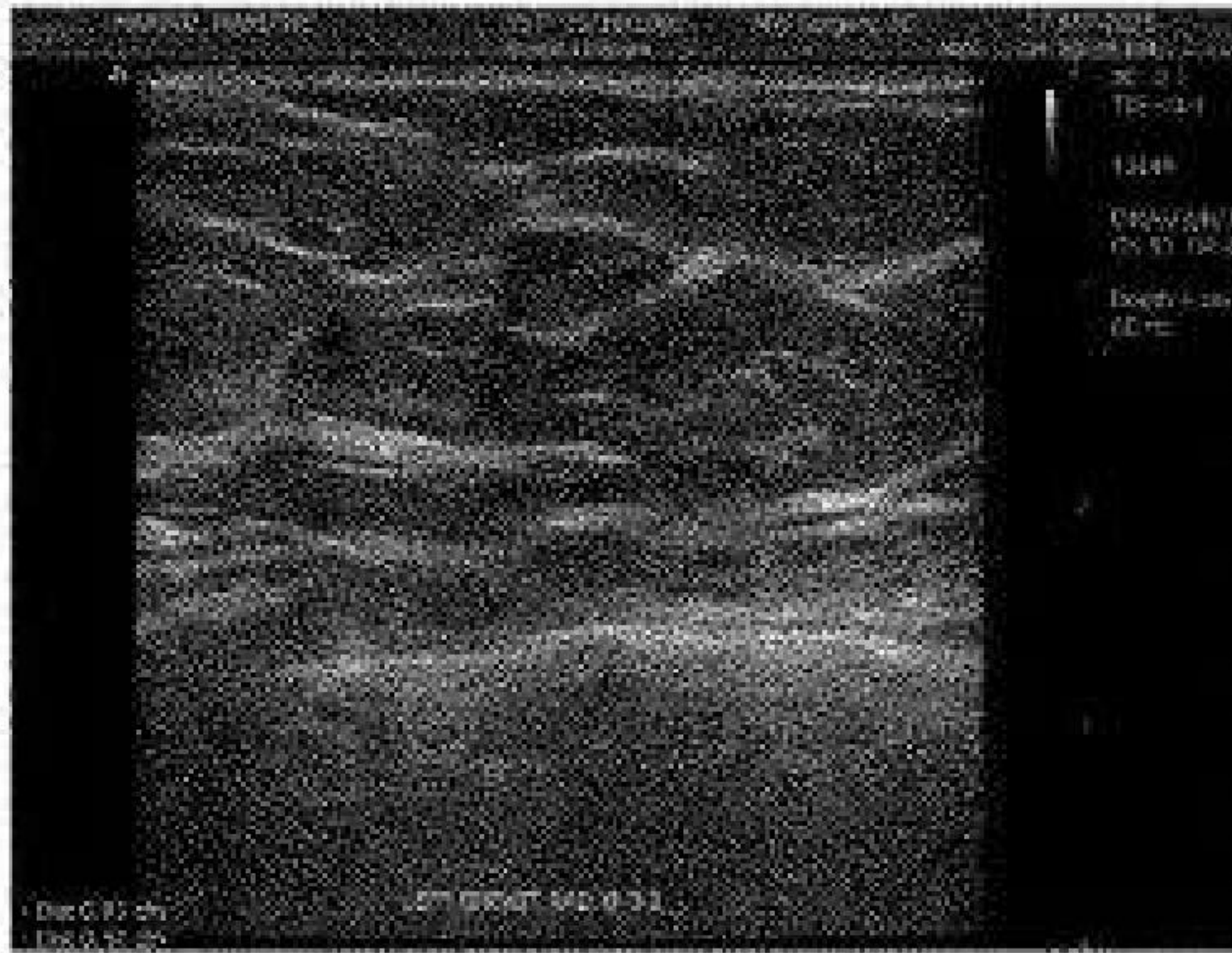

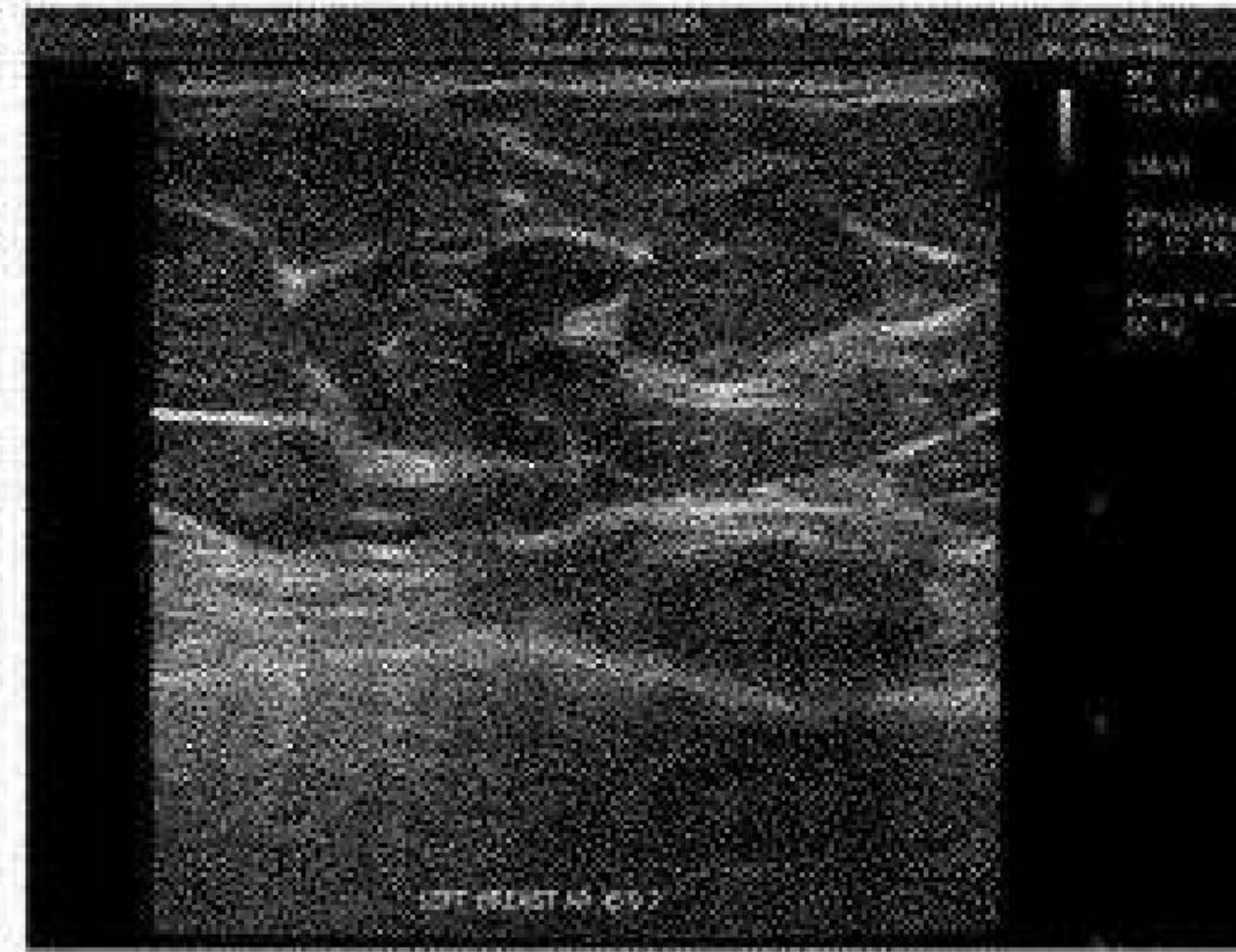

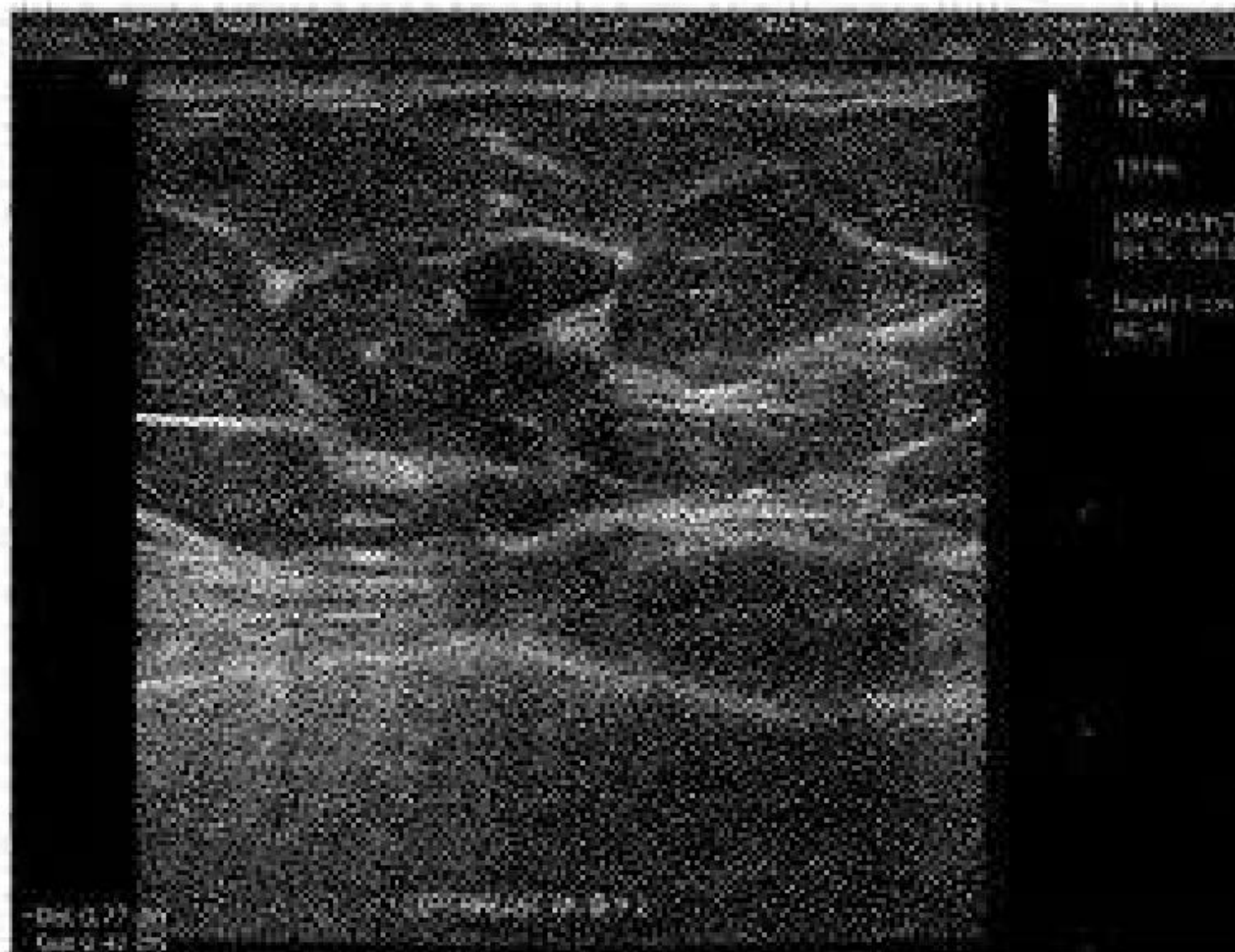

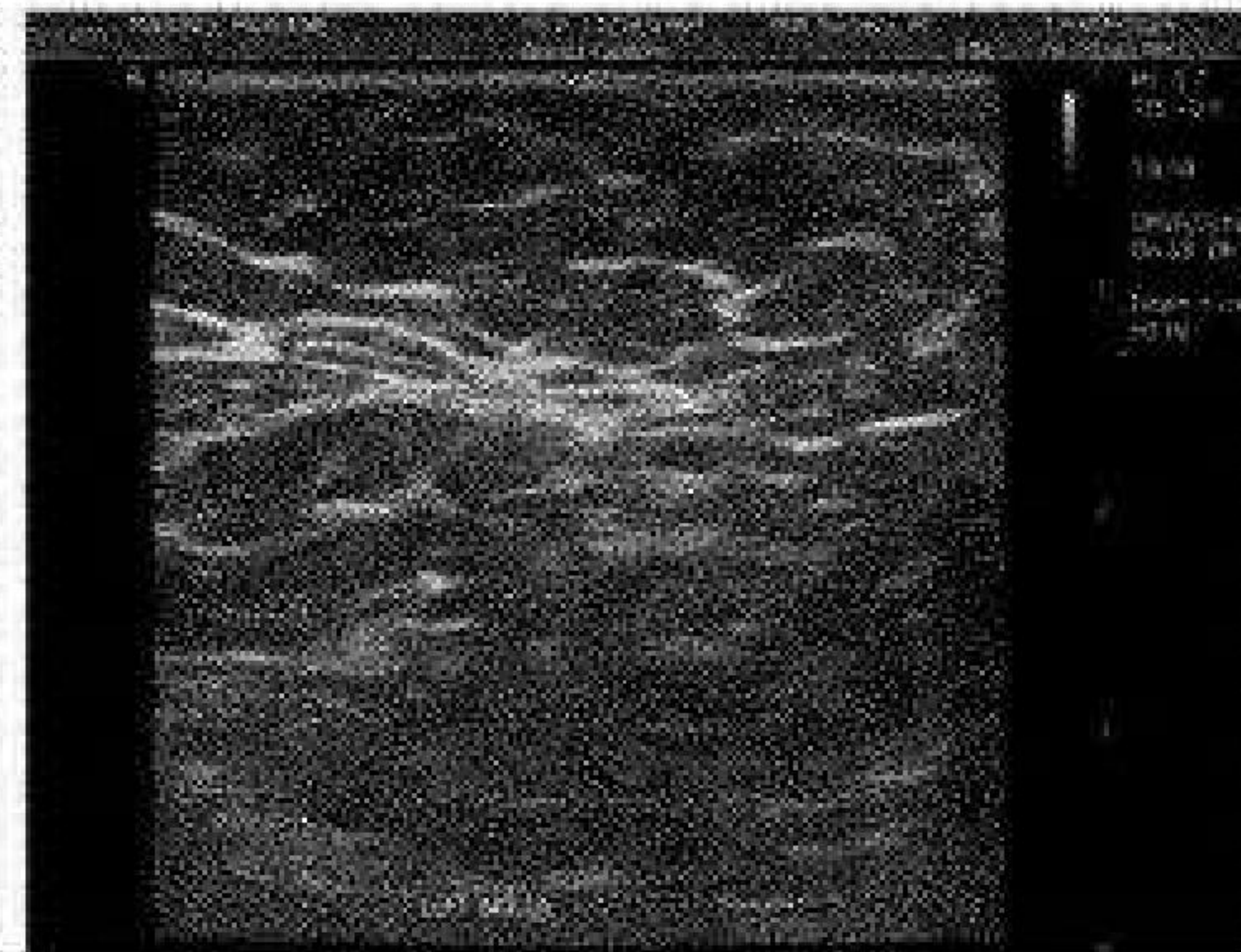

F A X S H E E T

Date: 03:23:04 AM
To: Cho-Kravitz, Helang
Subject: Patient
Fax Number:
To Company: Cho-Kravitz, Helang
From Name:
From Company: MW Surgery PC
From Facility: MW Surgery PC
Support Contact:
Number

The documents accompanying this telecopy transmission contain confidential information belonging to the sender that may be legally privileged. The information is intended only for the use of the individual(s) or entity named above. If you are not the intended recipient, you are hereby notified that any disclosure, copying, distribution, or taking of any action in reliance on the contents of this telecopied information is strictly prohibited. If you have received this telecopy in error, please immediately notify us by telephone at the number document to us. Thank you.

Attached To:

Marlene Marino

Source Information

OCHIN

Last update on 3:47 PM

Wang, Minghuang