Pneumonia: caixas do radiologista (branco) e pico do Grad-CAM
(verde: dentro da caixa; vermelho: fora)

00003028_006.png
escore 0,081



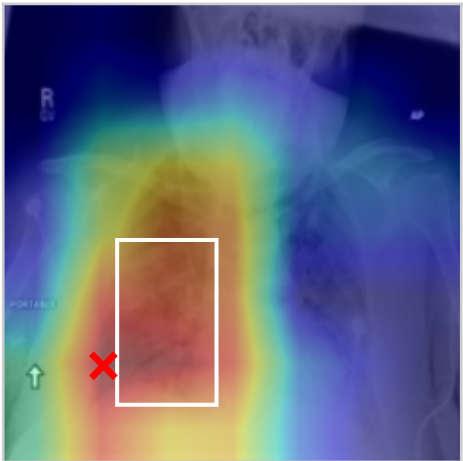

00003064_035.png
escore 0,083



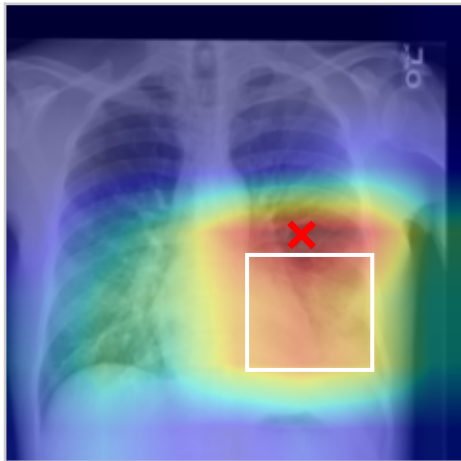

00003528_024.png
escore 0,040



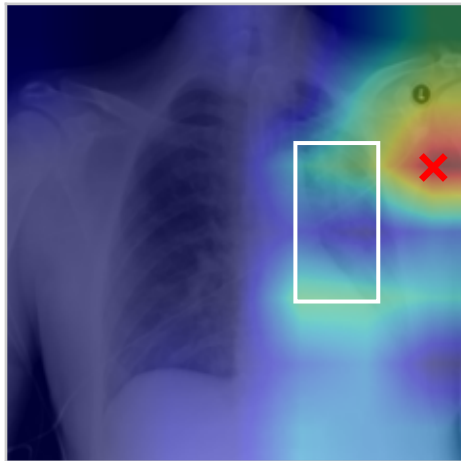

00004344_002.png
escore 0,036



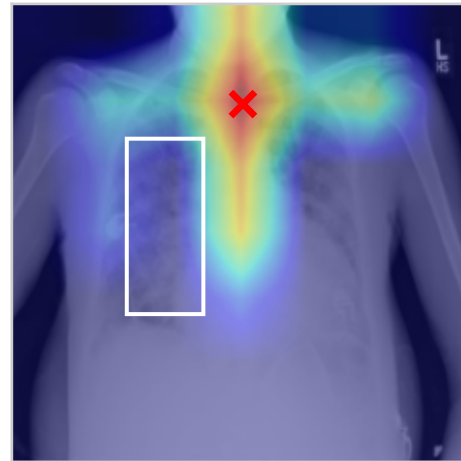

00007735_018.png
escore 0,024



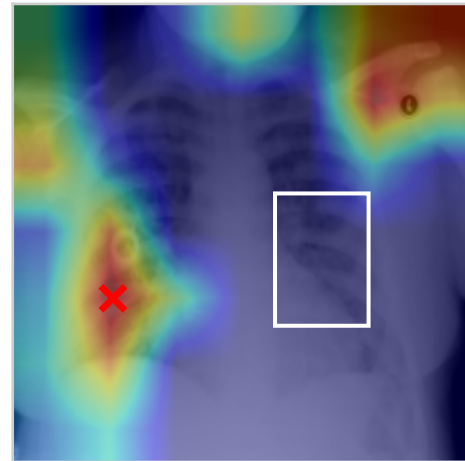

00008727_009.png
escore 0,004



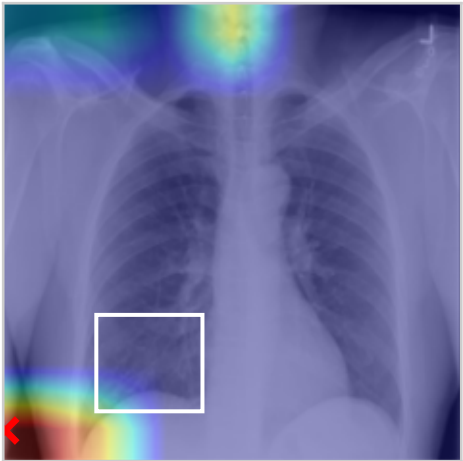

00009107_006.png
escore 0,073



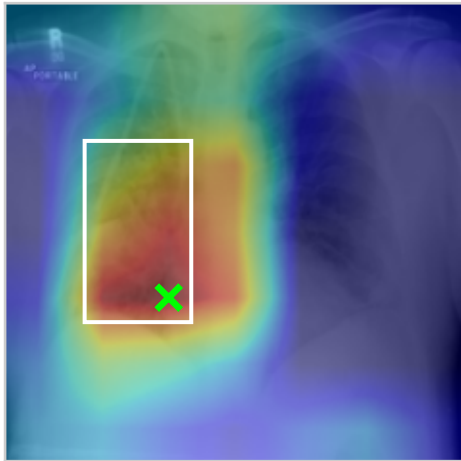

00010277_000.png
escore 0,006



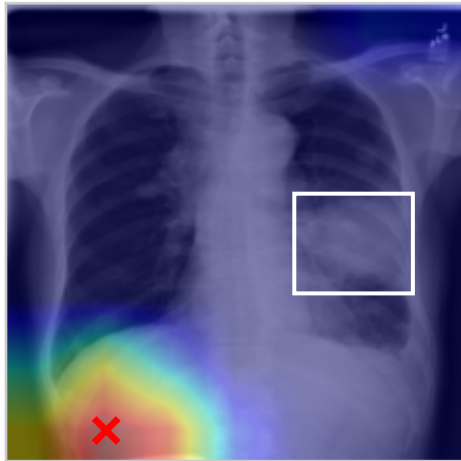

00012021_081.png
escore 0,011



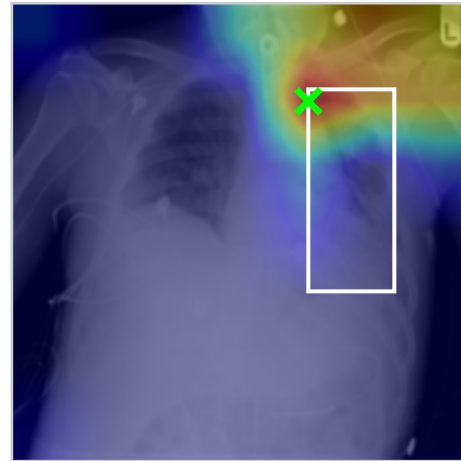

00012576_004.png
escore 0,009



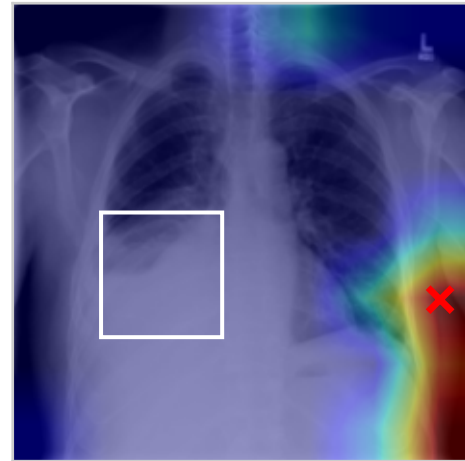

00014294_011.png
escore 0,019



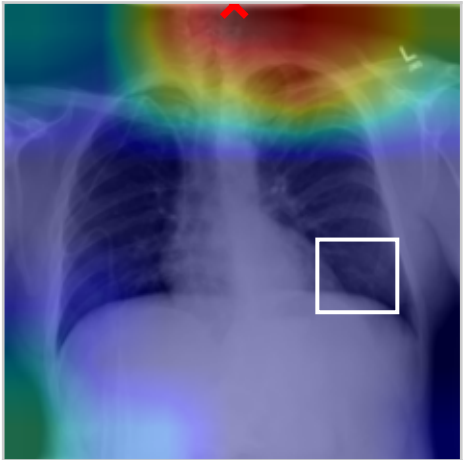

00017236_075.png
escore 0,046



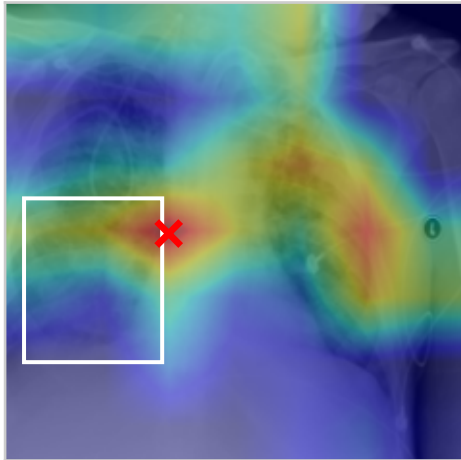

00018063_000.png
escore 0,029



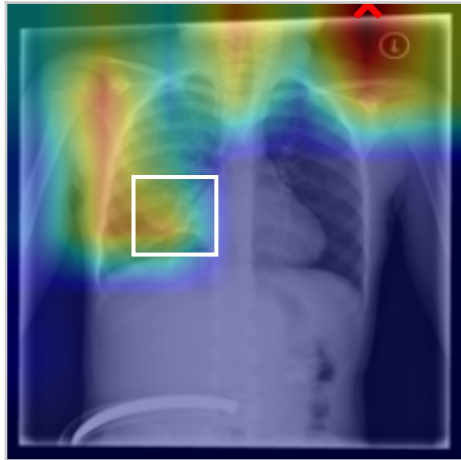

00021458_000.png
escore 0,062



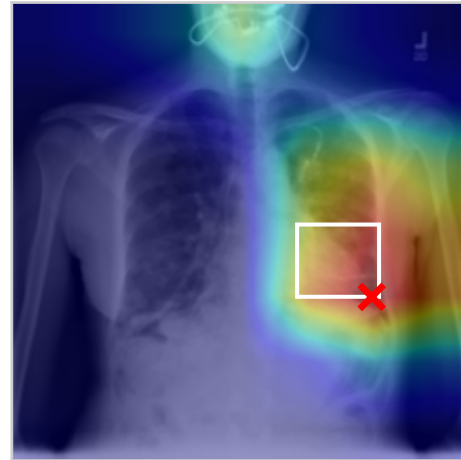

00022178_000.png
escore 0,010



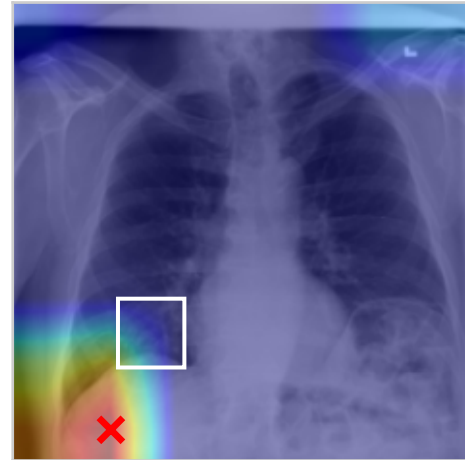

00022290_015.png
escore 0,017



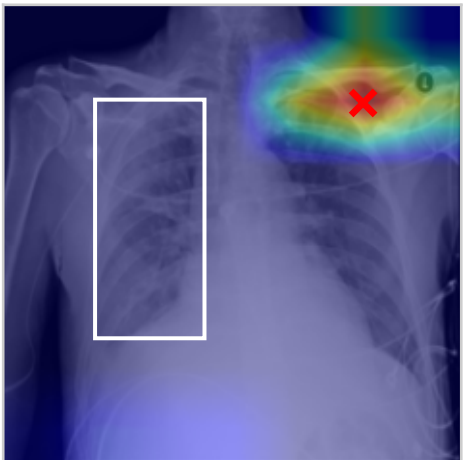

00023089_004.png
escore 0,019



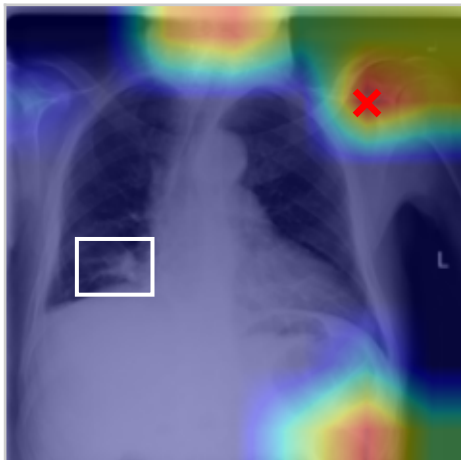

00027837_001.png
escore 0,014



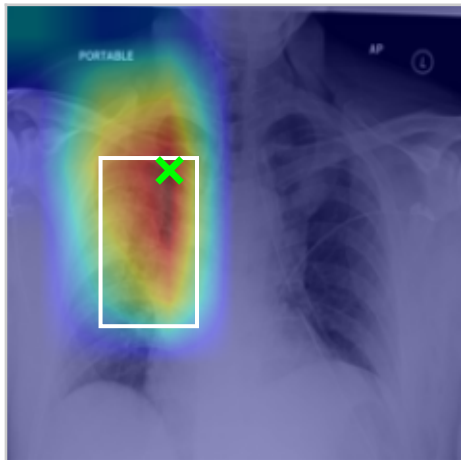

00029808_003.png
escore 0,049



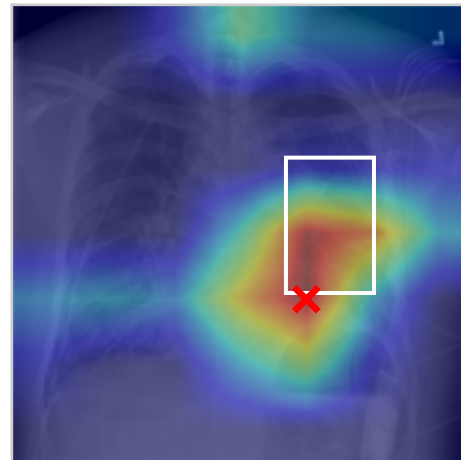

00029861_013.png
escore 0,158

