Atelectasia: caixas do radiologista (branco) e pico do Grad-CAM (verde: dentro da caixa; vermelho: fora)

00000181_061.png
escore 0,083



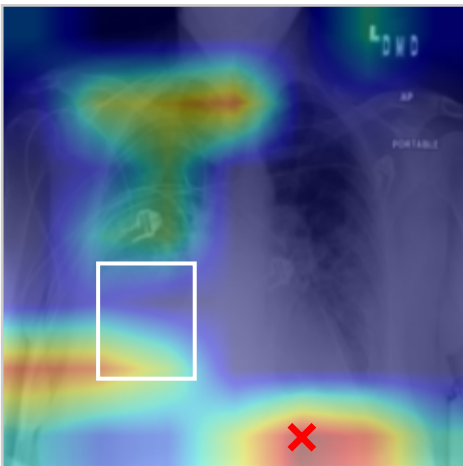

00003440_000.png
escore 0,057



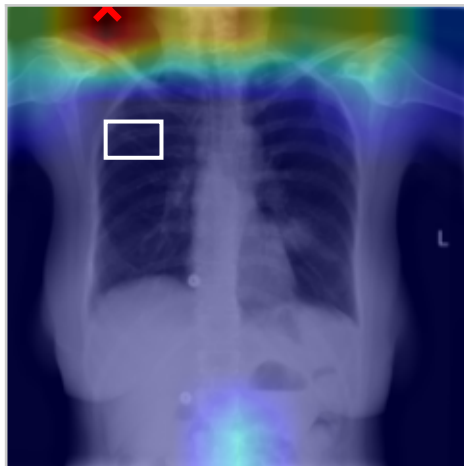

00003787_003.png
escore 0,833



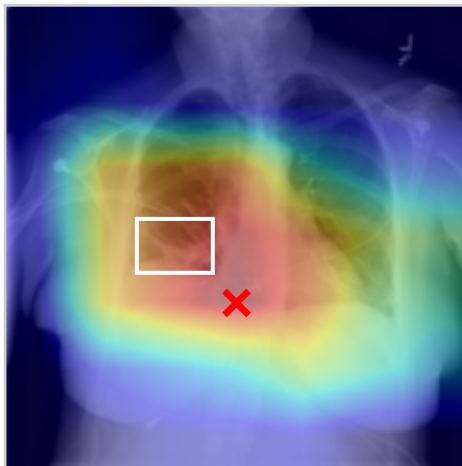

00013508_001.png
escore 0,310



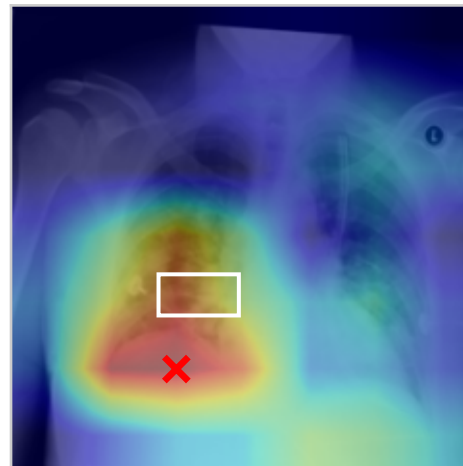

00014198_000.png
escore 0,086



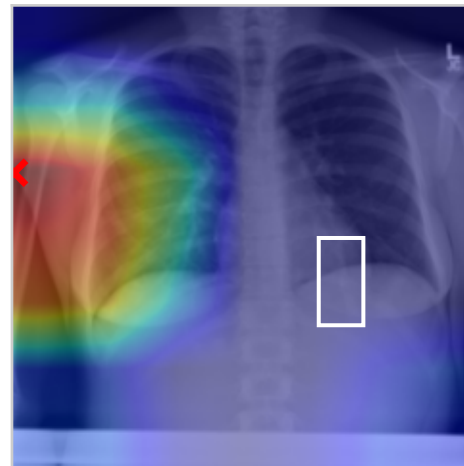

00014447_004.png
escore 0,131



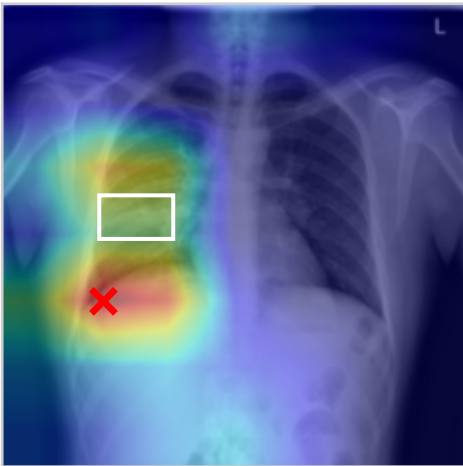

00014870_004.png
escore 0,202



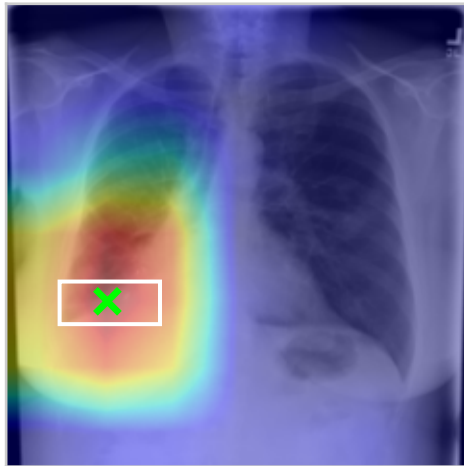

00016403_003.png
escore 0,153



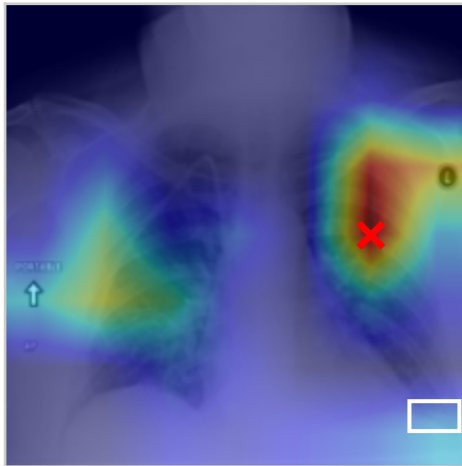

00016972_019.png
escore 0,161



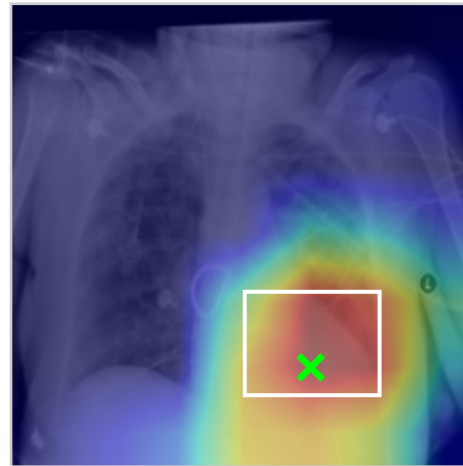

00017151_003.png
escore 0,434



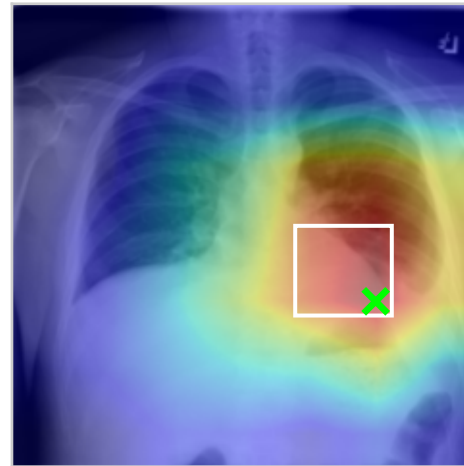

00017582_003.png
escore 0,740



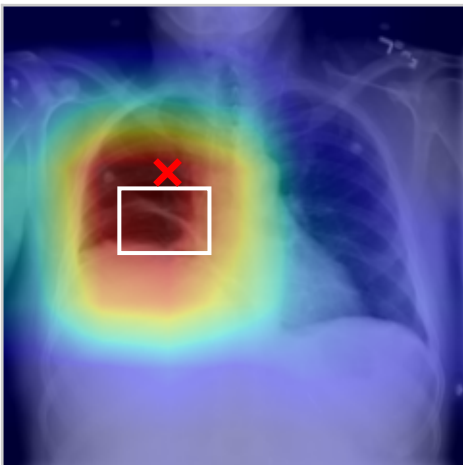

00019154_002.png
escore 0,129



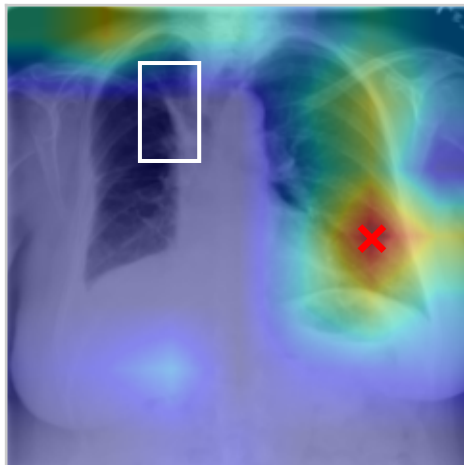

00020124_003.png
escore 0,079



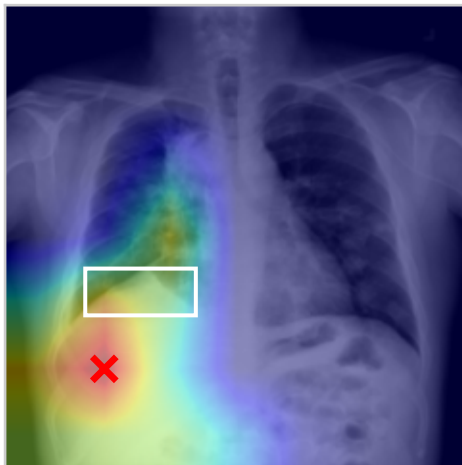

00021007_000.png
escore 0,035



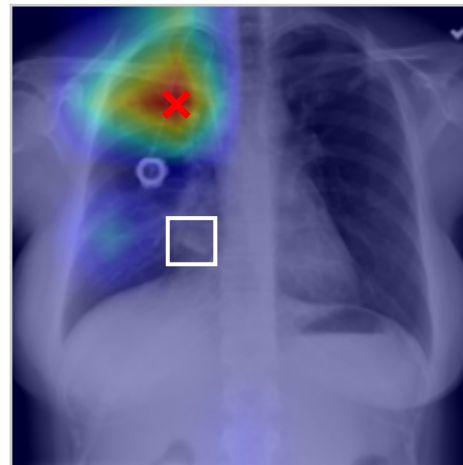

00021024_022.png
escore 0,133



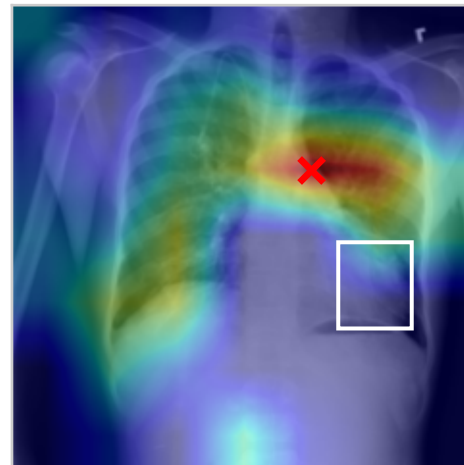

00021481_014.png
escore 0,219



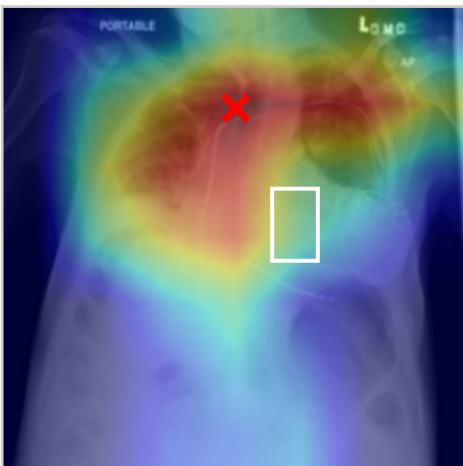

00021495_005.png
escore 0,164



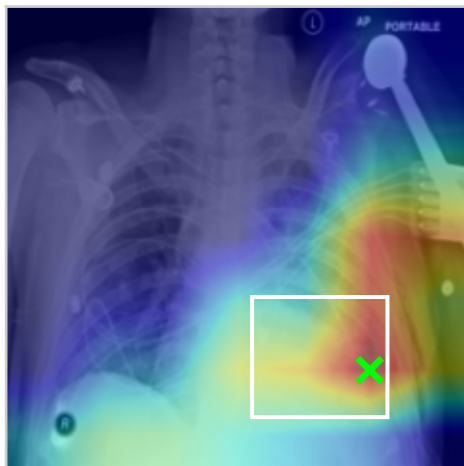

00021703_001.png
escore 0,413



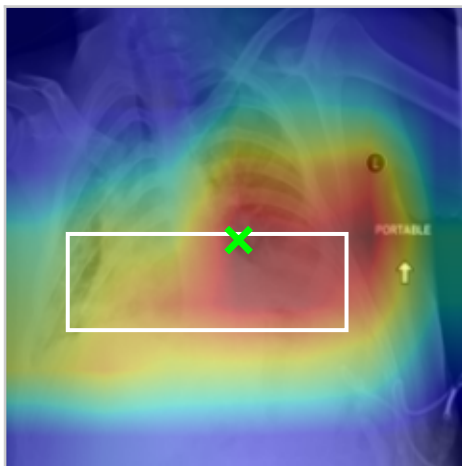

00025368_014.png
escore 0,158



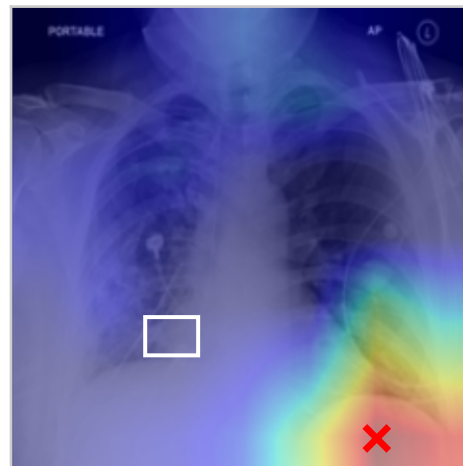

00028452_001.png
escore 0,581



00029940_007.png
escore 0,367



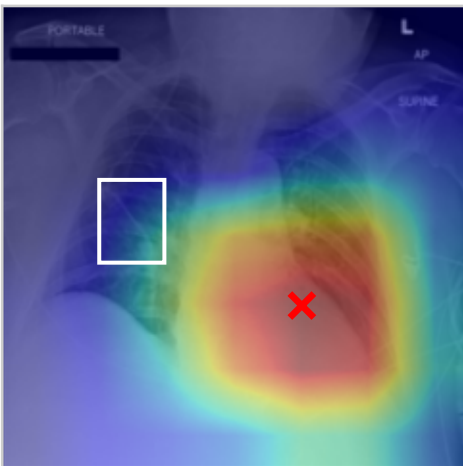

00030635_001.png
escore 0,334

