Efusão pleural: caixas do radiologista (branco) e pico do Grad-CAM
(verde: dentro da caixa; vermelho: fora)

00002583_014.png
escore 0,607



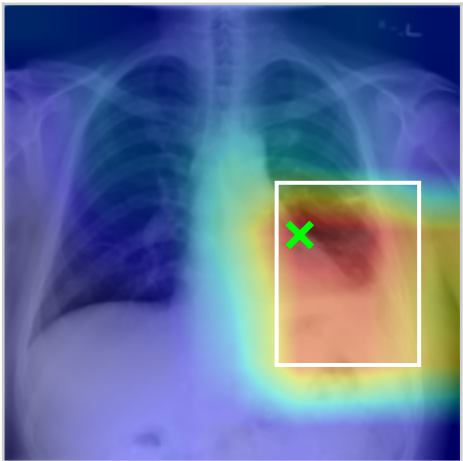

00008841_025.png
escore 0,275



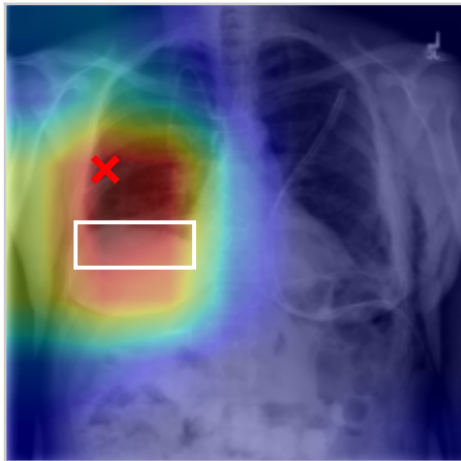

00010277_000.png
escore 0,624



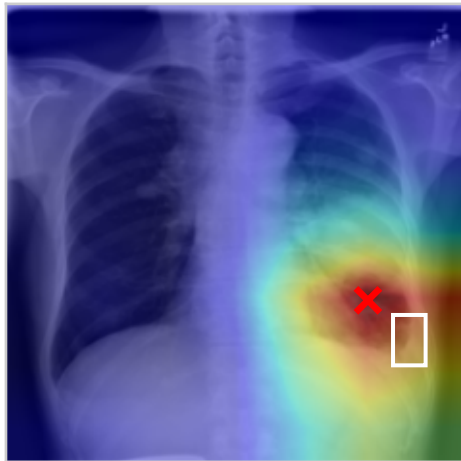

00011269_019.png
escore 0,525



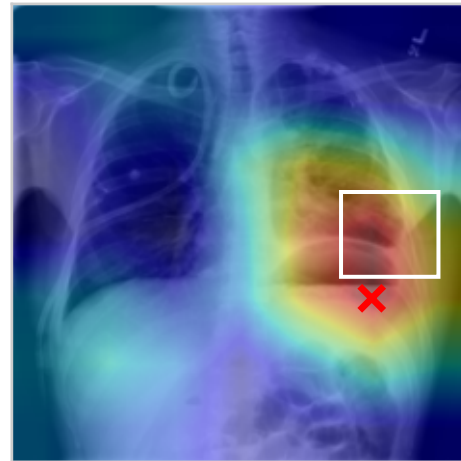

00012973_005.png
escore 0,524



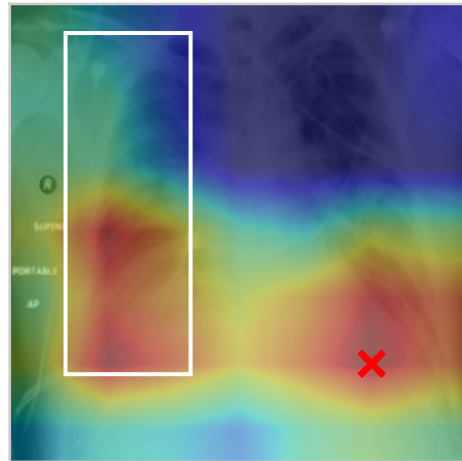

00014015_003.png
escore 0,799



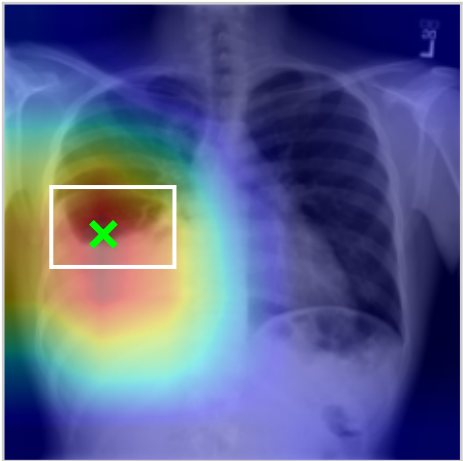

00014447_004.png
escore 0,014



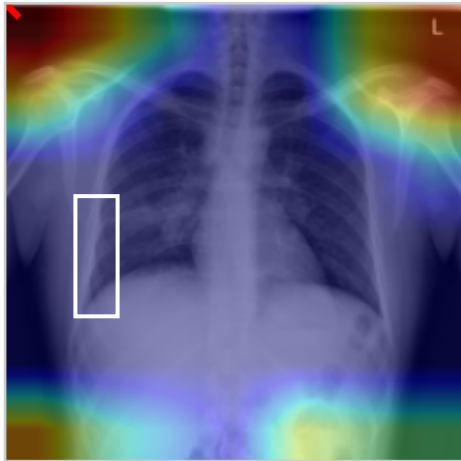

00016964_011.png
escore 0,677



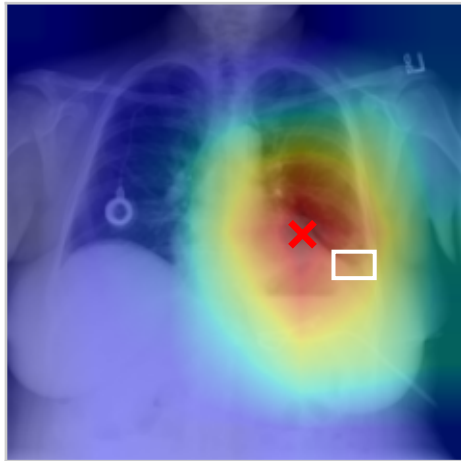

00016972_025.png
escore 0,334



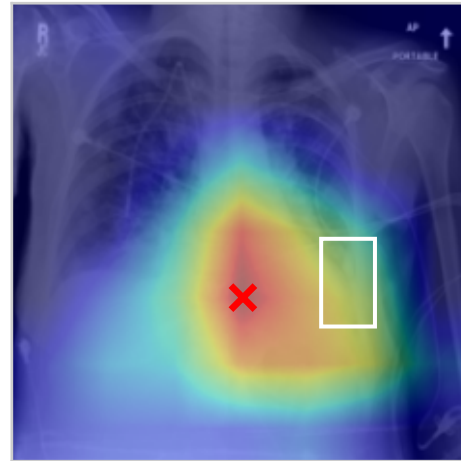

00017582_003.png
escore 0,301



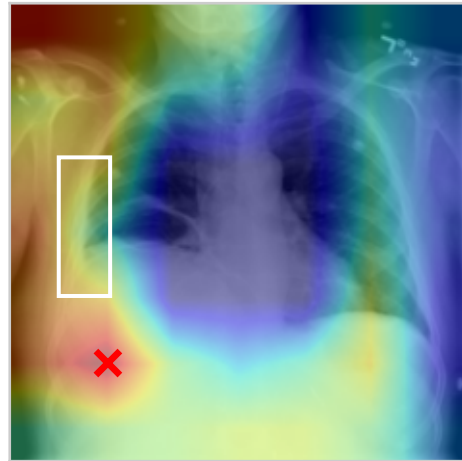

00021703_001.png
escore 0,497



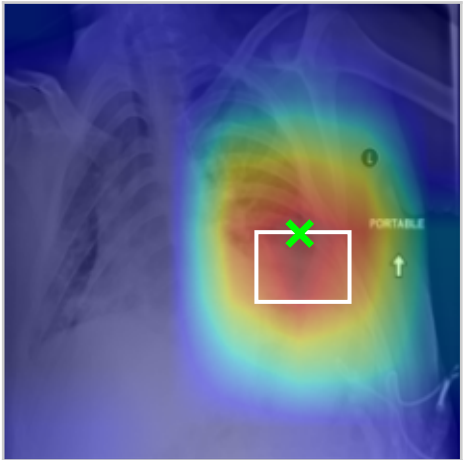

00025252_040.png
escore 0,167



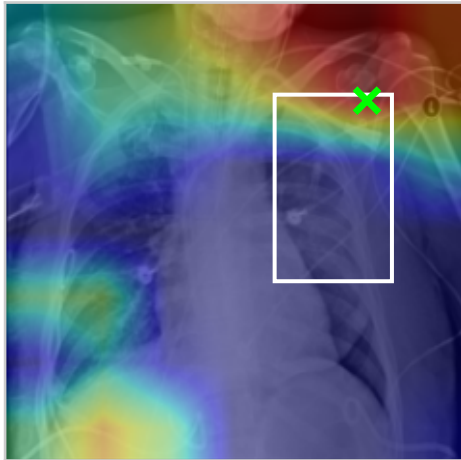

00025252_053.png
escore 0,766



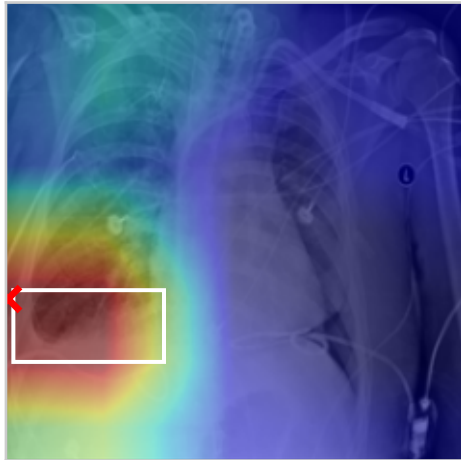

00025529_018.png
escore 0,756



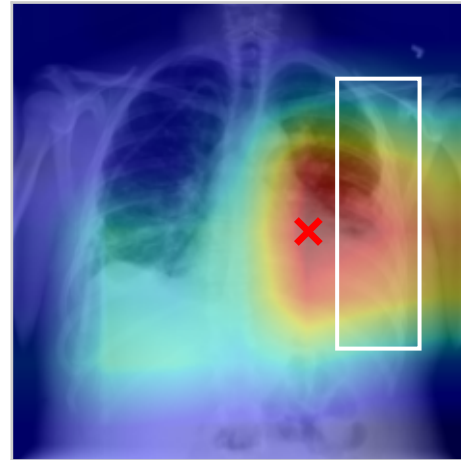

00025787_027.png
escore 0,240



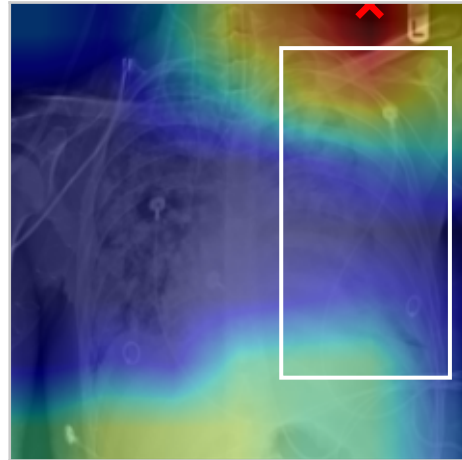

00027103_001.png
escore 0,074



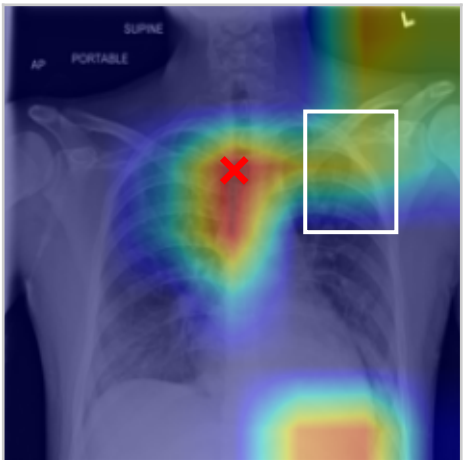

00028774_047.png
escore 0,758



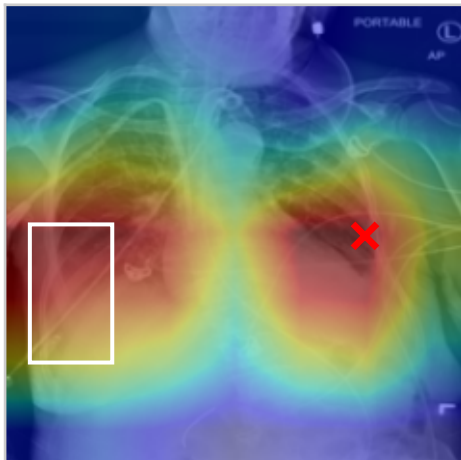

00029579_005.png
escore 0,239



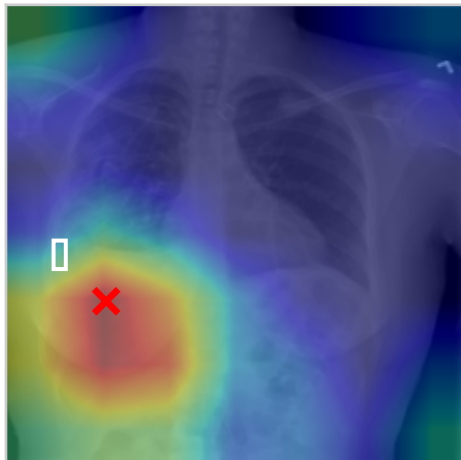

00029588_004.png
escore 0,419



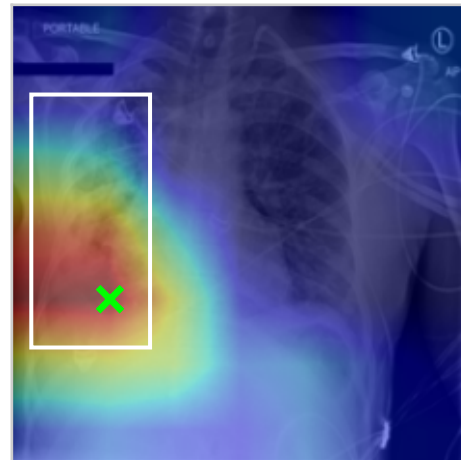

00030128_002.png
escore 0,705

