

# Report

Serial no. : 10758611

Patient : Aditya Singh

Age : 21

Gender : male

Examination of : Left Knee

View : AP

**Grade : 3**

19/11/2020 15:17:11

## Findings

1. Moderate Osteoarthritis with moderate multiple osteophytes
2. definite narrowing of joint space and some sclerosis
3. Possible deformity of bone ends is seen



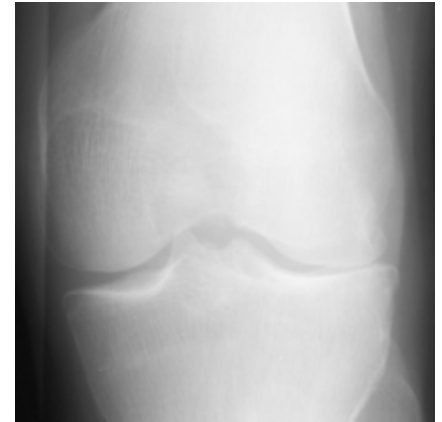

## Comments

1. "Moderate" stage of condition is present
2. Coricosteroids may be recommended
3. Do consult Doctor