

# Report

Serial no. : 11675716

Patient : Ashis Kumar

Age : 37

Gender : male

Examination of : Left Knee

View : AP

**Grade : 3**

23/10/2020 18:14:3

## Findings

1. Moderate Osteoarthritis with moderate multiple osteophytes
2. definite narrowing of joint space and some sclerosis
3. Possible deformity of bone ends is seen

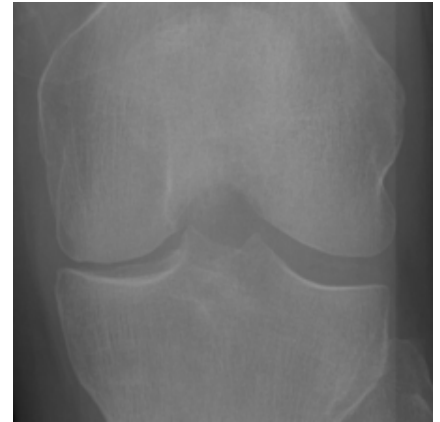

## Comments

1. "Moderate" stage of condition is present
2. Coricosteroids may be recommended
3. Do consult Doctor