

Report

Serial no. : 12620928

Patient : Gaurav Sharma

Age : 20

Gender : male

Examination of : Left Knee

View : AP

Grade : 3

18/11/2020 10:17:14

Findings

1. Moderate Osteoarthritis with moderate multiple osteophytes
2. definite narrowing of joint space and some sclerosis
3. Possible deformity of bone ends is seen



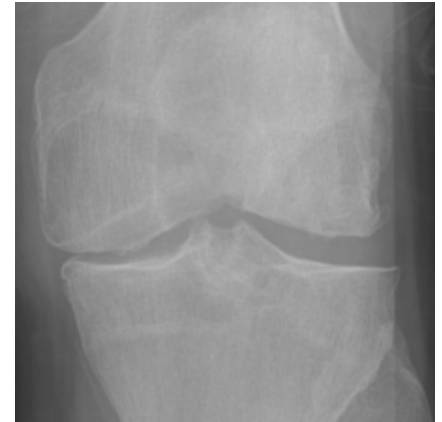

Comments

1. "Moderate" stage of condition is present
2. Coricosteroids may be recommended
3. Do consult Doctor