

Report

Serial no. : 15139428

Patient : Aayush Chakraborty

Age : 40

Gender : male

Examination of : Right Knee

View : AP

Grade : 2

23/10/2020 18:13:6

Findings

1. Minimal Osteoarthritis with Definite osteophytes
2. Possible joint space narrowing is seen
3. Osteoarthritis is definitely present although with minimum severity



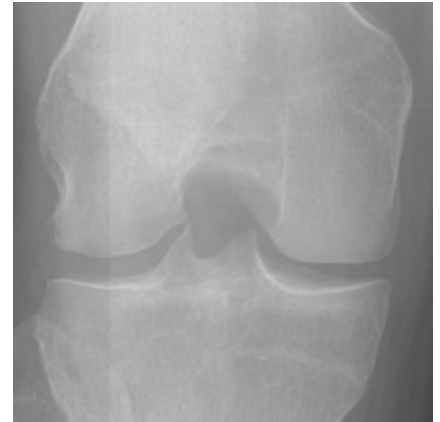

Comments

1. "Mild" stage of the condition is present
2. Protecting joints from exertion is recommended
3. Consulting Doctors is recommended