

Report

Serial no. : 17320196

Patient : Rimita Mondal

Age : 36

Gender : female

Examination of : Right Knee

View : AP

Grade : 0

23/10/2020 18:19:44

Findings

1. Indicates a definite absence of X-Ray changes of Osteoarthritis
2. No Osteoarthritis changes are detected.
3. Normal X-Ray is seen



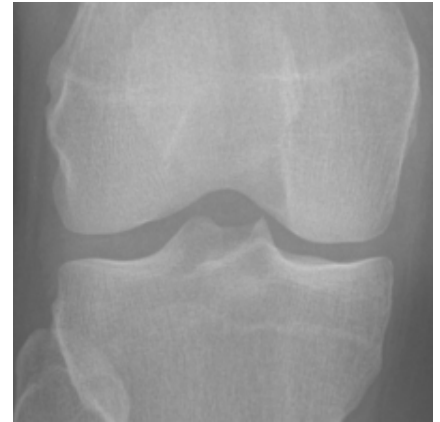

Comments

1. No need to consult doctors is recommended
2. No Osteoarthritis X-Ray changes are detected
3. No treatment is needed