

# Report

Serial no. : 18203191

Patient : Sourav Dey

Age : 55

Gender : male

Examination of : Left Knee

View : AP

**Grade : 2**

23/10/2020 18:16:37

## Findings

1. Minimal Osteoarthritis with Definite osteophytes
2. Possible joint space narrowing is seen
3. Osteoarthritis is definitely present although with minimum severity



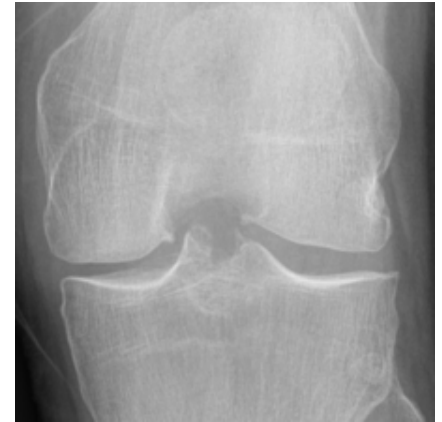

## Comments

1. "Mild" stage of the condition is present
2. Protecting joints from exertion is recommended
3. Consulting Doctors is recommended