

# Report

Serial no. : 19492720

Patient : Riya Saha

Age : 45

Gender : female

Examination of : Left Knee

View : AP

**Grade : 0**

23/10/2020 18:14:37

## Findings

1. Indicates a definite absence of X-Ray changes of Osteoarthritis
2. No Osteoarthritis changes are detected.
3. Normal X-Ray is seen



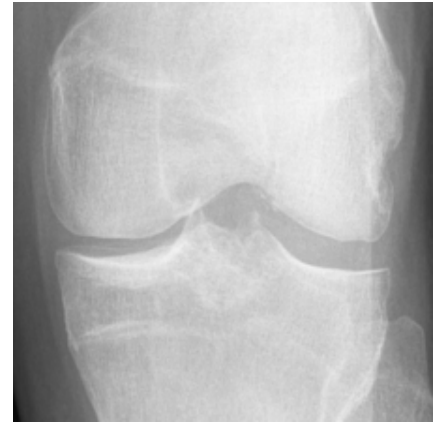

## Comments

1. No need to consult doctors is recommended
2. No Osteoarthritis X-Ray changes are detected
3. No treatment is needed