

Report

Serial no. : 42484995

Patient : Aayush Chakraborty

Age : 50

Gender : male

Examination of : Left Knee

View : AP

Grade : 3

9/10/2020 7:23:30

Findings

1. Moderate Osteoarthritis with moderate multiple osteophytes
2. definite narrowing of joint space and some sclerosis
3. Possible deformity of bone ends is seen



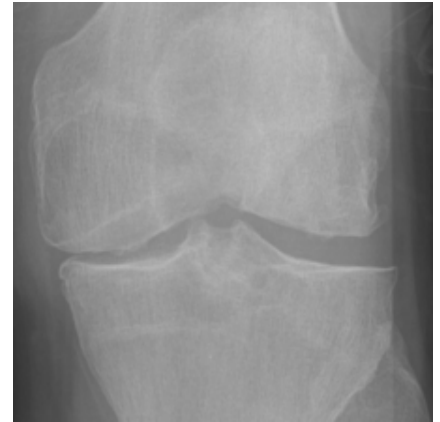

Comments

1. "Moderate" stage of condition is present
2. Coricosteroids may be recommended
3. Do consult Doctor