

# Report

Serial no. : 668176

Patient : Suraj Mondal

Age : 38

Gender : male

Examination of : Right Knee

View : AP

**Grade : 2**

9/10/2020 7:26:58

## Findings

1. Minimal Osteoarthritis with Definite osteophytes
2. Possible joint space narrowing is seen
3. Osteoarthritis is definitely present although with minimum severity



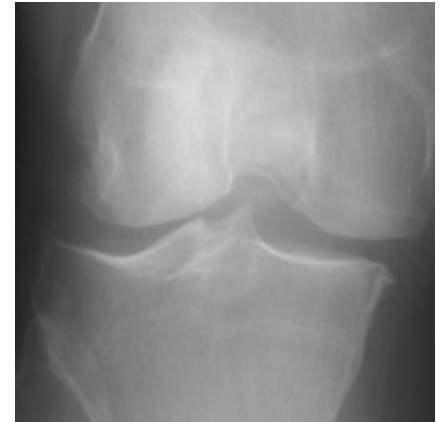

## Comments

1. "Mild" stage of the condition is present
2. Protecting joints from exertion is recommended
3. Consulting Doctors is recommended