Normal-only reconstruction: residual is evidence, not diagnosis

A. Familiar normal morphology



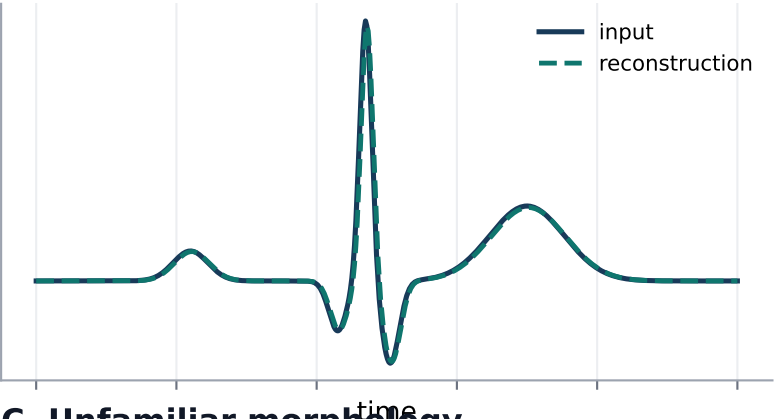

B. Small residual



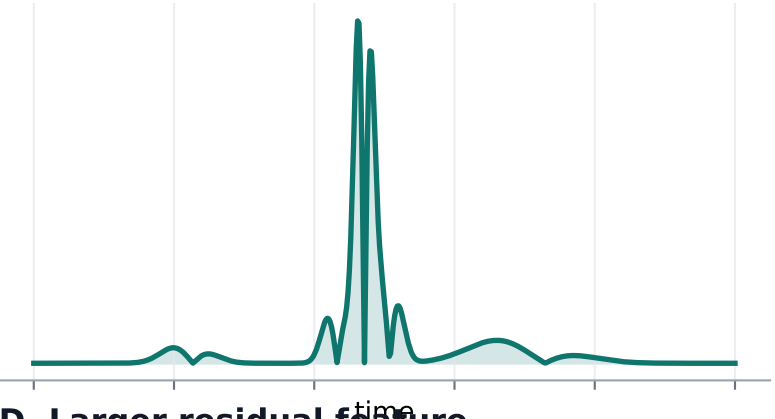

C. Unfamiliar morphology



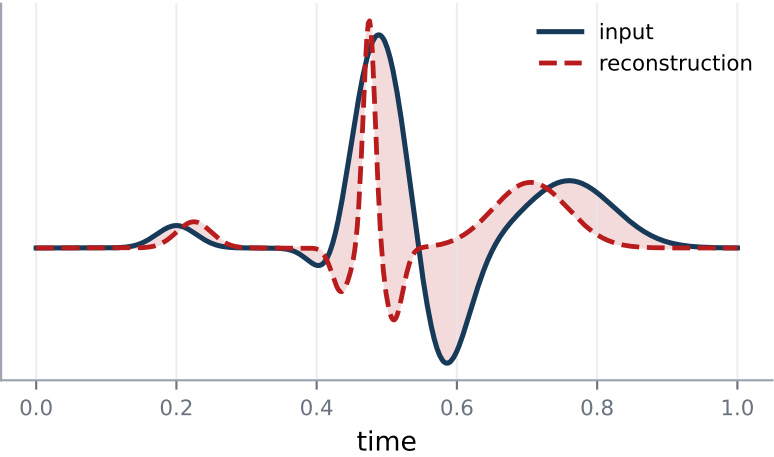

D. Larger residual feature



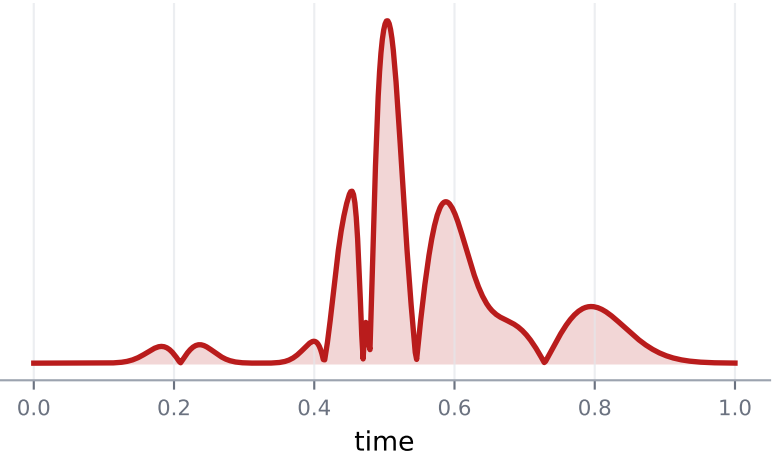

The supervised detector receives four residual summaries and decides together with morphology and RR evidence.