

A

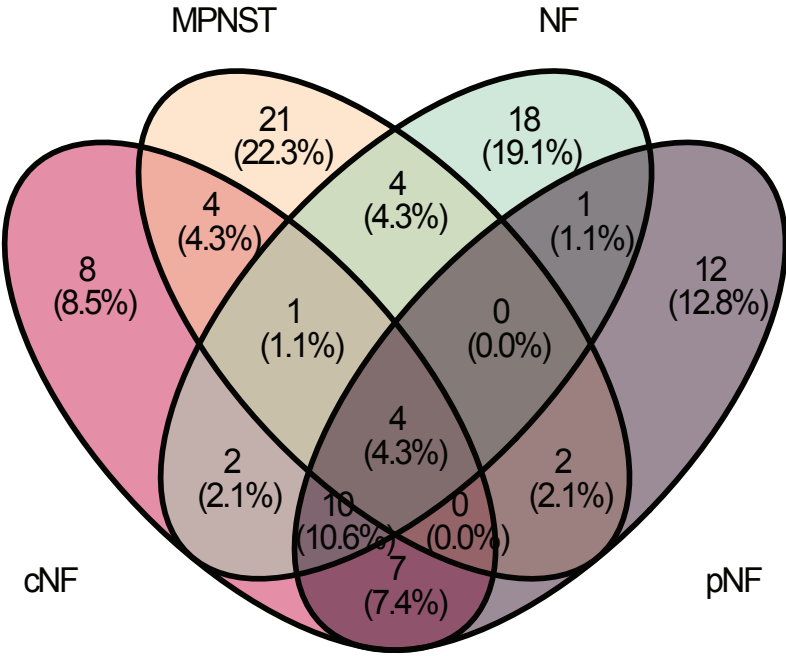

Class

- Class: Cutaneous Neurofibroma
- Class: Malignant Peripheral Nerve Sheath Tumor
- Class: Neurofibroma
- Class: Plexiform Neurofibroma

B<sub>i</sub>

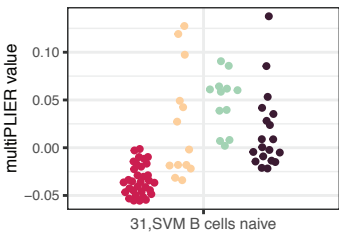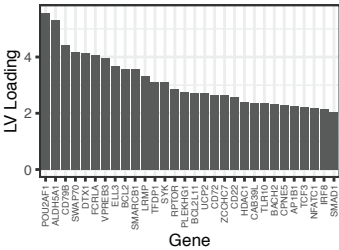

ii

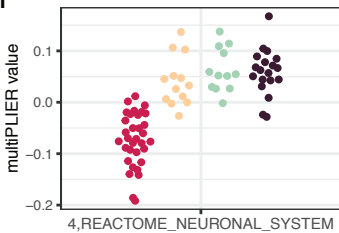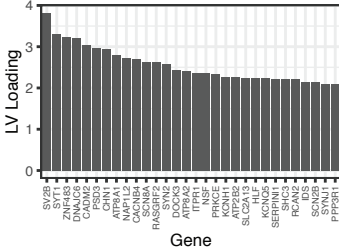

iii

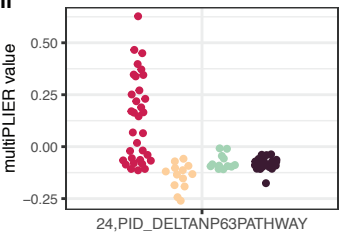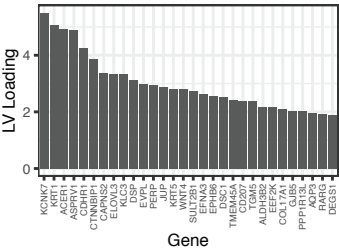

C<sub>i</sub>

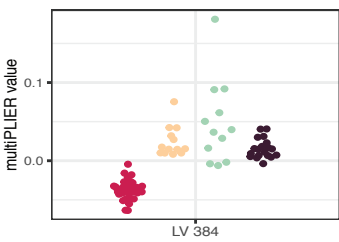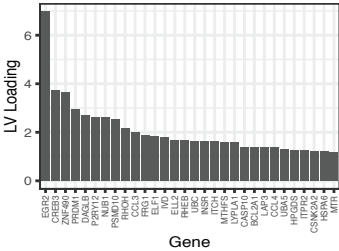

ii

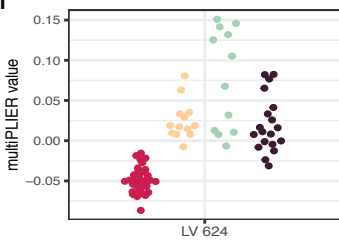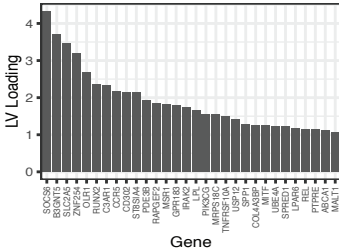

iii

