

## ***DATAMAN DEMONSTRATION PACKAGE***

25/16,Karachi Khana

Kanpur

Tel. No. : 0512-2376505

X-Ray Report

Radiology. No : 1790	Date : 16/Jun/2014
Patient Name : Baby SUHANA	Guardian Name :
Age/Sex : 11 Years/Female	0
Reffered By : DR.ANKUR GOEL(MBBS,MS,MCh)	
Address : .	

### **X-Ray Hand AP/OBL**

#### **X-RAY RIGHT HAND AP & OBLIQUE VIEWS:**

- *Proximal phalanx of ring finger is irregular in outline showing significant sclerosis & few faint ill defined radiolucencies at places with perifocal soft tissue swelling simulating most likely chronic infective process.*
- *Rest of the bones & joints underview appear within normal.*

Clonico-pathological correlation is suggested

---

**\*\* End of Report \*\***



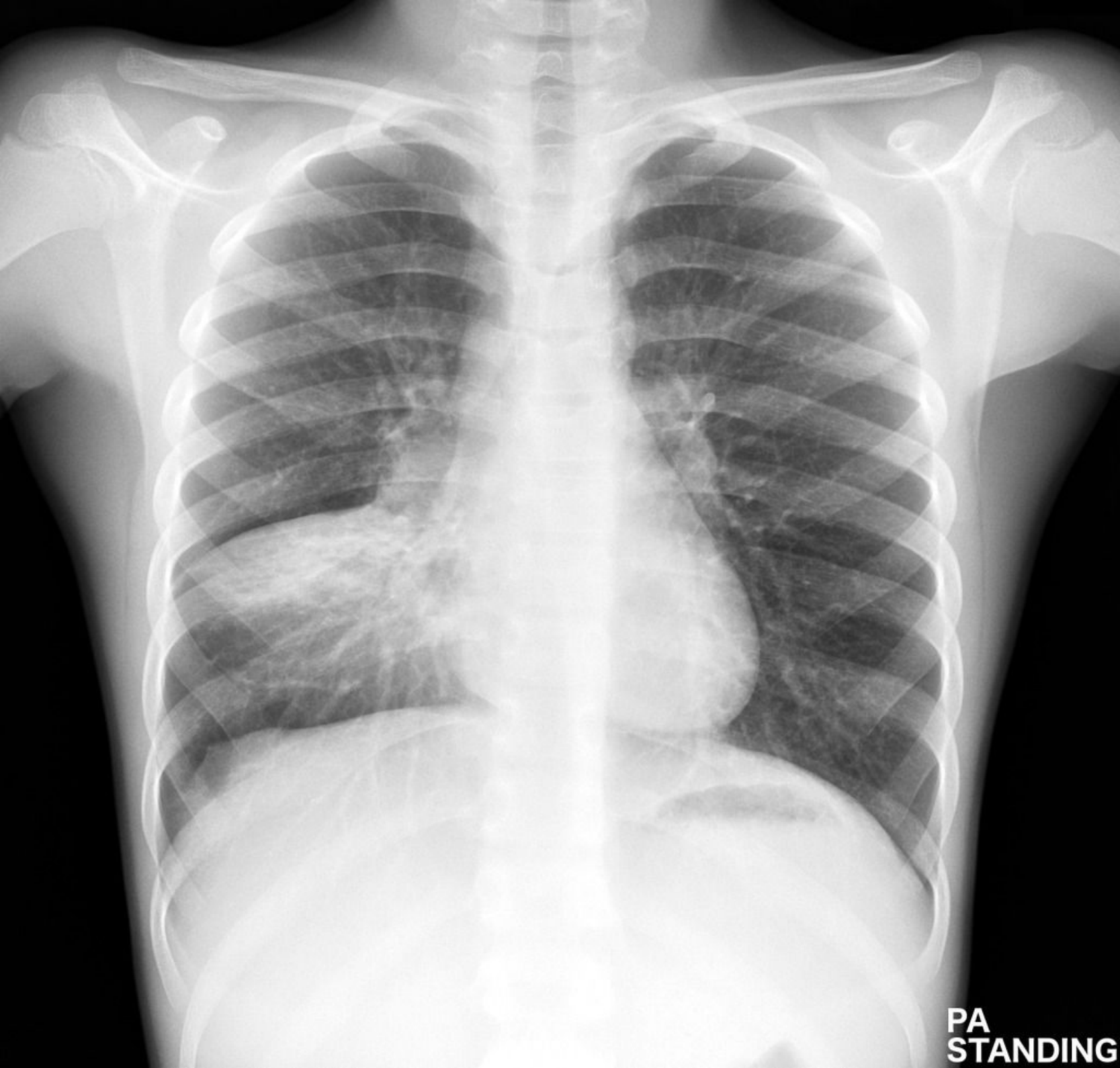

PA  
STANDING