

## Patient Scan Report

Patient Name: George

Patient ID: PTEBL5JG

Age: 30

Gender: Male

Radiologist Name: Dr. Deepak Reddy

Radiologist ID: 345621

Date: 2025-08-27

Time: 18:02:06

### Output Xray image 1:



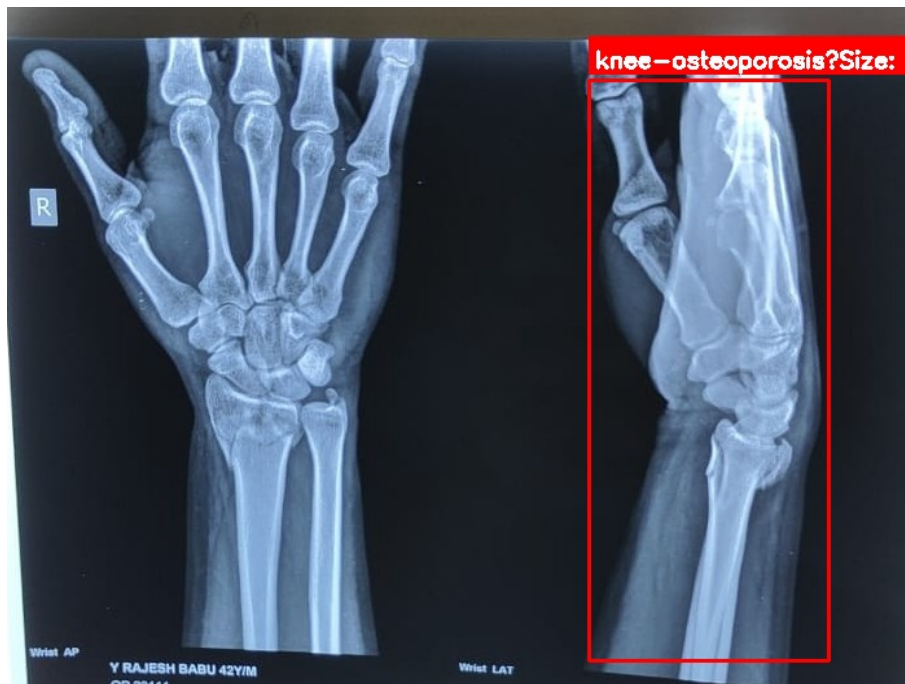

### Findings for Osteoporosis:

- Finding class is Osteoporosis (Knee)
- Reduced bone density with cortical thinning.

SETV.ASRV LLP, Avishkaran, NIPER, Balanagar, Hyderabad, Telangana, 500037.



Risks for Osteoporosis:

- Fragility fractures.

Recommended Tests for Osteoporosis:

- DEXA scan (bone density)
- X-ray (fracture risk)
- Blood tests (calcium, vitamin D)



Disclaimer:

The scans show areas that could be fractures, dislocations, arthritis, or no acute issues at all. To be sure, your doctor will review your history, examine you, and may order additional tests or imaging. This summary is informational only and isn't a substitute for professional medical advice. Please see a healthcare professional for diagnosis and treatment.

Dise

Body Part	Common Symptoms
Knee	Joint pain, Swelling, Limited flexion/extension, Instability

Spine

Doctor's Comments:

SETV.ASRV LLP, Avishkaran, NIPER, Balanagar, Hyderabad, Telangana, 500037.

**Signature:** \_\_\_\_\_

Name of Doctor: Dr. Prakash Vinay

Designation: Consultant Physician (MD)

Contact No: +91 XXXXXXXXXXX

**\*End of Report\***