

## Patient Scan Report

Patient Name: Abdul

Radiologist Name: Dr. Deepak Reddy

Patient ID: PTG49M1V

Radiologist ID: 345621

Age: 30

Date: 2025-08-27

Gender: Male

Time: 17:59:01

### Output Xray image 1:



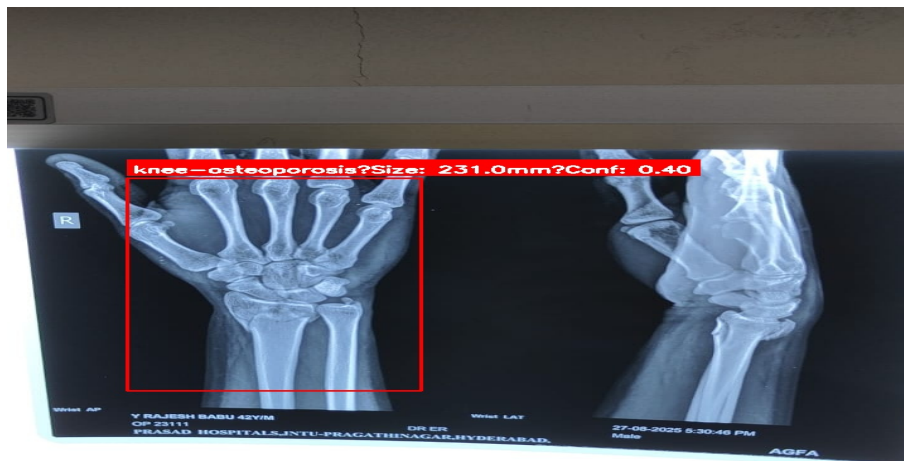

### Findings for Osteoporosis:

- Finding class is Osteoporosis (Knee)
- Reduced bone density with cortical thinning.

SETV.ASRV LLP, Avishkaran, NIPER, Balanagar, Hyderabad, Telangana, 500037.

**Risks for Osteoporosis:**

- Fragility fractures.

**Recommended Tests for Osteoporosis:**

- DEXA scan (bone density)
- X-ray (fracture risk)
- Blood tests (calcium, vitamin D)

**Disclaimer:**

The scans show areas that could be fractures, dislocations, arthritis, or no acute issues at all. To be sure, your doctor will review your history, examine you, and may order additional tests or imaging. This summary is informational only and isn't a substitute for professional medical advice. Please see a healthcare professional for diagnosis and treatment.

Body Part	Common Symptoms	Diseases
Knee	Joint pain, Swelling, Limited flexion/extension, Instability	Spine

**Doctor's Comments:**

SETV.ASRV LLP, Avishkaran, NIPER, Balanagar, Hyderabad, Telangana, 500037.

**Signature:** \_\_\_\_\_

Name of Doctor: Dr. Prakash Vinay

Designation: Consultant Physician (MD)

Contact No: +91 XXXXXXXXXXXX

**\*End of Report\***