

Patient Scan Report

Patient Name: Rajesh

Radiologist Name:

Patient ID: PTWWFA8K

Radiologist ID:

Age: 30

Date: 2025-08-27

Gender: Male

Time: 20:10:58

Output Xray image 1:



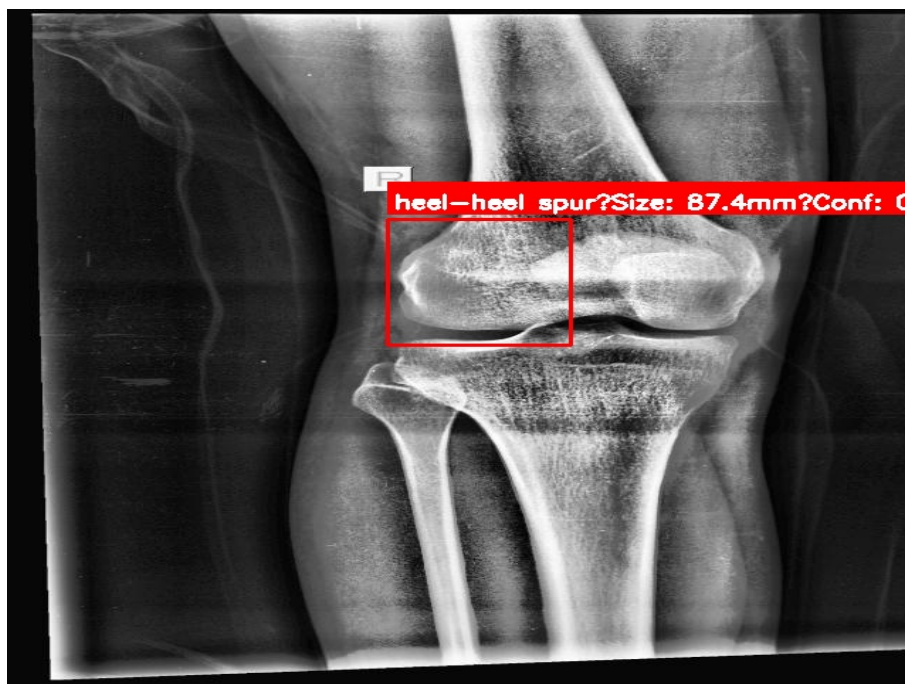

Findings for Heel Spur:

- Finding class is Heel Spur
- Bony outgrowth projecting from calcaneal tuberosity.

SETV.ASRV LLP, Avishkaran, NIPER, Balanagar, Hyderabad, Telangana, 500037.

Risks for Heel Spur:

- Chronic heel pain
- Altered gait.

Recommended Tests for Heel Spur:

- Ultrasound (fascia assessment)
- MRI (soft tissue detail)

Disclaimer:

The scans show areas that could be fractures, dislocations, arthritis, or no acute issues at all. To be sure, your doctor will review your history, examine you, and may order additional tests or imaging. This summary is informational only and isn't a substitute for professional medical advice. Please see a healthcare professional for diagnosis and treatment.

Disease Symptoms Table:

Body Part	Common Symptoms
Knee	Joint pain, Swelling, Limited flexion/extension, Instability
Spine	Back pain, Restricted movement, Radiculopathy, Postural changes
Heel	Heel pain, Difficulty walking, Morning stiffness, Swelling
Wrist	Wrist pain, Limited range of motion, Grip weakness, Swelling

Doctor's Comments:



THE SETV.G HOSPITAL
Accurate | Caring | Instant

Phone: 040-XXXXXXXXXX / +91 XX XXX XXX

Email: setvgbhospital@gmail.com

SETV.ASRV LLP, Avishkaran, NIPER, Balanagar, Hyderabad, Telangana, 500037.

Signature: _____

Name of Doctor:

Designation:

Contact No: +91 XXXXXXXXXXX

End of Report