### THE SETV.G HOSPITAL

### **Accurate | Caring | Instant**

Phone: 040-XXXXXXXXX / +91 XX XXX XXX

Email: setvgbhospital@gmail.com

SETV.ASRV LLP, Avishkaran, NIPER, Balanagar, Hyderabad, Telangana, 500037.

# **Patient Scan Report**

Patient Name: Abdul Radiologist Name: Dr. Deepak Reddy

Patient ID: PTRV3TYS Radiologist ID: 345621

Age: 30 Date: 2025-08-27

Gender: Male Time: 18:05:02

# **Output Xray image 1:**



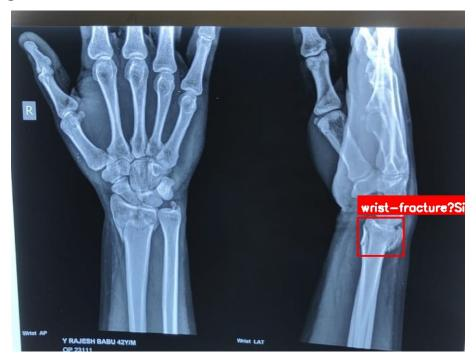

# **Findings for Fracture:**

- Finding class is Wrist Fracture
- X-ray shows disruption of cortical continuity with possible displacement or angulation.

# THE SETV.G HOSPITAL

### **Accurate | Caring | Instant**

Phone: 040-XXXXXXXXX / +91 XX XXX XXX

Email: setvgbhospital@gmail.com

SETV.ASRV LLP, Avishkaran, NIPER, Balanagar, Hyderabad, Telangana, 500037.

#### **Risks for Fracture:**

- Malunion or nonunion
- Arthritis risk.

#### **Recommended Tests for Fracture:**

- - CT scan (complex fractures)
- MRI (ligament injury)

#### Disclaimer:

The scans show areas that could be fractures, dislocations, arthritis, or no acute issues at all. To be sure, your doctor will review your history, examine you, and may order additional tests or imaging. This summary is informational only and isn't a substitute for professional medical advice. Please see a healthcare professional for diagnosis and treatment.

Dise

Body Part	Common Symptoms
Knee	Joint pain, Swelling, Limited flexion/extension, Instability

Spine

#### **Doctor's Comments:**

# THE SETV.G HOSPITAL

Accurate | Caring | Instant

Phone: 040-XXXXXXXXX / +91 XX XXX XXX

Email: setvgbhospital@gmail.com

SETV.ASRV LLP, Avishkaran, NIPER, Balanagar, Hyderabad, Telangana, 500037.

Signature:
------------

Name of Doctor: Dr. Prakash Vinay

Designation: Consultant Physician (MD)

Contact No: +91 XXXXXXXXXX

\*End of Report\*