

Patient Scan Report

Patient Name: Rajesh

Radiologist Name: Dr. Deepak Reddy

Patient ID: PTKSWENG

Radiologist ID: 345621

Age: 42

Date: 2025-08-27

Gender: Male

Time: 18:11:21

Output Xray image 1:



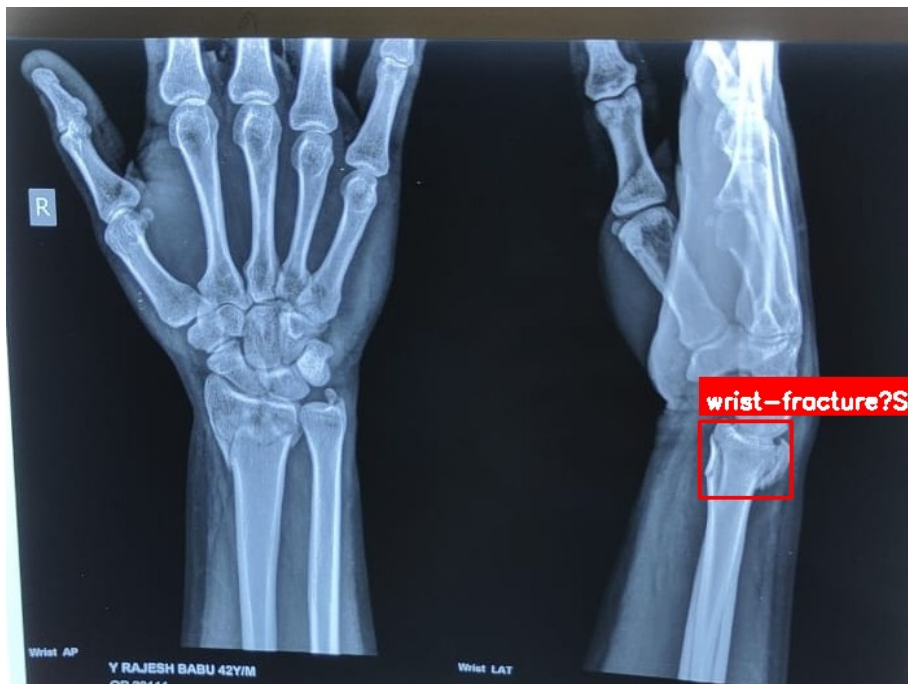

Findings for Fracture:

- Finding class is Wrist Fracture
- X-ray shows disruption of cortical continuity with possible displacement or angulation.

SETV.ASRV LLP, Avishkaran, NIPER, Balanagar, Hyderabad, Telangana, 500037.

Risks for Fracture:

- Malunion or nonunion
- Arthritis risk.

Recommended Tests for Fracture:

- - CT scan (complex fractures)
- MRI (ligament injury)

Disclaimer:

The scans show areas that could be fractures, dislocations, arthritis, or no acute issues at all. To be sure, your doctor will review your history, examine you, and may order additional tests or imaging. This summary is informational only and isn't a substitute for professional medical advice. Please see a healthcare professional for diagnosis and treatment.

Disease Symptoms Table:

Body Part	Common Symptoms
Knee	Joint pain, Swelling, Limited flexion/extension, Instability
Spine	Back pain, Restricted movement, Radiculopathy, Postural changes
Heel	Heel pain, Difficulty walking, Morning stiffness, Swelling
Wrist	Wrist pain, Limited range of motion, Grip weakness, Swelling

Doctor's Comments:

SETV.ASRV LLP, Avishkaran, NIPER, Balanagar, Hyderabad, Telangana, 500037.

Signature: _____

Name of Doctor: Dr. Prakash Vinay

Designation: Consultant Physician (MD)

Contact No: +91 XXXXXXXXXXX

End of Report