MedFusion AI

AI-Assisted Personal Health Summary Report

Institutional Ref: MF-2026-17917178 | Accredited Automated Analysis | A4 Clinical Standard

CONFIDENTIAL REPORT
For Patient & Physician Review

PATIENT IDENTIFICATION

Patient Name : Demo Patient
Patient ID : PID-575485
Email Address : demo.patient@example.com

EXAMINATION & FILE DETAILS

Study Type : Chest X-ray (Frontal Projection)
Source File : 1791717810817-hy5uhc0.jpg
Date & Time : 11 Oct 2026 at 04:53 PM

REVIEW RECOMMENDED

Findings identified outside normal limits. Qualified medical clinician review is advised.

EXECUTIVE CLINICAL SUMMARY

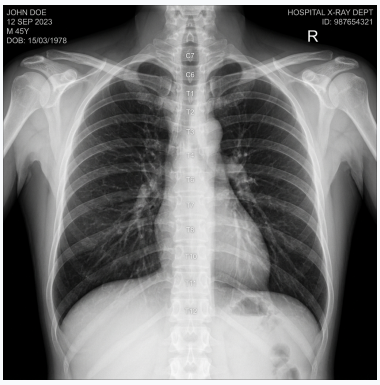
- Focal parenchymal density disparity observed in the left lower lung field compared to contralateral zone.
- Cardiac silhouette shows prominent transverse diameter (estimated CTR 0.68).

NOTABLE OBSERVATIONS REQUIRING REVIEW:

& Subtle radio-density finding in left lower lung zone

& Borderline cardiothoracic ratio (0.68)

SOURCE IMAGE CAPTURE



Analyzed Capture: 1791717810817-hy5uhc0.

PRELIMINARY AI CLINICAL IMPRESSION

Evidence of subtle focal radio-density in the lower lung zone. Clinical correlation and formal over-read by a board-certified radiologist are recommended to evaluate for early pneumonic consolidation, atelectasis, or projection artifact.

IMPORTANT MEDICAL DISCLAIMER

MedFusion AI provides AI-assisted personal health informational analysis. It does not provide medical diagnosis, prescribe treatments, or replace a doctor. Always consult a qualified medical professional for health decisions. This is a demo report with synthetic/example data.

DETAILED CLINICAL ANALYSIS — EXAMINATION FINDINGS

Ref: MF-2026-17917178 | Study: Chest X-ray (Frontal Projection)

The following structured table enumerates parameters, anatomical regions, and biomarker values evaluated by the analysis pipeline.

PARAMETER / REGION	OBSERVED RESULT / MEASUREMENT	REFERENCE CRITERIA	STATUS
Lung Fields	Asymmetric opacity in left lower zone	Bilateral symmetric aerated parenchyma	Review Required
Consolidation / Opacity	Subtle opacity (left lower lobe)	No focal airspace consolidation	Indeterminate
Cardiothoracic Ratio (CTR)	CTR estimated at 0.68 (Normal: <= 0.50)	<= 0.50 (Frontal projection)	Review Required
Pleural Spaces	No gross blunting or large effusion identified	Sharp, acute costophrenic angles	Within Limits
Thoracic Cage & Ribs	Visible rib contours and clavicular alignment intact	Intact cortical bone margins	Within Limits
Image Technical Quality	Optimal	Diagnostic sharpness and inspiratory effort	Adequate

TECHNICAL QUALITY METRICS & MEASUREMENT SPECIFICATIONS

Image Dimensions: 1024 × 1024 px (Aspect Ratio: 1)

Sharpness Variance (Laplacian): 457 | Contrast Standard Deviation: 76.5

Mean Luminance Level: 111.8 / 255 | Overall Technical Grade: Optimal

Quality Note: No technical degradation, extreme under/over exposure, or severe motion artifacts detected.

Limitations: Automated quality scoring reflects 2D sensor capture and does not guarantee complete diagnostic visibility of microscopic features.

NUMERICAL MEASUREMENTS & ALGORITHMIC INDICES

CARDIOTHORACIC RATIO:	0.68
LOWER ZONE ASYMMETRY:	-0.153
SHARPNESS VARIANCE:	457

1. EVIDENCE-BASED SYNTHESIS & UNCERTAINTY ANALYSIS

Evidence of subtle focal radio-density in the lower lung zone. Clinical correlation and formal over-read by a board-certified radiologist are recommended to evaluate for early pneumonic consolidation, atelectasis, or projection artifact.

Uncertainty Context: Single-view projection imaging cannot fully eliminate retrocardiac or sub-diaphragmatic overlap. Volumetric 3D features are not visible.

2. CLINICAL NEXT STEPS & FOLLOW-UP TIMELINE

1. Correlate with clinical history (cough, fever, dyspnea, auscultation findings).
2. Request formal radiologist over-read for diagnostic confirmation.
3. Repeat PA and lateral views if clinical suspicion of lower respiratory infection persists.

3. RED-FLAG WARNING SIGNS (SEEK IMMEDIATE EMERGENCY CARE)

&¡ Severe or acute chest pain, sudden difficulty breathing, coughing up blood (hemoptysis).
&¡ High fever (> 102°F / 38.9°C), severe dizziness, confusion, or sudden altered mental status.
&¡ Rapidly growing, bleeding, or ulcerating skin lesion with jagged asymmetric boundaries.
&¡ Extreme lethargy, pale clammy skin, or signs of severe dehydration / sepsis.

INSTITUTIONAL MEDICAL DISCLAIMER

MedFusion AI provides AI-assisted personal health informational analysis. It does not provide medical diagnosis, prescribe treatments, or replace a doctor. Always consult a qualified medical professional for health decisions. This is a demo report with synthetic/example data.

VERIFIED BY ENGINE

MedFusion AI Pipeline v2.4
SHA-256 Checksum: Verified
Signed: 11 Oct 2026