

DentalAI

Dental Caries Detection Report

Patient Name	Kashif Bhutto	Patient ID	PT-2026-4MZU0
Report ID	RPT-Q0LM6H99	Date of Analysis	May 05, 2026
Time of Analysis	11:57 AM	Analyzed File	003_00026_08_a091_jpg.rf.613be6cf50666875cdb498d9183bf262.jpg
Generated By	DentalAI AI-Assisted Dental Analysis System	Cavity Confidence	Single cavity detected (56.1% max confidence)

This report is AI-generated and is intended for informational purposes only. It does not constitute a medical diagnosis. Please consult a licensed dental professional for clinical evaluation.

Radiographic Analysis - Annotated Image

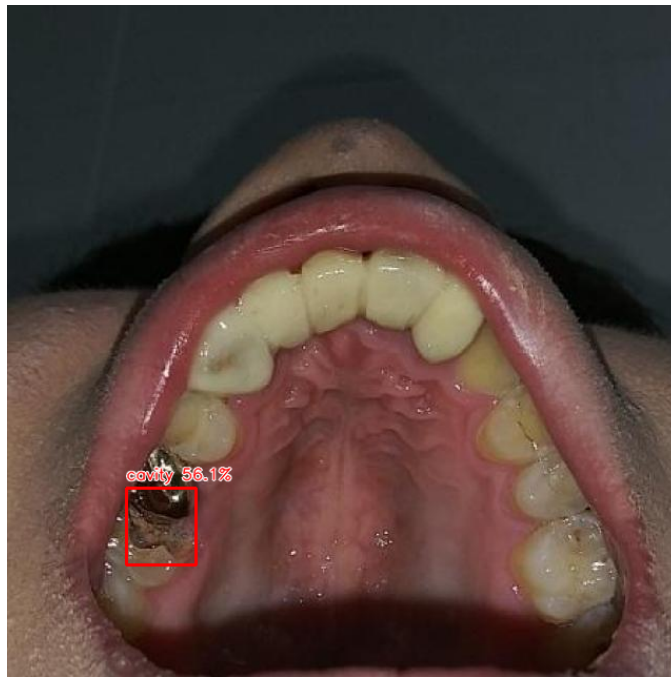

Figure 1: AI-detected regions of interest are highlighted. When no cavity is detected, the original image is shown without bounding boxes.

Class	Region Coordinates	Confidence Score	Severity Level
cavity	(113, 459) - (179, 532)	56.1%	Moderate Concern

Image-Specific Findings

This scan contains 1 cavity detection(s). The findings below are generated from this specific image only and do not include non-cavity detections.

Region	Class	Bounding Box	Confidence	Image-Specific Note
Region 1	cavity	(113, 459) - (179, 532)	56.1%	Cavity-only detection used for report generation.

Clinical interpretation is limited to what the model highlighted in this specific image. Non-cavity predictions are excluded from the report to keep the output image-specific and clinically clearer.

Final Verdict

Verdict Level: Mild

Early or mild signs of dental caries may be present in 1 region(s). Professional evaluation is advised to confirm findings and discuss preventive care.

General Dental Health Recommendations

- Brush twice daily with fluoride toothpaste.
- Floss daily to remove interproximal plaque.
- Limit sugary and acidic food and drink intake.
- Schedule professional cleanings every 6 months.
- Drink fluoridated water where available.
- Do not ignore tooth sensitivity - seek early evaluation.