

DentalAI

Dental Caries Detection Report

Patient Name	Kashif Bhutto	Patient ID	PT-2026-4MZU0
Report ID	RPT-B04F8XLI	Date of Analysis	May 05, 2026
Time of Analysis	10:45 AM	Analyzed File	003_00042_06_a091_jpg.rf.7d4b157617076e4117954af9ffbca9c4.jpg
Generated By	DentalAI AI-Assisted Dental Analysis System	Cavity Confidence	Single cavity detected (52.9% max confidence)

This report is AI-generated and is intended for informational purposes only. It does not constitute a medical diagnosis. Please consult a licensed dental professional for clinical evaluation.

Radiographic Analysis - Annotated Image

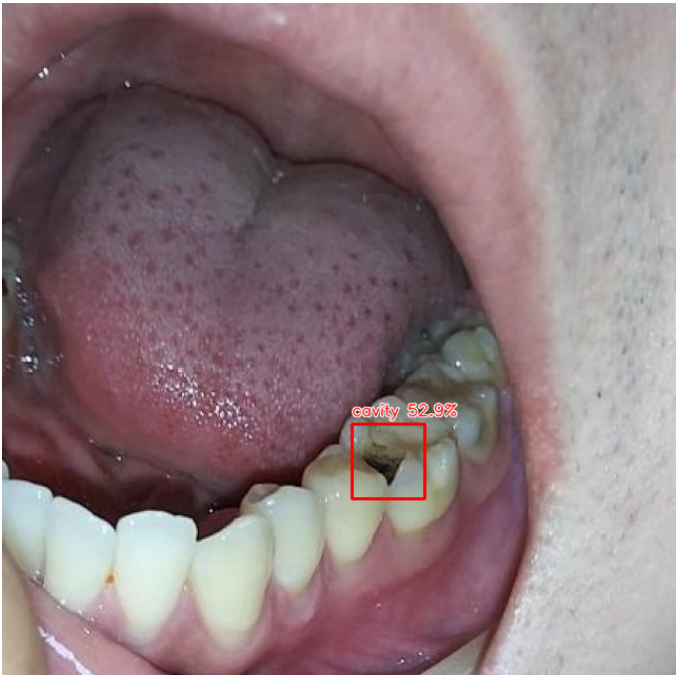

Figure 1: AI-detected regions of interest are highlighted. When no cavity is detected, the original image is shown without bounding boxes.

Class	Region Coordinates	Confidence Score	Severity Level
cavity	(332, 400) - (401, 471)	52.9%	Moderate Concern

Image-Specific Findings

This scan contains 1 cavity detection(s). The findings below are generated from this specific image only and do not include non-cavity detections.

Region	Class	Bounding Box	Confidence	Image-Specific Note
Region 1	cavity	(332, 400) - (401, 471)	52.9%	Cavity-only detection used for report generation.

Clinical interpretation is limited to what the model highlighted in this specific image. Non-cavity predictions are excluded from the report to keep the output image-specific and clinically clearer.

Final Verdict

Verdict Level: Mild

Early or mild signs of dental caries may be present in 1 region(s). Professional evaluation is advised to confirm findings and discuss preventive care.

General Dental Health Recommendations

- Brush twice daily with fluoride toothpaste.
- Floss daily to remove interproximal plaque.
- Limit sugary and acidic food and drink intake.
- Schedule professional cleanings every 6 months.
- Drink fluoridated water where available.
- Do not ignore tooth sensitivity - seek early evaluation.