

DentalAI

Dental Caries Detection Report

Patient Name	Kashif Bhutto	Patient ID	PT-2026-4MZU0
Report ID	RPT-KVLA0SNW	Date of Analysis	May 05, 2026
Time of Analysis	12:06 PM	Analyzed File	download6.jpg
Generated By	DentalAI AI-Assisted Dental Analysis System	Cavity Confidence	N/A (No cavity detected)

This report is AI-generated and is intended for informational purposes only. It does not constitute a medical diagnosis. Please consult a licensed dental professional for clinical evaluation.

Radiographic Analysis - Annotated Image



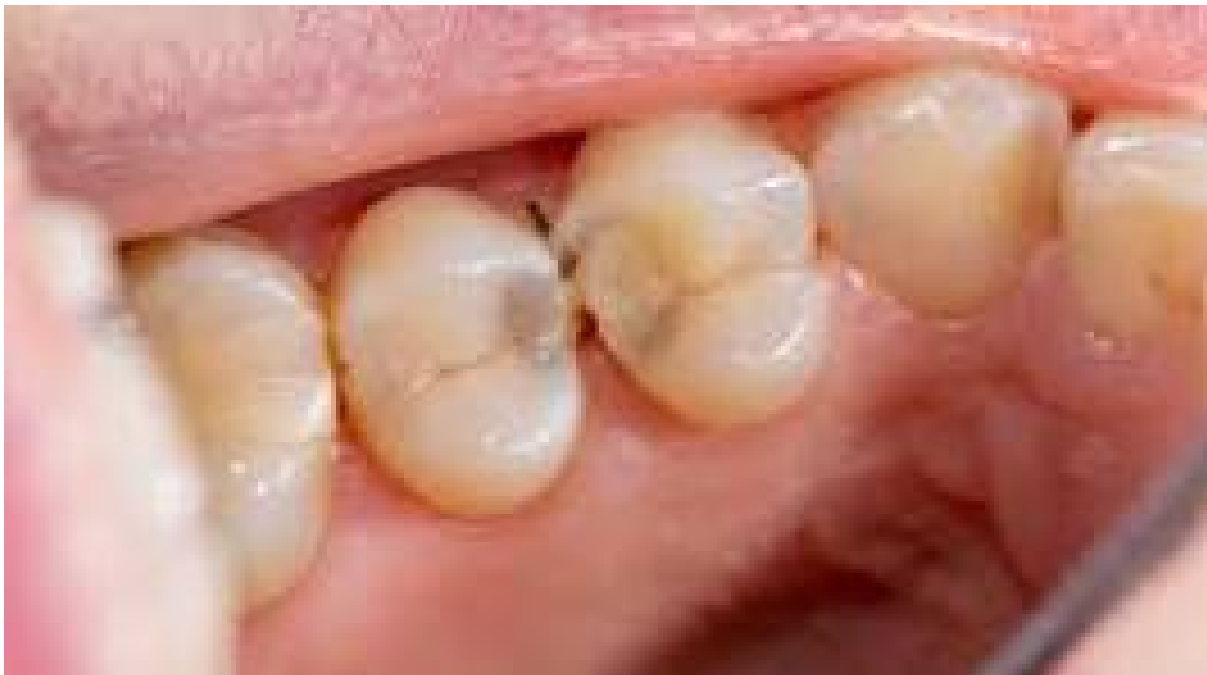

Figure 1: AI-detected regions of interest are highlighted. When no cavity is detected, the original image is shown without bounding boxes.

No cavity detections were found in this scan, so no bounding boxes, detection count, or confidence score are shown here.

Image-Specific Findings

This scan does not contain any cavity detections. No bounding boxes, detection counts, or confidence values are shown because the image was classified as not cavity.

Clinical interpretation is limited to what the model highlighted in this specific image. Non-cavity predictions are excluded from the report to keep the output image-specific and clinically clearer.

Final Verdict

Verdict Level: None

No significant carious regions detected. Routine dental check-ups are recommended every 6 months.

General Dental Health Recommendations

- Brush twice daily with fluoride toothpaste.
- Floss daily to remove interproximal plaque.
- Limit sugary and acidic food and drink intake.
- Schedule professional cleanings every 6 months.
- Drink fluoridated water where available.
- Do not ignore tooth sensitivity - seek early evaluation.