A 19-year-old man was admitted to the pediatric ICU because of shock, multiple organ failure, and rash. Twenty hours before admission, abdominal pain and nausea developed after he ate leftovers from a restaurant meal. Five hours before admission, purplish discoloration of the skin developed. Management decisions were made.

…

Bendapudi et al.
N Engl J Med 2021;384:953-963

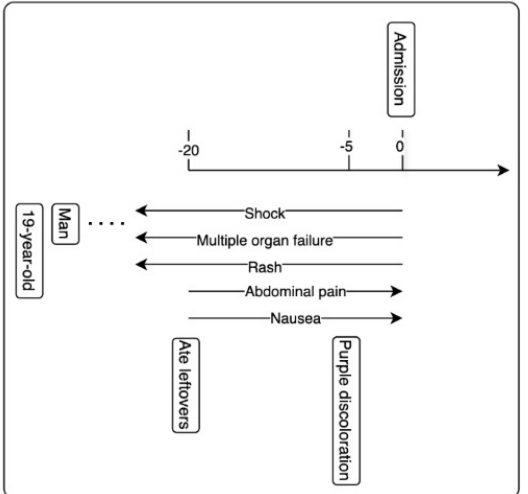

Event	Time (h)
19 year-old	0
Man	0
Admitted to pediatric ICU	0
Shock	0
Multiple organ failure	0
Rash	0
Abdominal pain developed	-20
Nausea developed	-20
Ate leftovers from a restaurant meal	-20
Purplish discoloration of the skin developed	-5
Management decisions	0