



PulmoAI Visual X-Rays to Clinical Insights

X-Ray Medical Diagnosis Reports

Date: Mar-28-2024

Nagur Shareef Shaik & Teja Cherukuri

Patient Details

Name	Nagur Shareef Shaik
Gender	Male
Age	24
Mobile	4042039276
Email	shaiknagurshareef6@gmail.com
Address	478 Lindbergh PL NE, Apt #222
Medical History	None
Diagnostic Attributes	Pulmonary Atelectasis, Aorta, Thoracic, Calcified Granuloma
Scan Type	Lateral X-Ray

Chest X-Ray



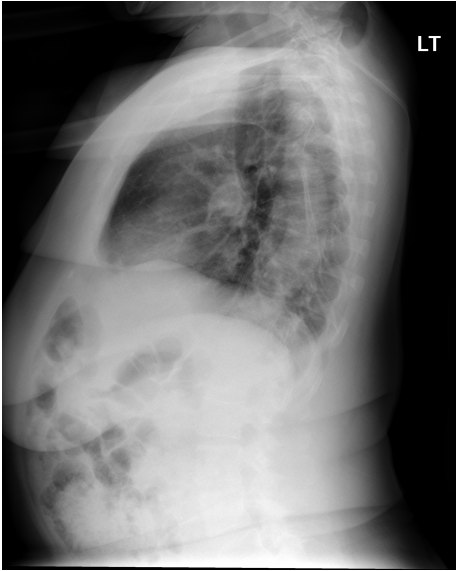

Clinical Findings:

there are scattered calcified granulomas the lungs are clear bilaterally stable right bony structures of lower lobe no pneumothorax or pleural effusion no acute abnormalities

Note: Correlate the information provided clinically, Write to 'rhd.reports@gmail.com' for any queries.