



# PulmoAI Visual X-Rays to Clinical Insights

## X-Ray Medical Diagnosis Reports

Date: Mar-28-2024

Nagur Shareef Shaik & Teja Cherukuri

### Patient Details

Name	Teja Krishna Cherukuri
Gender	Male
Age	26
Mobile	4042039276
Email	tejakrishnacherukuri@gmail.com
Address	478 Lindbergh PL NE, Apt #222
Medical History	No previous medical records; Good Vitals
Diagnostic Attributes	Pulmonary Atelectasis, Aorta, Thoracic, Calcified Granuloma
Scan Type	Lateral X-Ray

### Chest X-Ray



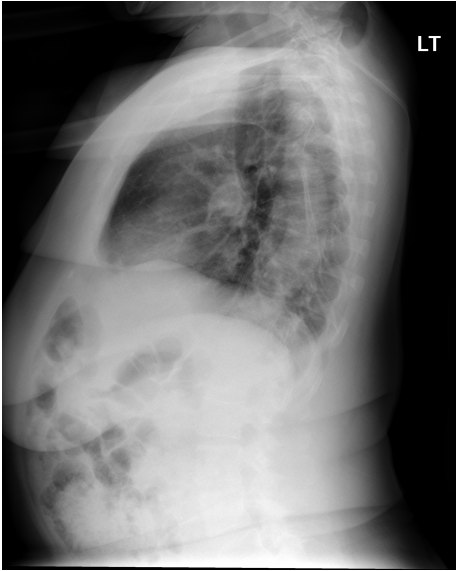

### Clinical Findings:

there are scattered calcified granulomas the lungs are clear bilaterally stable right bony structures of lower lobe no pneumothorax or pleural effusion no acute abnormalities

Note: Correlate the information provided clinically, Write to 'rhd.reports@gmail.com' for any queries.