7/28/24, 2:58 PM Print Images

## Texas Institute of Orthopedic Surgery and Sports Med

Patient Sex:M

Patient DOB:07/29/1971



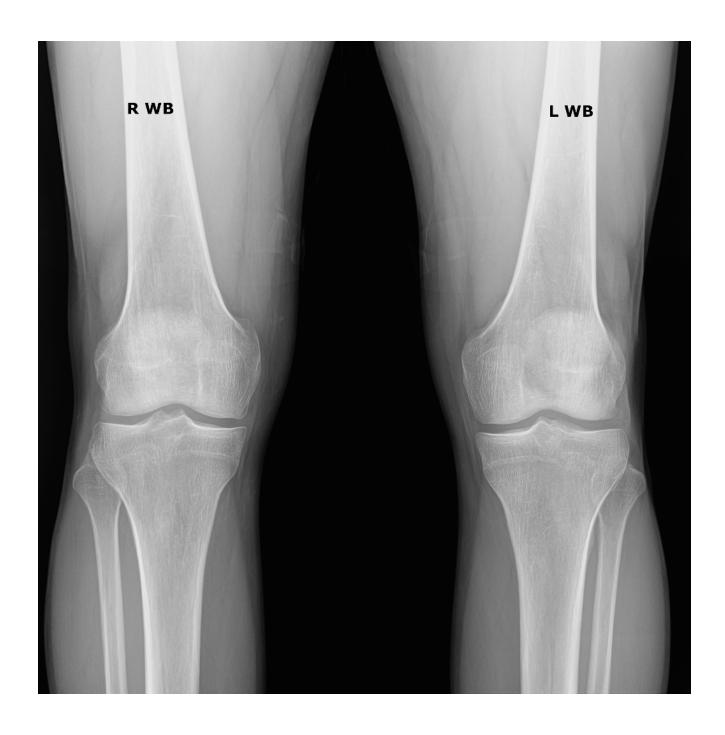

about:blank 1/1