

Texas Institute of Orthopedic Surgery and Sports Med

Patient Sex:M

Patient DOB:09/02/1966



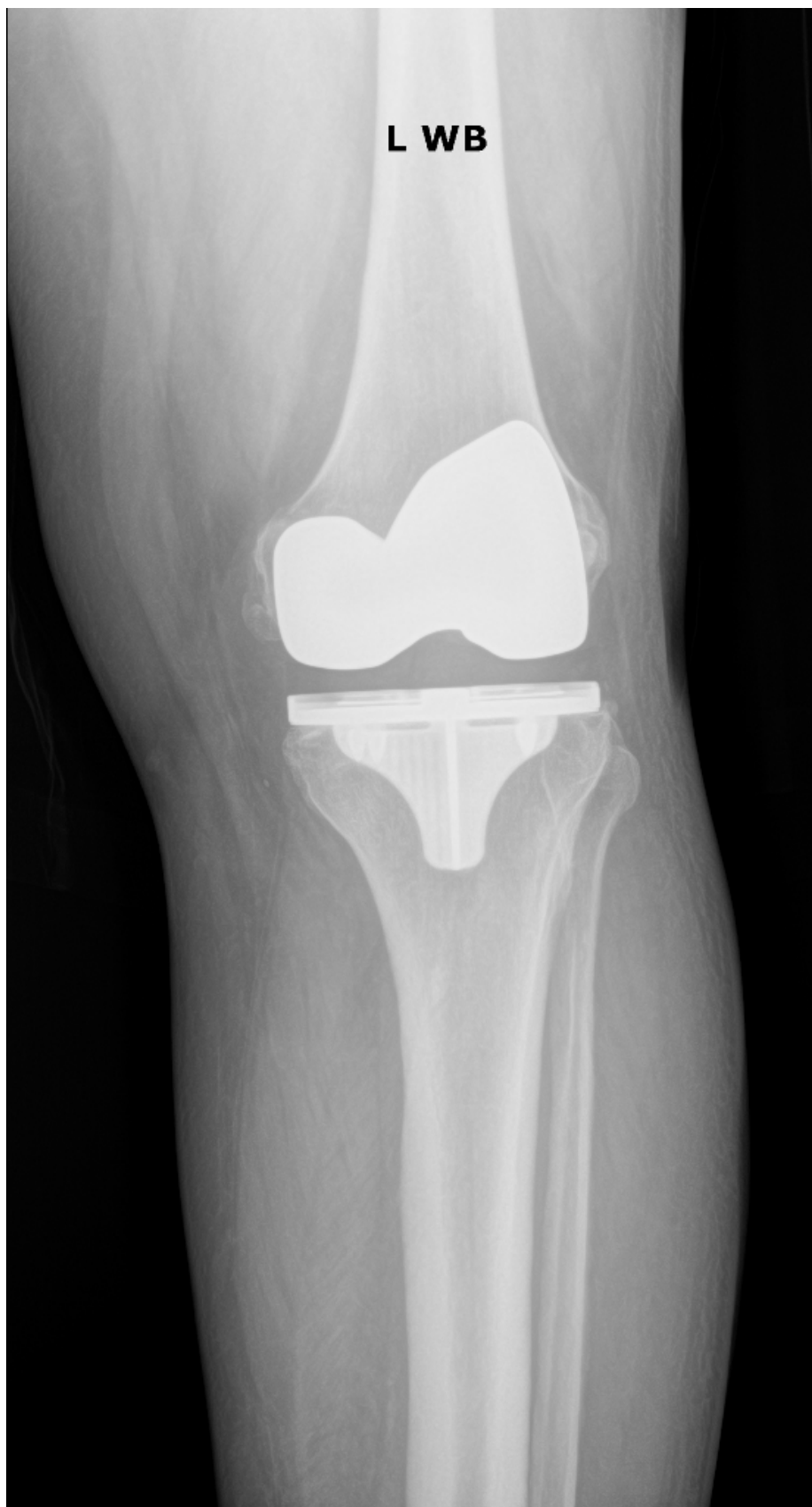

Texas Institute of Orthopedic Surgery and Sports Med

Patient Name:HOBGOOD^DIRK^^
Study Date:07/23/2024 9:08 AM
Study Description:Knee Bilat

Patient Sex:M

Patient DOB:09/02/1966

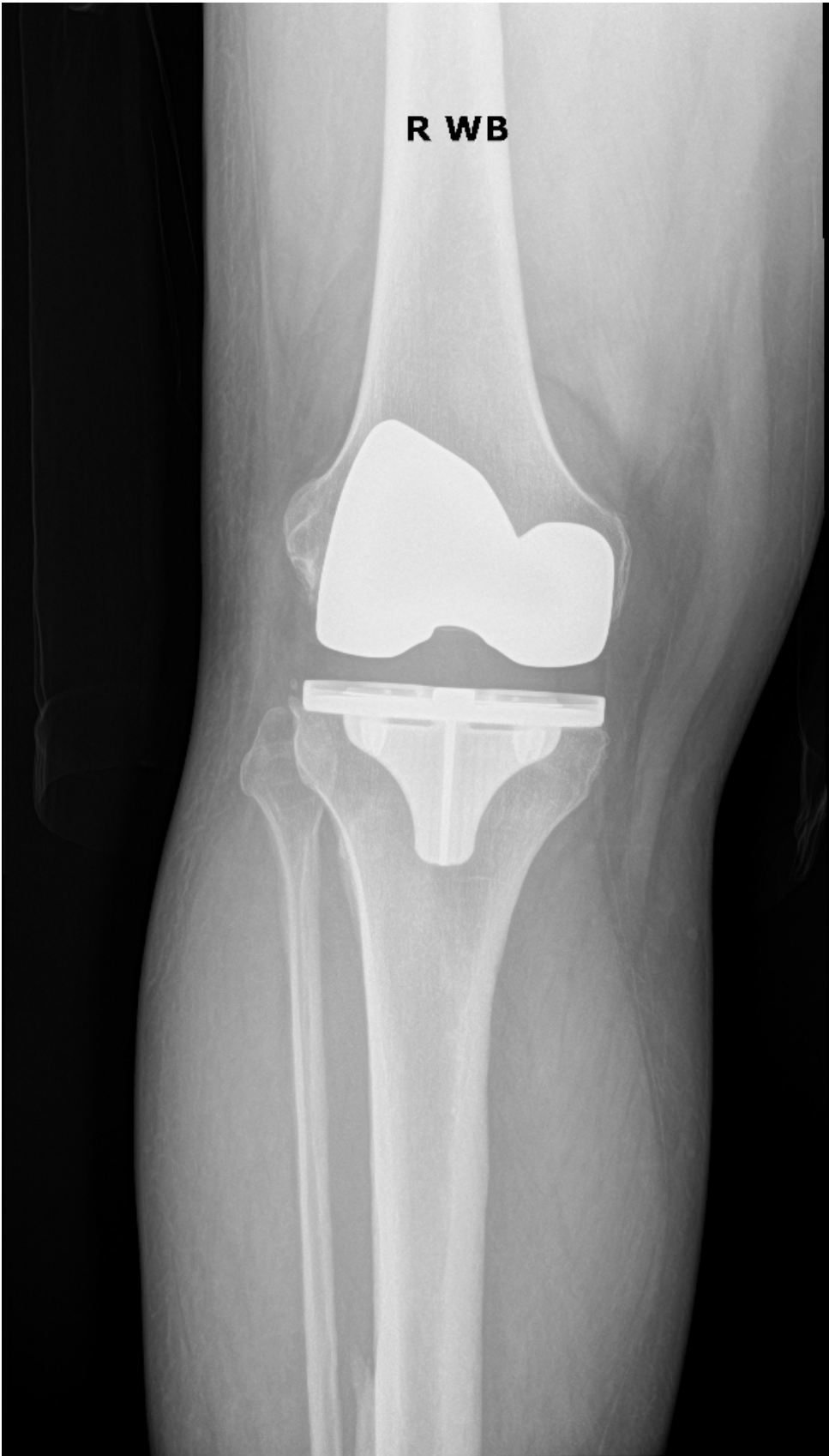

Texas Institute of Orthopedic Surgery and Sports Med

Patient Name:HOBGOOD^DIRK^^^
Study Date:07/23/2024 9:08 AM
Study Description:Knee Bilat

Patient Sex:M

Patient DOB:09/02/1966



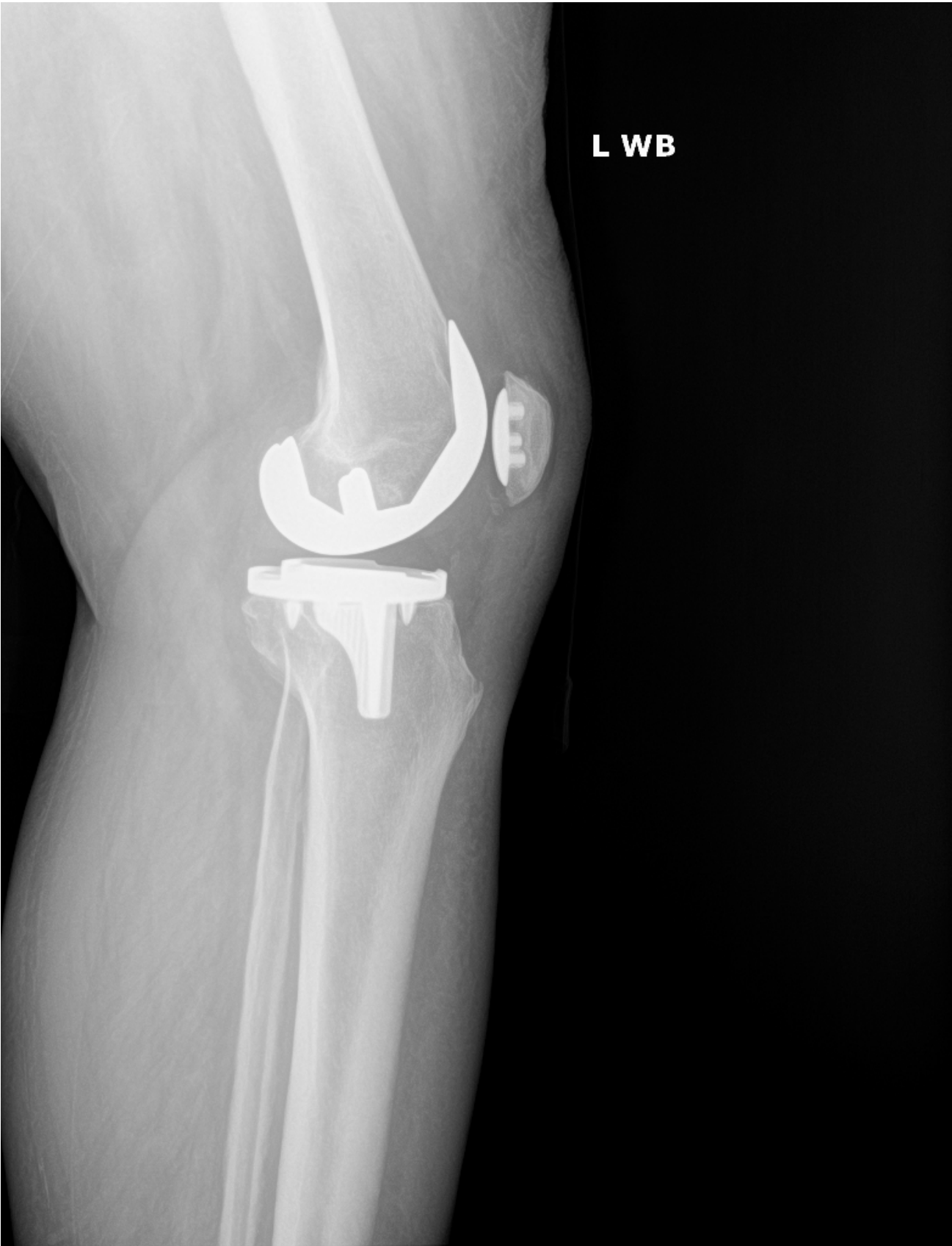

Texas Institute of Orthopedic Surgery and Sports Med

Patient Name:HOBGOOD^DIRK^^
Study Date:07/23/2024 9:08 AM
Study Description:Knee Bilat

Patient Sex:M

Patient DOB:09/02/1966



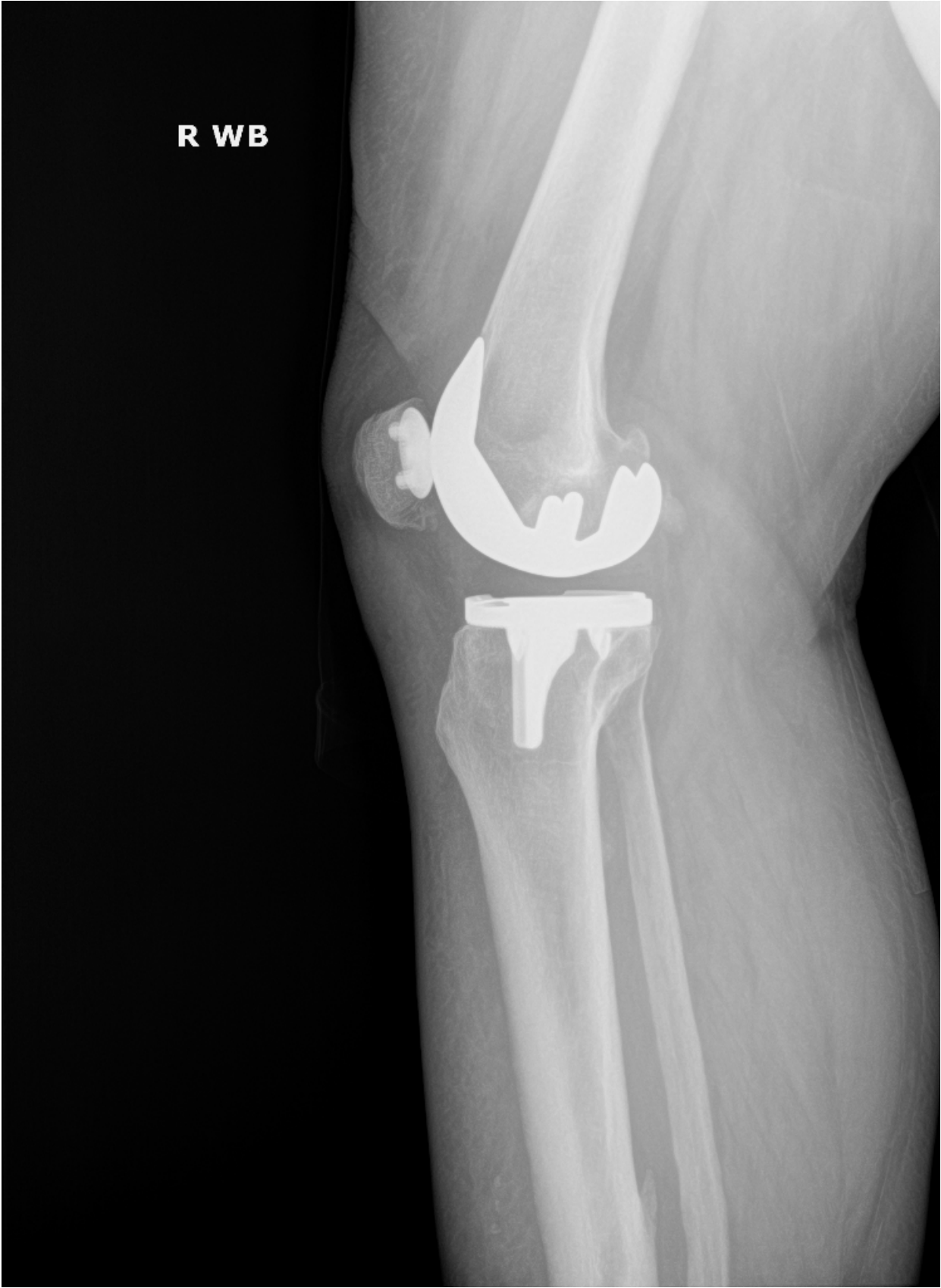

Texas Institute of Orthopedic Surgery and Sports Med

Patient Name:HOBGOOD^DIRK^^
Study Date:07/23/2024 9:08 AM
Study Description:Knee Bilat

Patient Sex:M

Patient DOB:09/02/1966

