Texas Institute of Orthopedic Surgery and Sports Med

Patient Sex:F

Patient DOB:07/11/1943



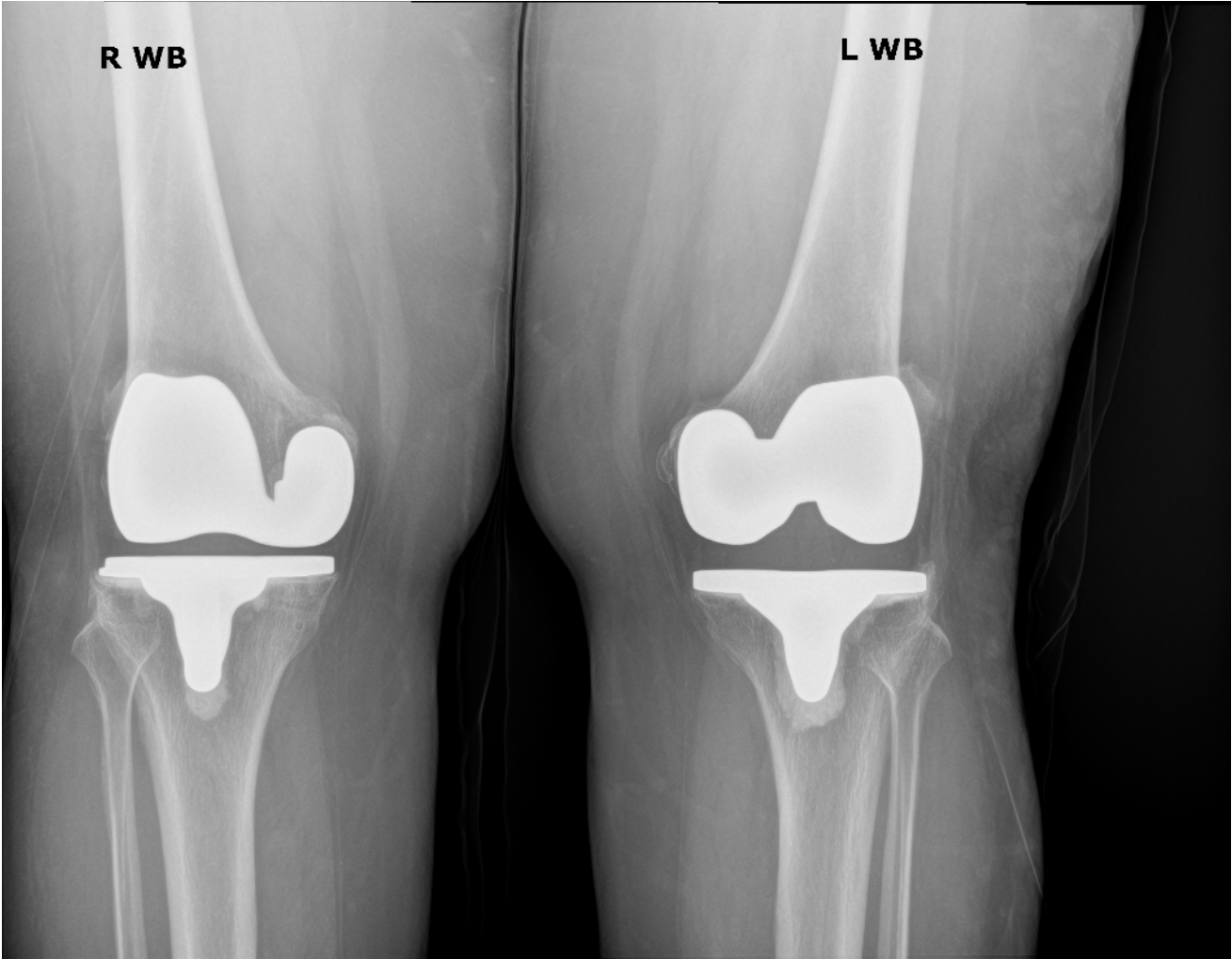

Texas Institute of Orthopedic Surgery and Sports Med

Patient Name:MAXWELL^LYNDA

Patient Sex:F

Patient DOB:07/11/1943

Study Date:07/22/2024 4:25 PM

Study Description:Knee RT



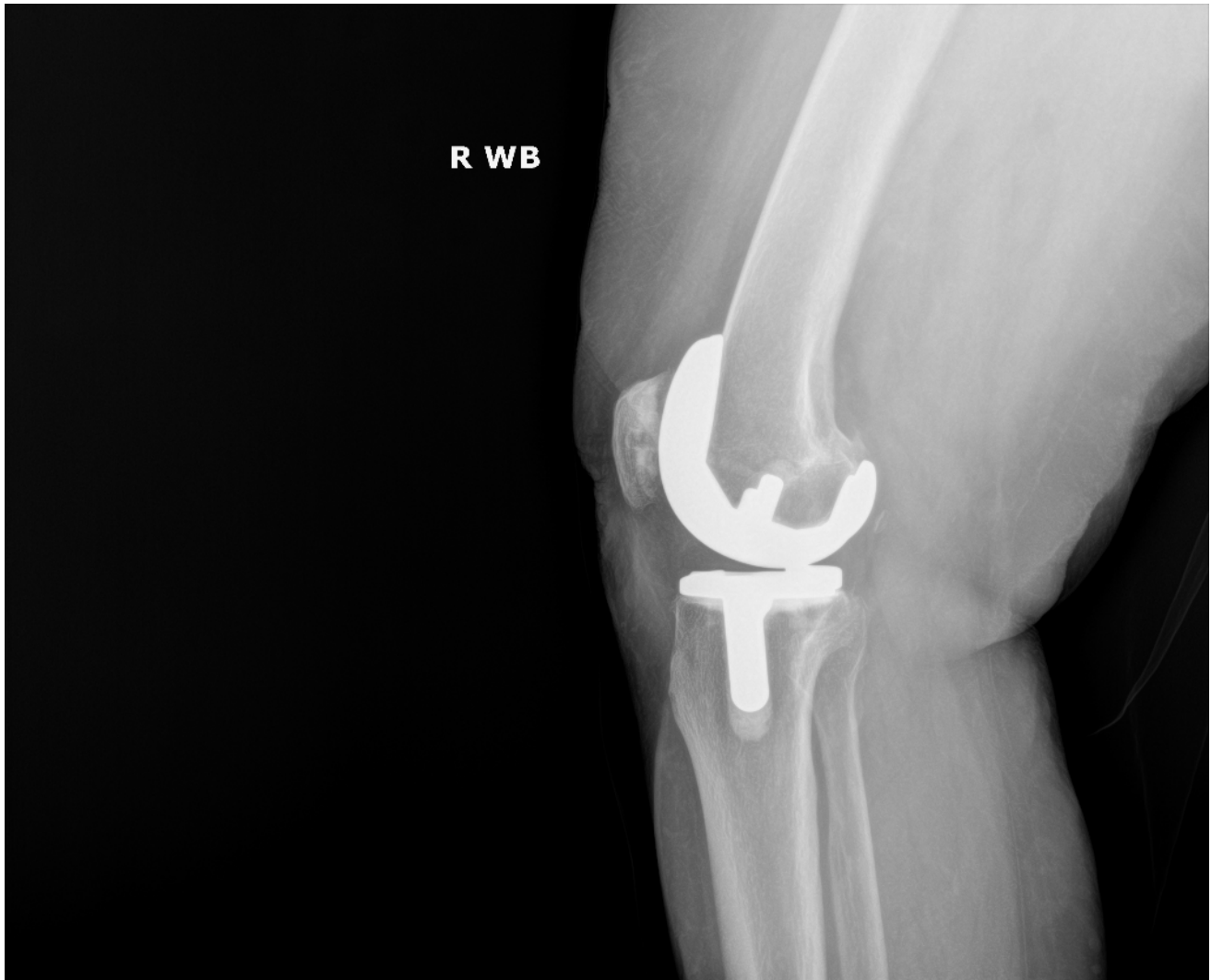

Texas Institute of Orthopedic Surgery and Sports Med

Patient Name:MAXWELL^LYNDA

Patient Sex:F

Patient DOB:07/11/1943

Study Date:07/22/2024 4:25 PM

Study Description:Knee RT

