7/28/24, 3:03 PM Print Images

Texas Institute of Orthopedic Surgery and Sports Med

Patient Sex:F

Patient DOB:04/19/1958



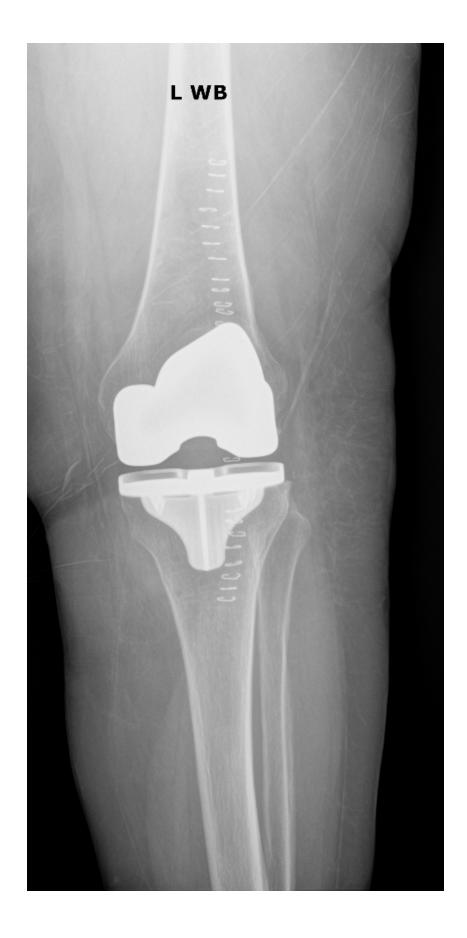

about:blank

7/28/24, 3:03 PM Print Images

Texas Institute of Orthopedic Surgery and Sports Med

Patient Name:BORDEN^TERRI Study Date:07/22/2024 1:20 PM Study Description:Knee LT

Patient Sex:F

Patient DOB:04/19/1958



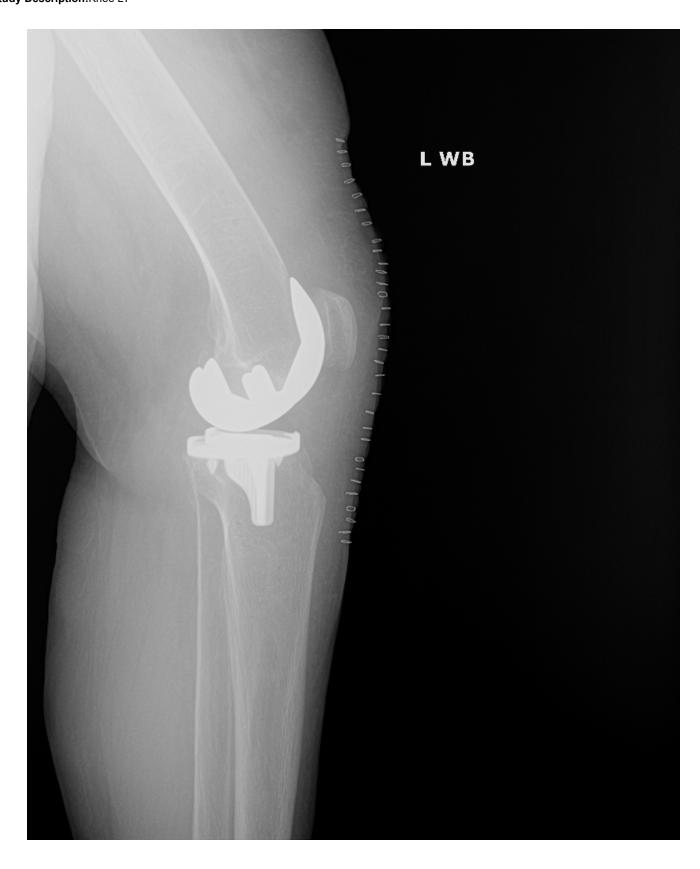

about:blank 2/3

7/28/24, 3:03 PM Print Images

Texas Institute of Orthopedic Surgery and Sports Med

Patient Name:BORDEN^TERRI Study Date:07/22/2024 1:20 PM Study Description:Knee LT

Patient Sex:F

Patient DOB:04/19/1958



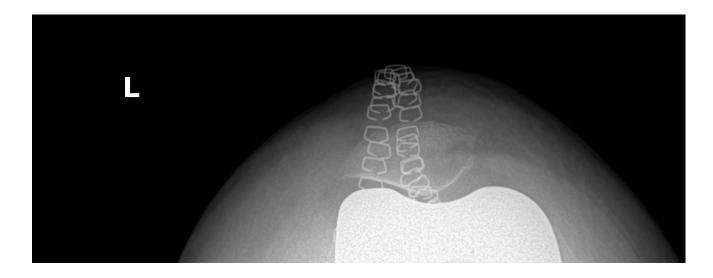

about:blank 3/3