7/28/24, 2:51 PM Print Images

Texas Institute of Orthopedic Surgery and Sports Med

Patient Sex:F

Patient DOB:08/29/1966









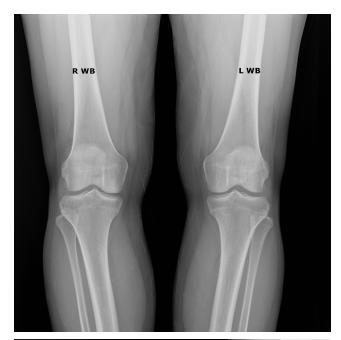

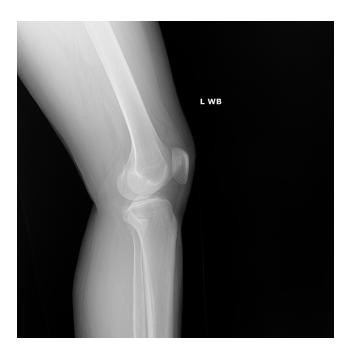

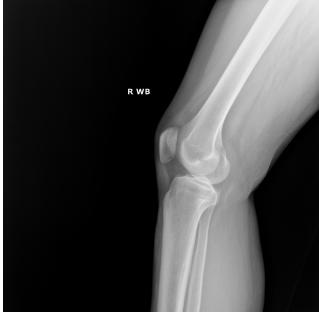

about:blank 1/1