7/28/24, 3:03 PM Print Images

Texas Institute of Orthopedic Surgery and Sports Med

Patient Sex:F

Patient DOB:10/14/1952



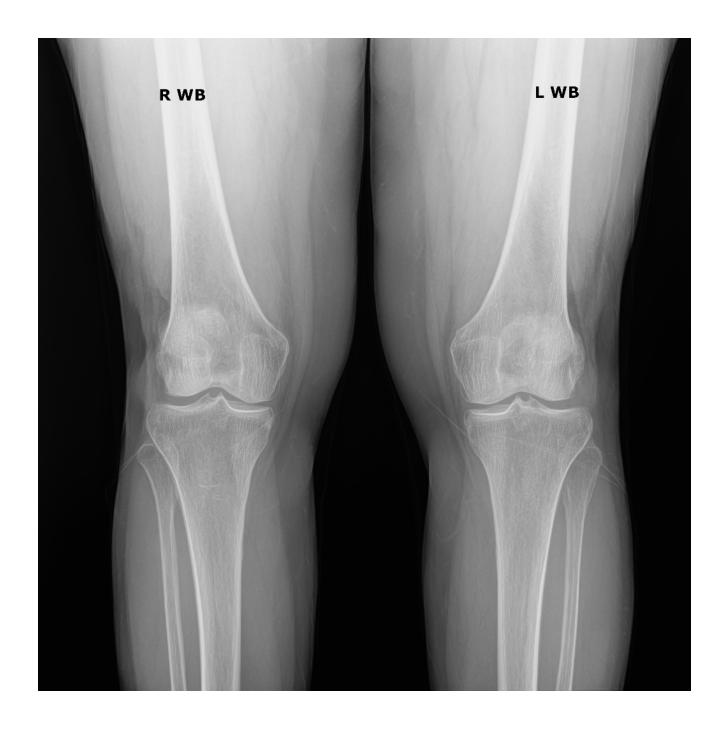

about:blank 1/1