7/28/24, 2:52 PM Print Images

## Texas Institute of Orthopedic Surgery and Sports Med

Patient Sex:F

Patient DOB:08/19/1963









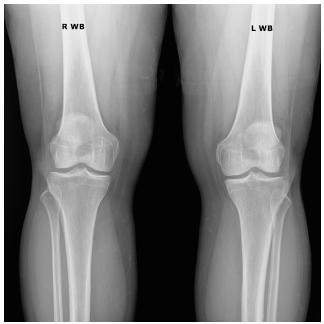

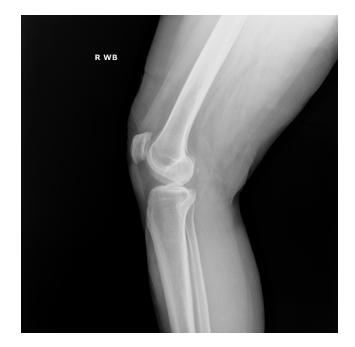

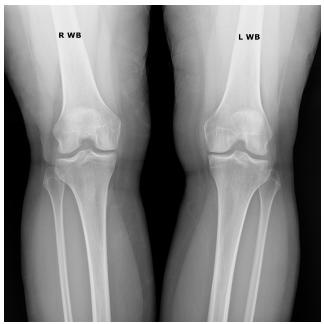

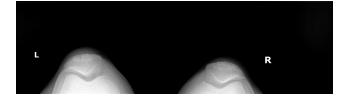

about:blank 1/1