7/28/24, 2:53 PM Print Images

Texas Institute of Orthopedic Surgery and Sports Med

Patient Sex:M

Patient DOB:05/14/2006









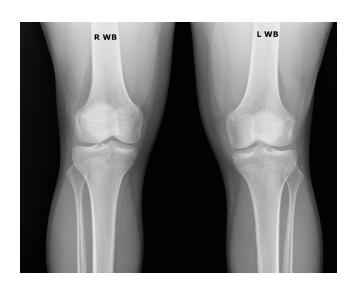

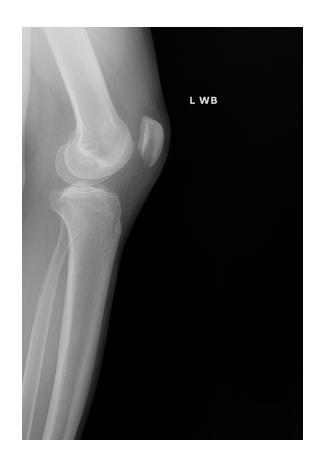

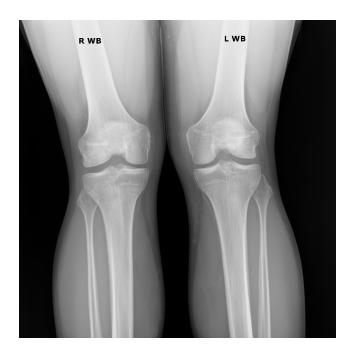

about:blank 1/1