7/28/24, 2:54 PM Print Images

Texas Institute of Orthopedic Surgery and Sports Med

Patient Sex:F

Patient DOB:03/23/1955





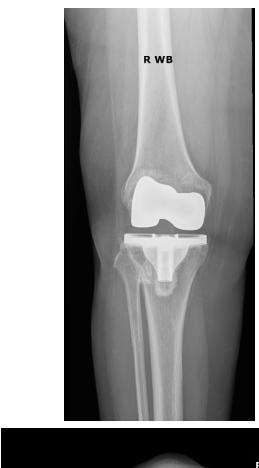

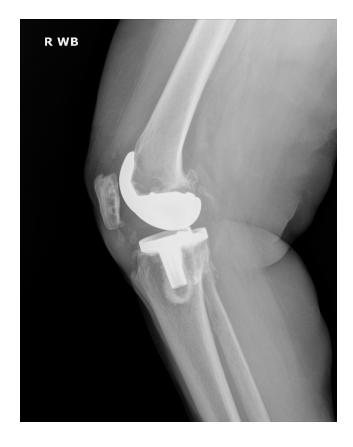

R

about:blank 1/1