7/28/24, 2:55 PM Print Images

Texas Institute of Orthopedic Surgery and Sports Med

Patie Patient Sex:M Patient DOB:04/09/1973









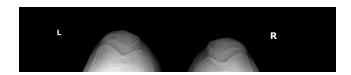

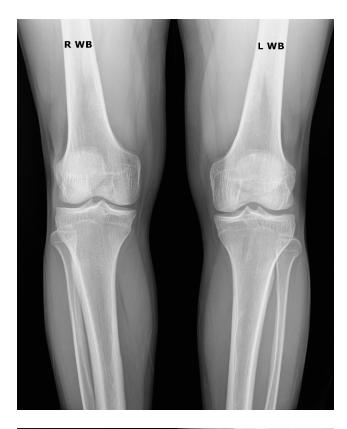

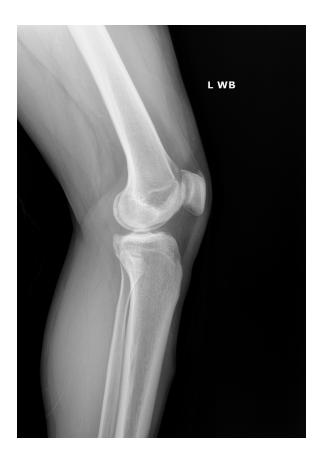

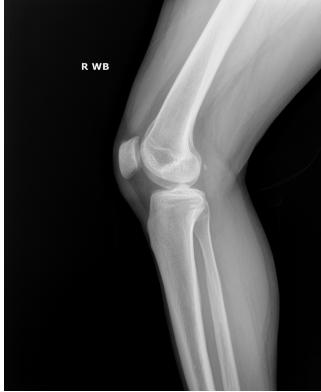

about:blank 1/1