7/28/24, 2:57 PM Print Images

Texas Institute of Orthopedic Surgery and Sports Med

Patient Sex:F

Patient DOB:12/11/1963



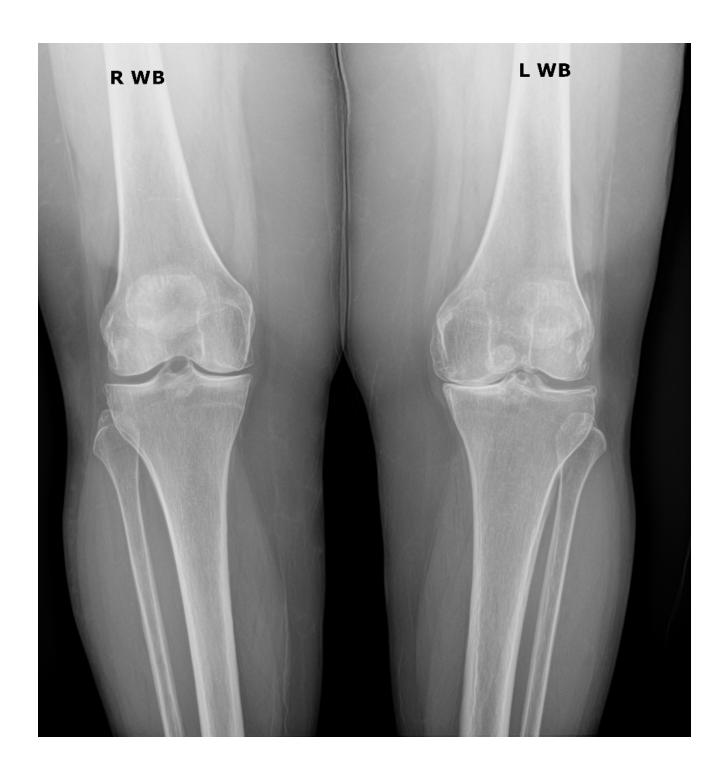

about:blank 1/1