7/28/24, 2:57 PM Print Images

Texas Institute of Orthopedic Surgery and Sports Med

Patient Sex:F Patient DOB:12/14/1949



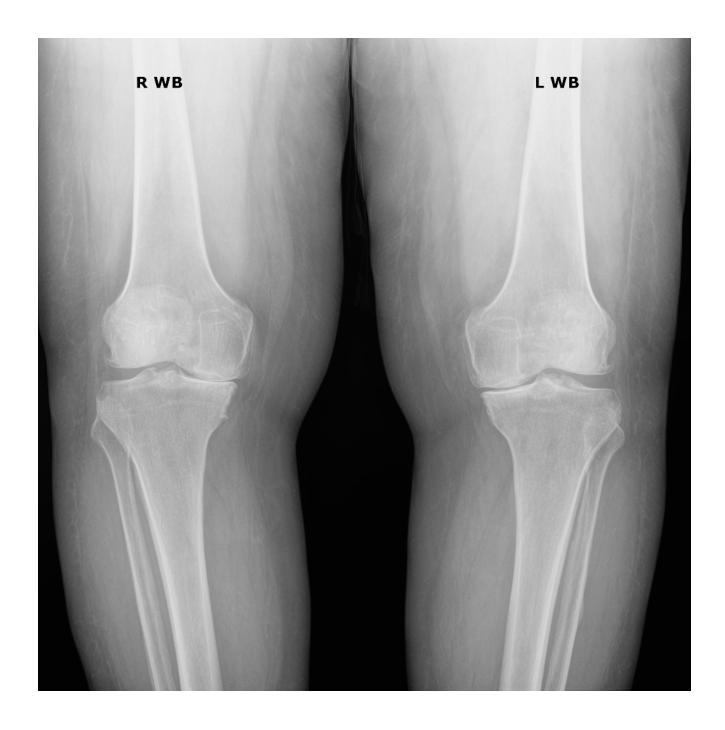

about:blank 1/1